

Haematopathology

Dr Hesham ElDaly

PhD, FRCPath

Consultant Haematopathologist

Haematology Oncology Diagnostic Service (HODS),

Addenbrookes Hospital, Cambridge

Case 7





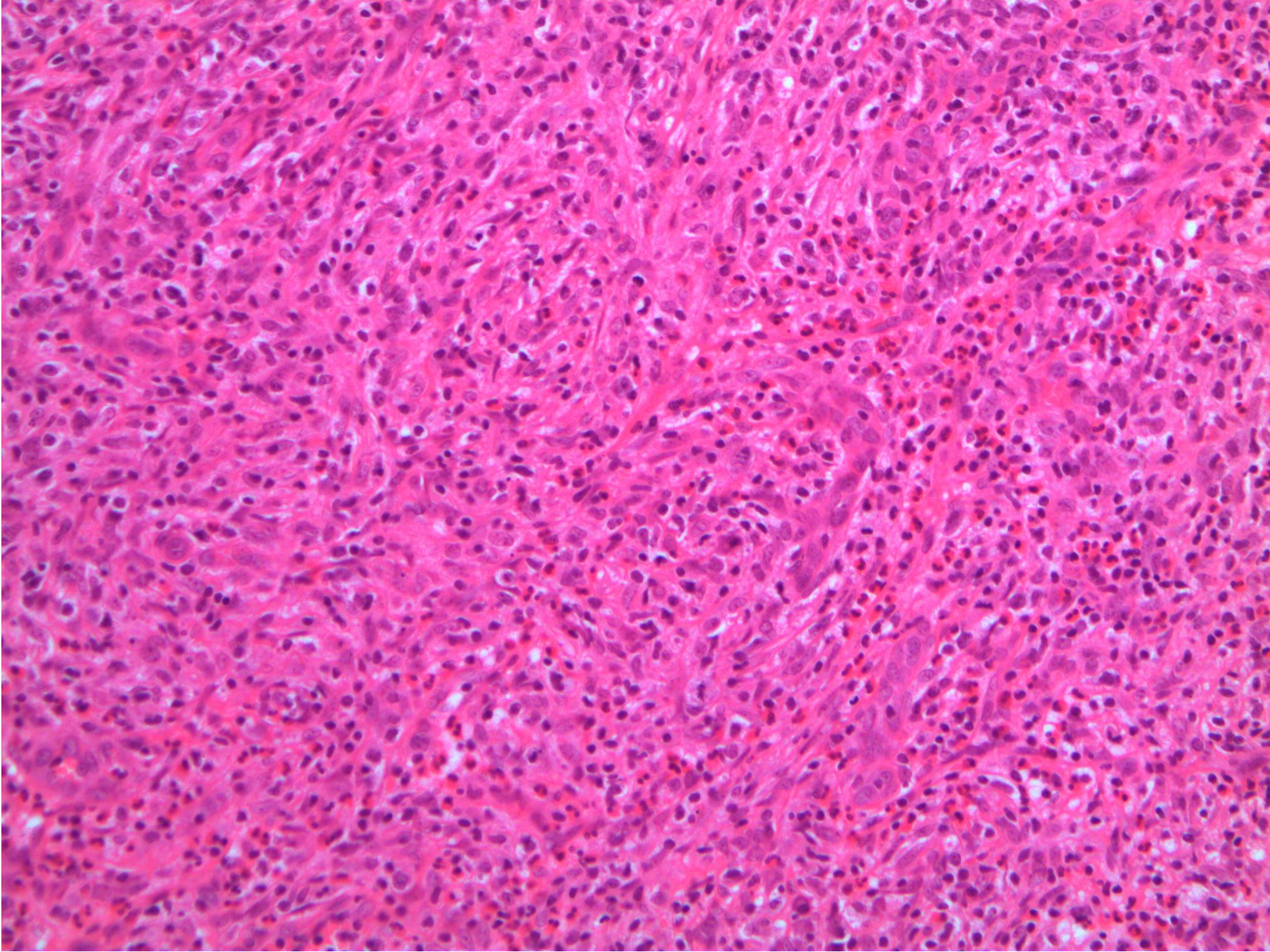

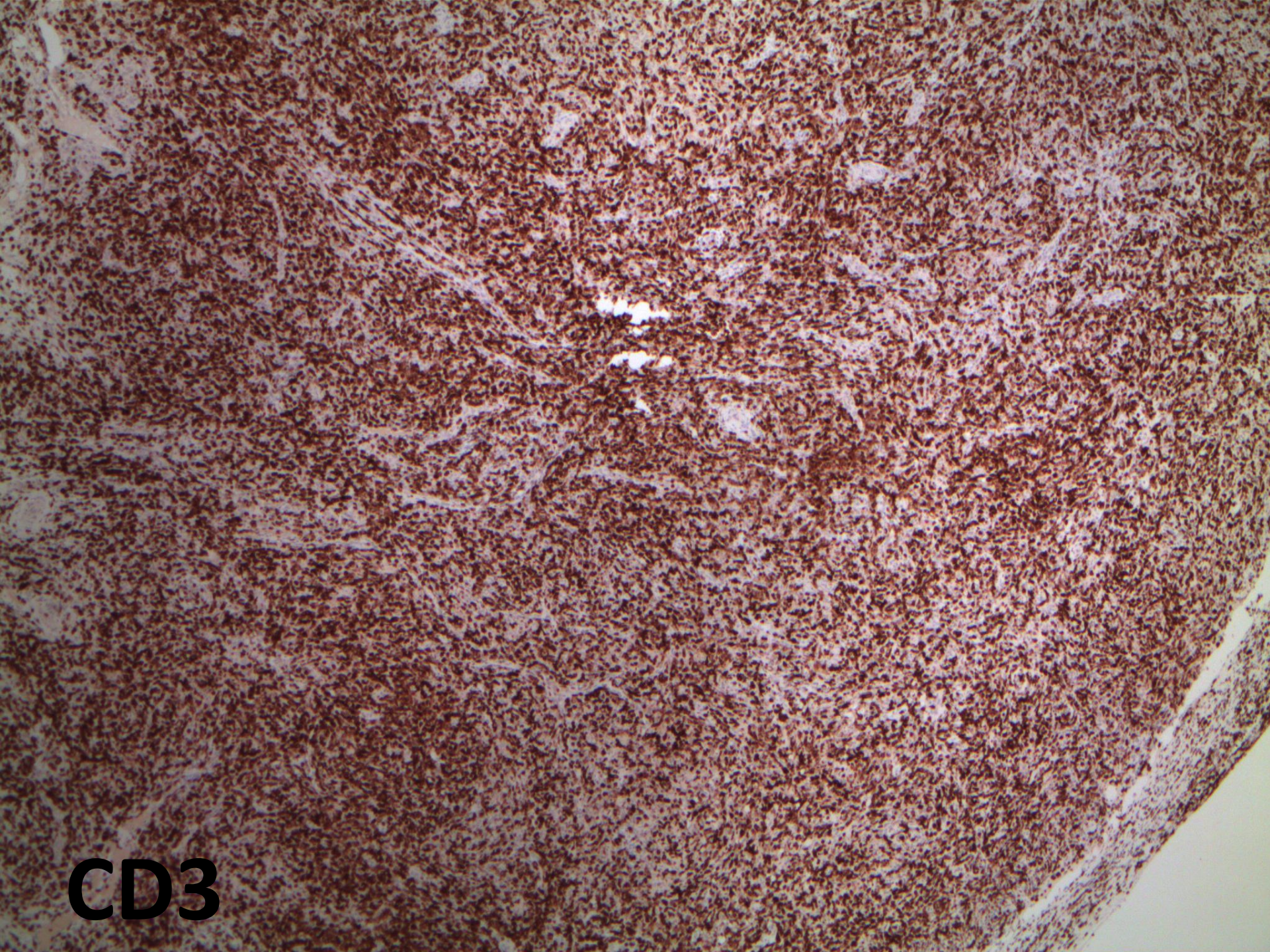

CD3

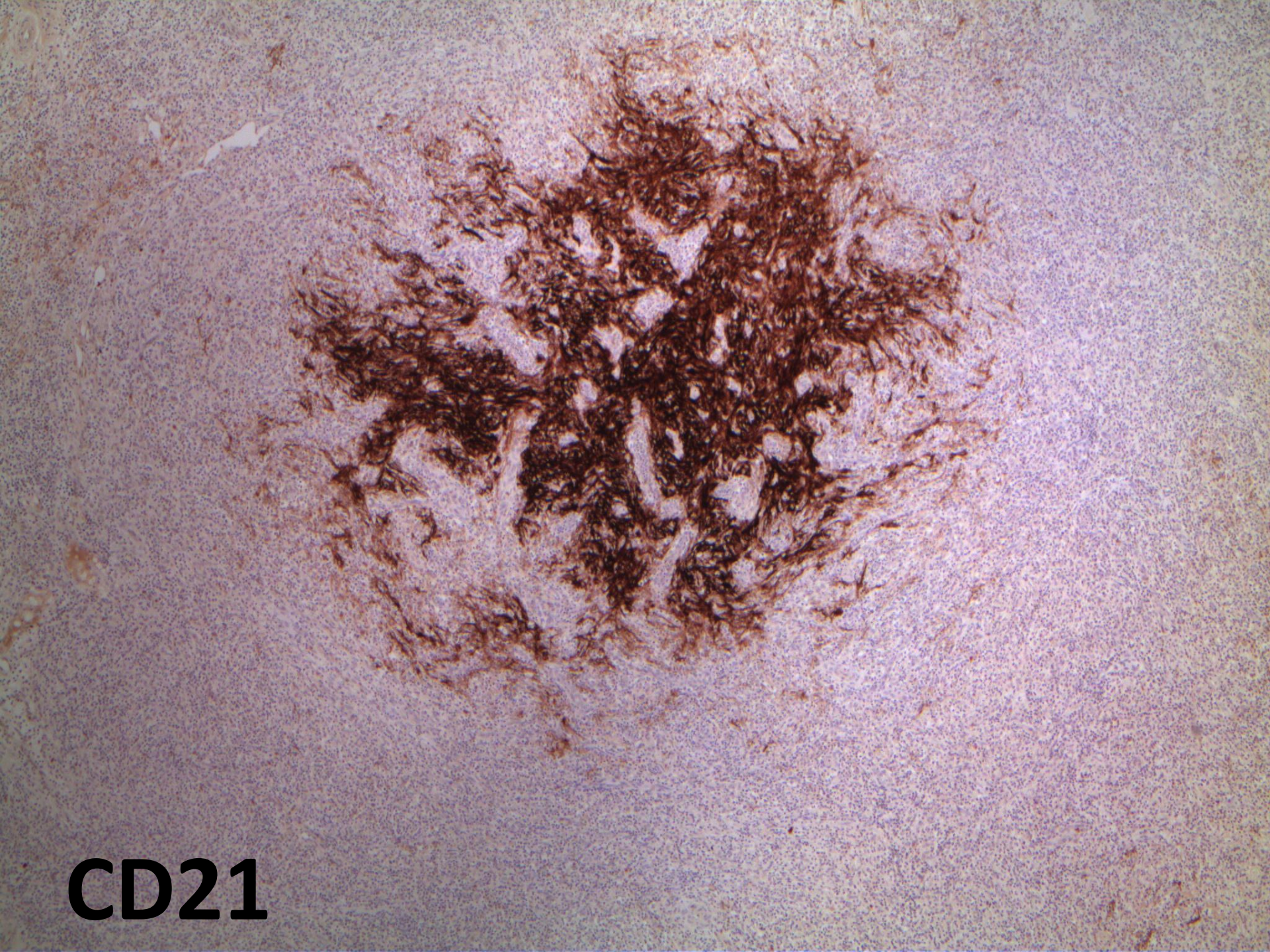

CD21

Case 20





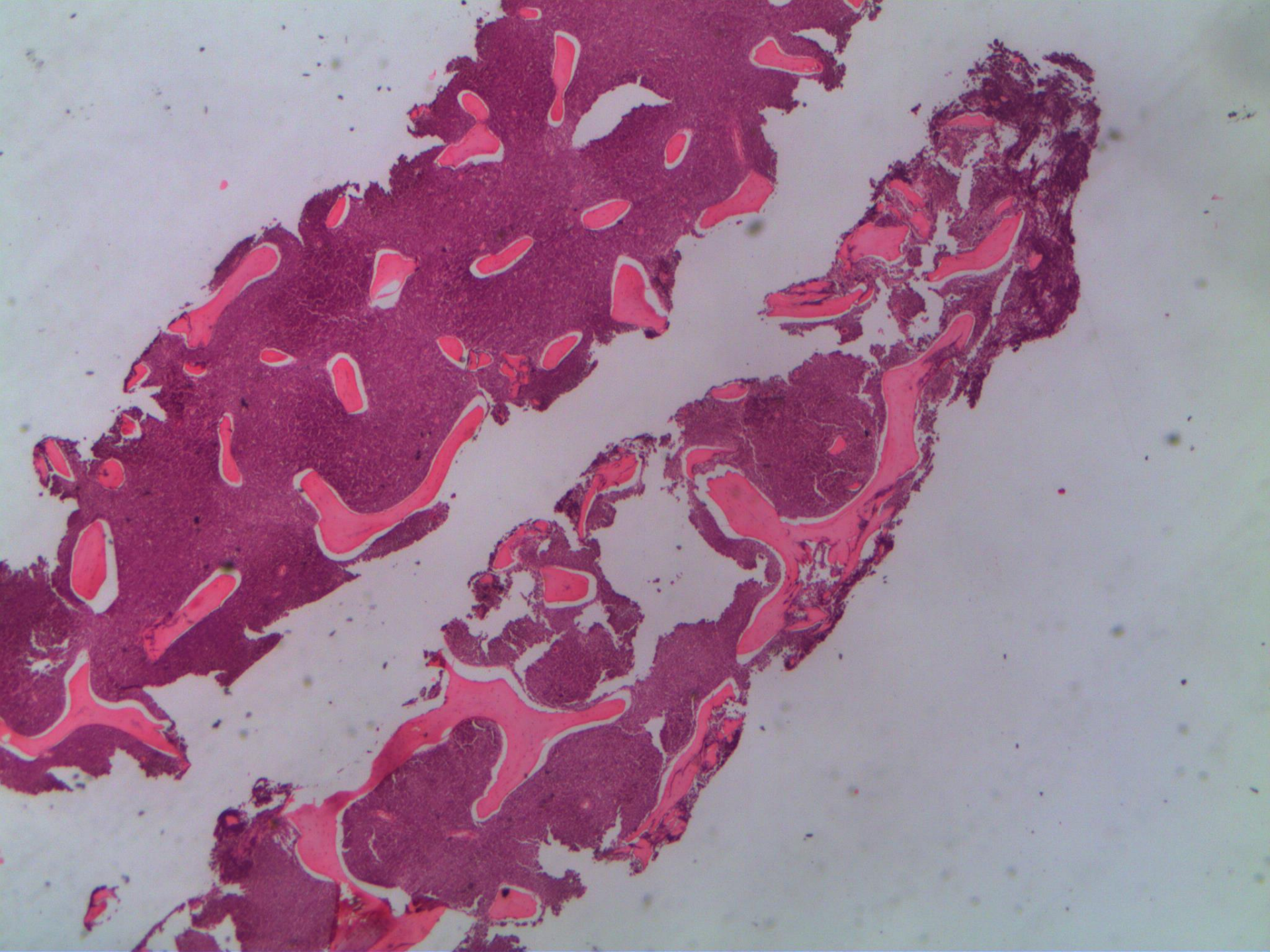

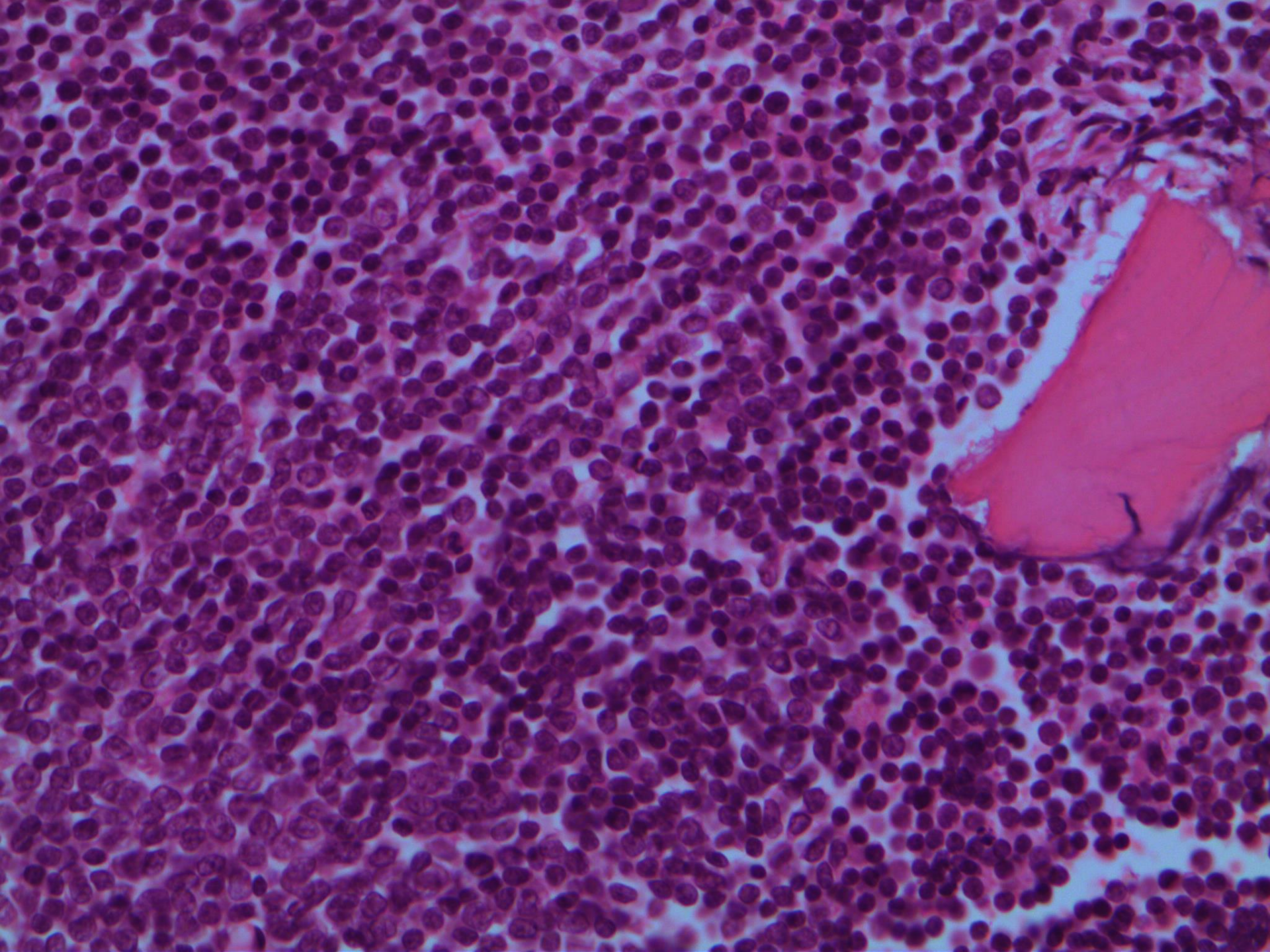

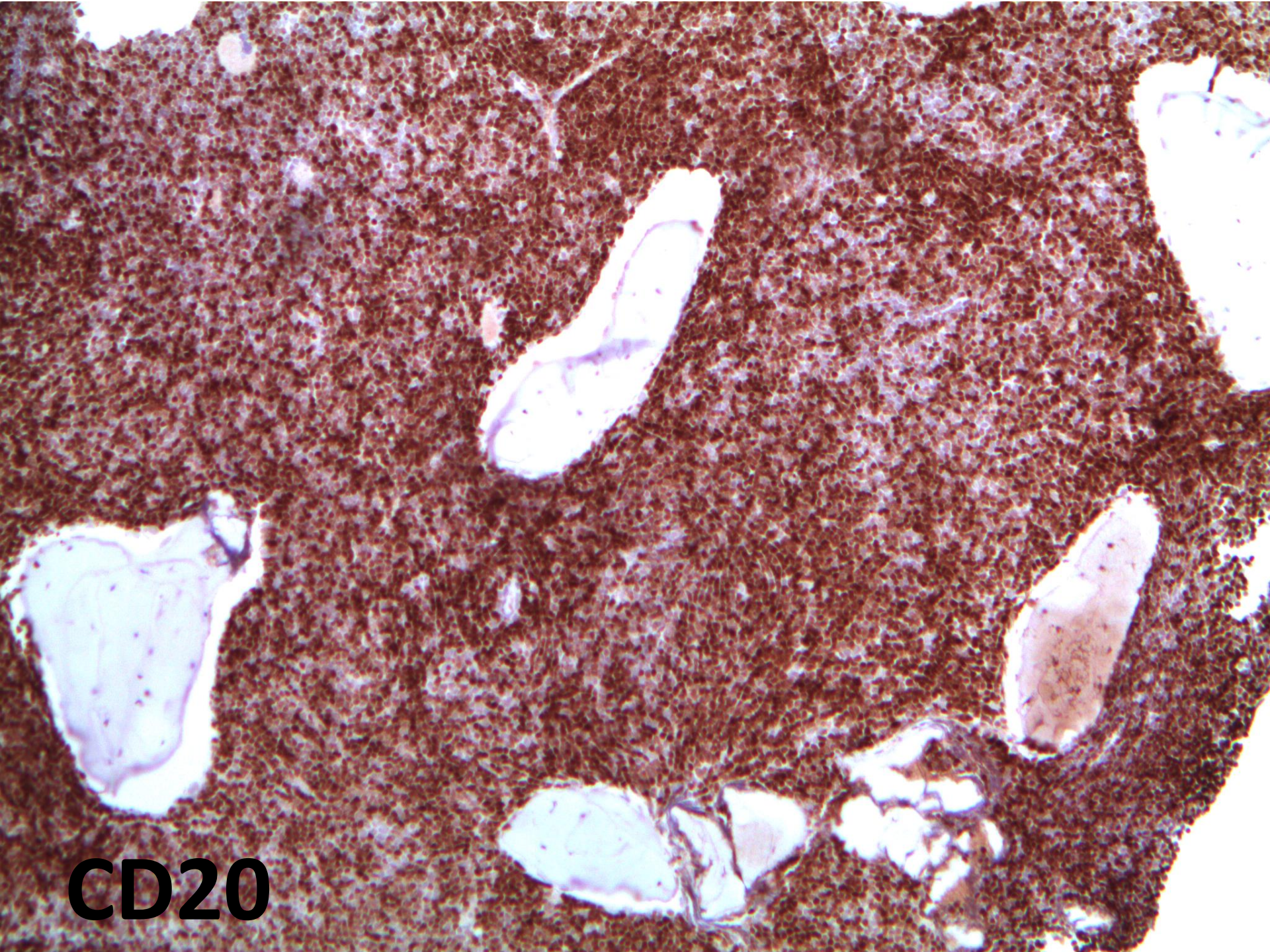

CD20

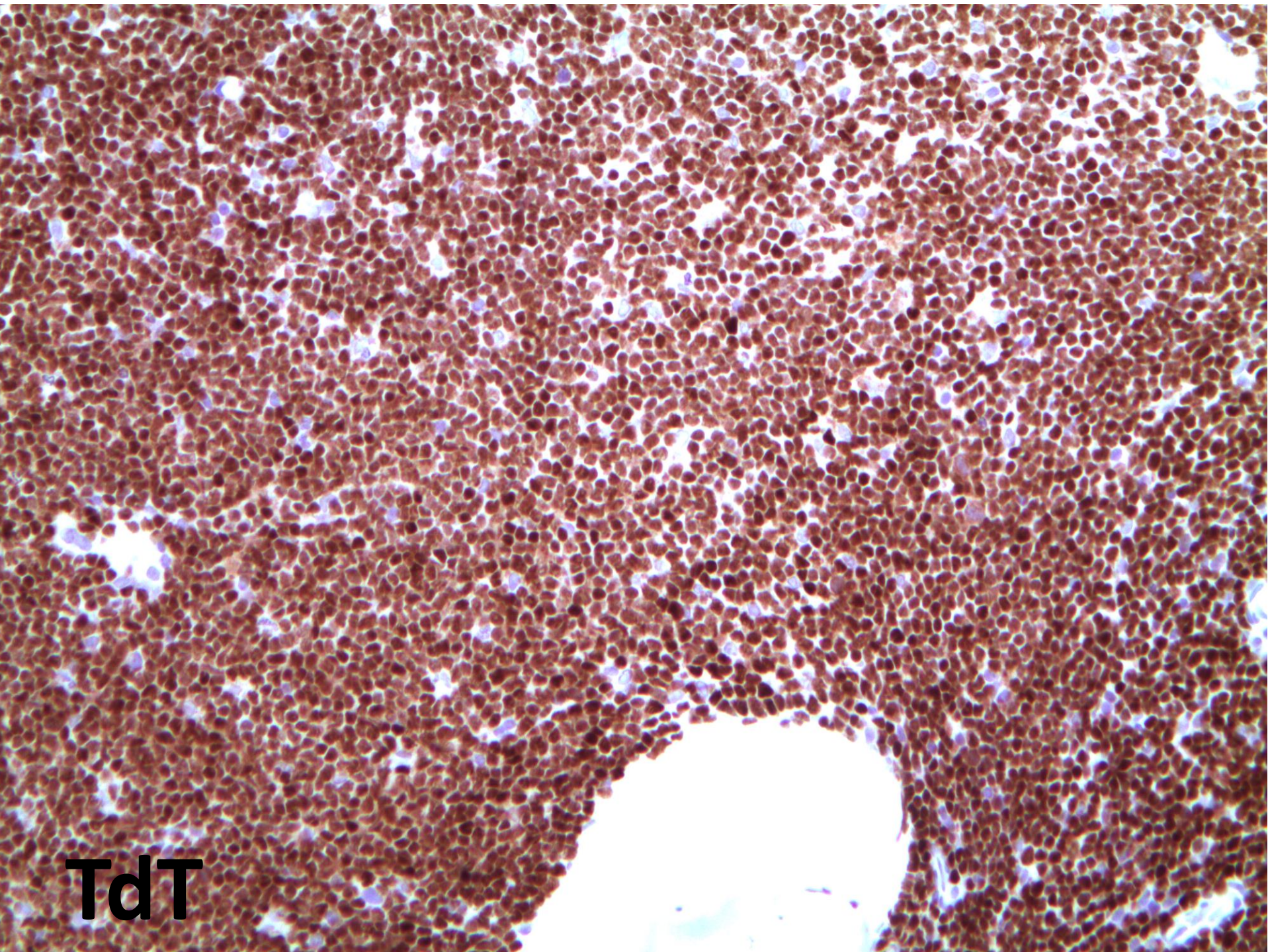

TdT

Case 35



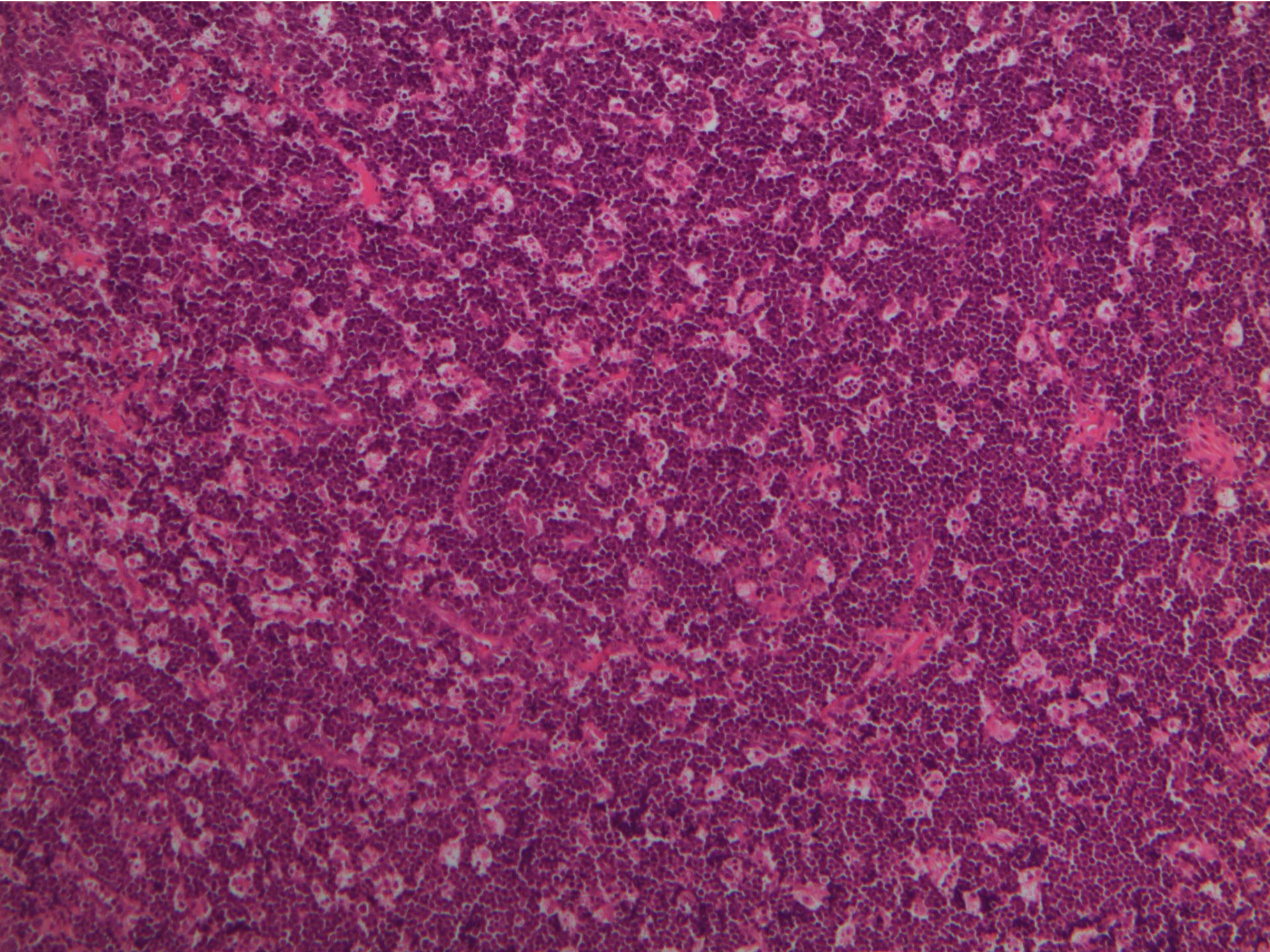

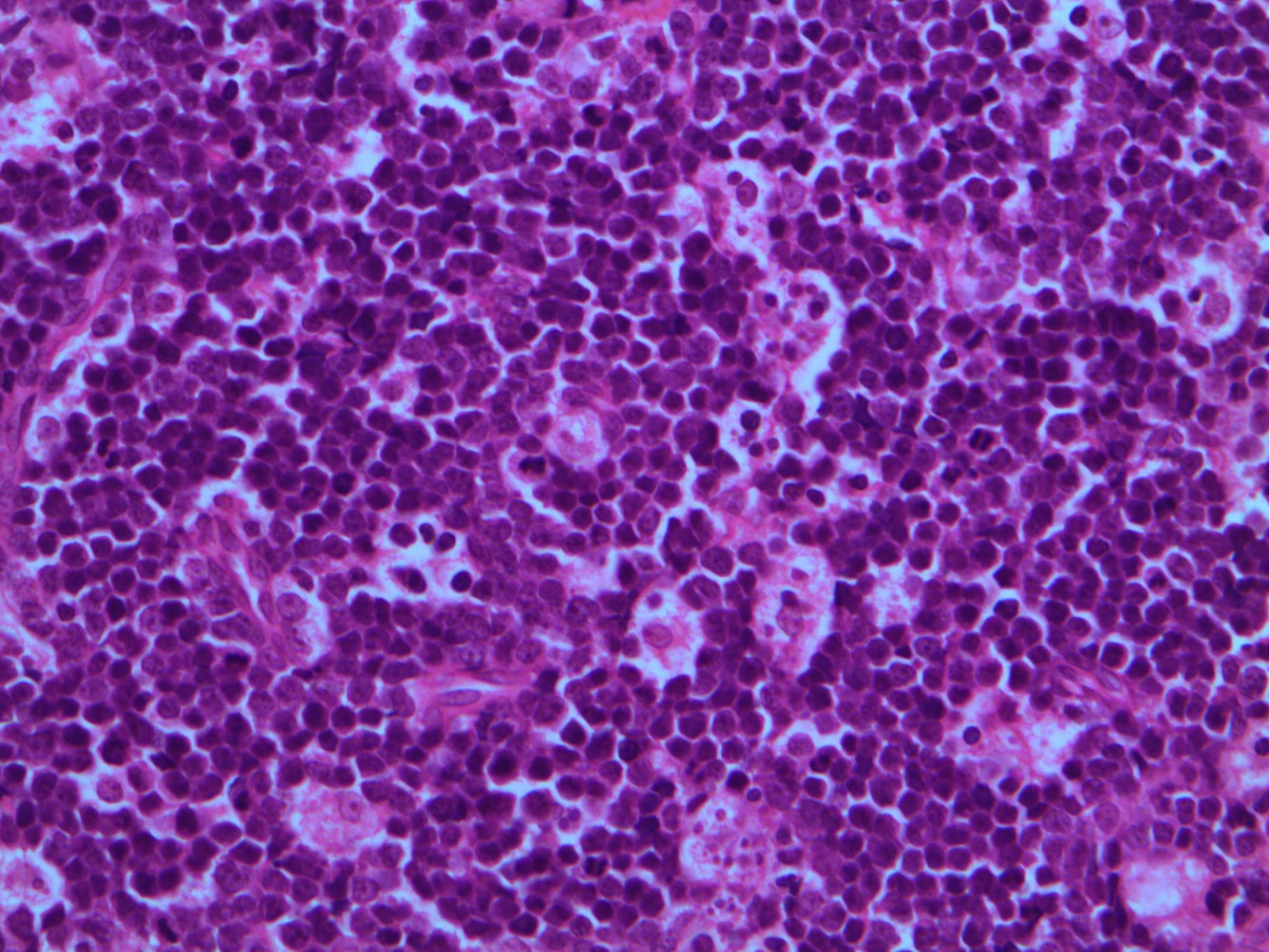

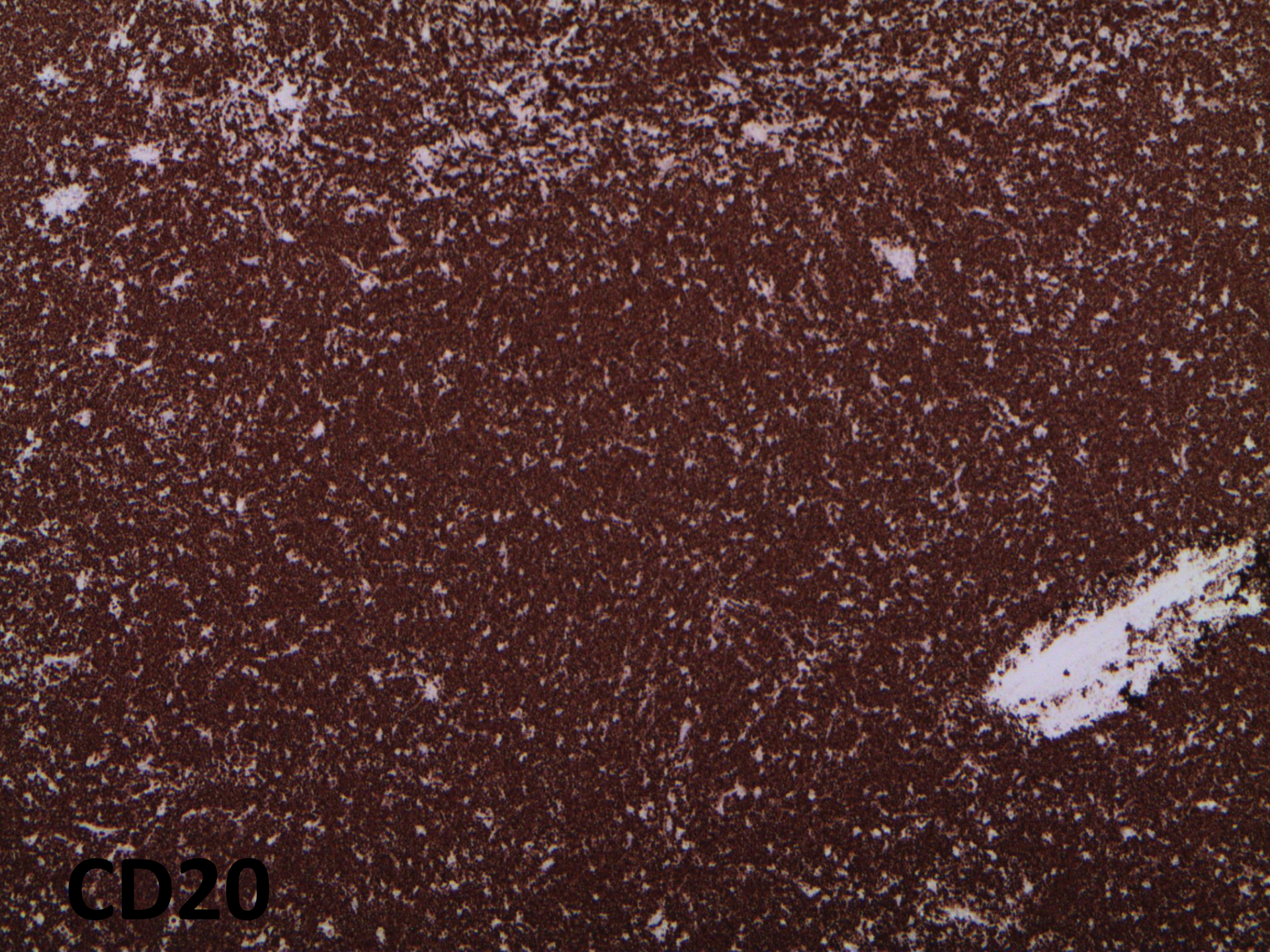

CD20

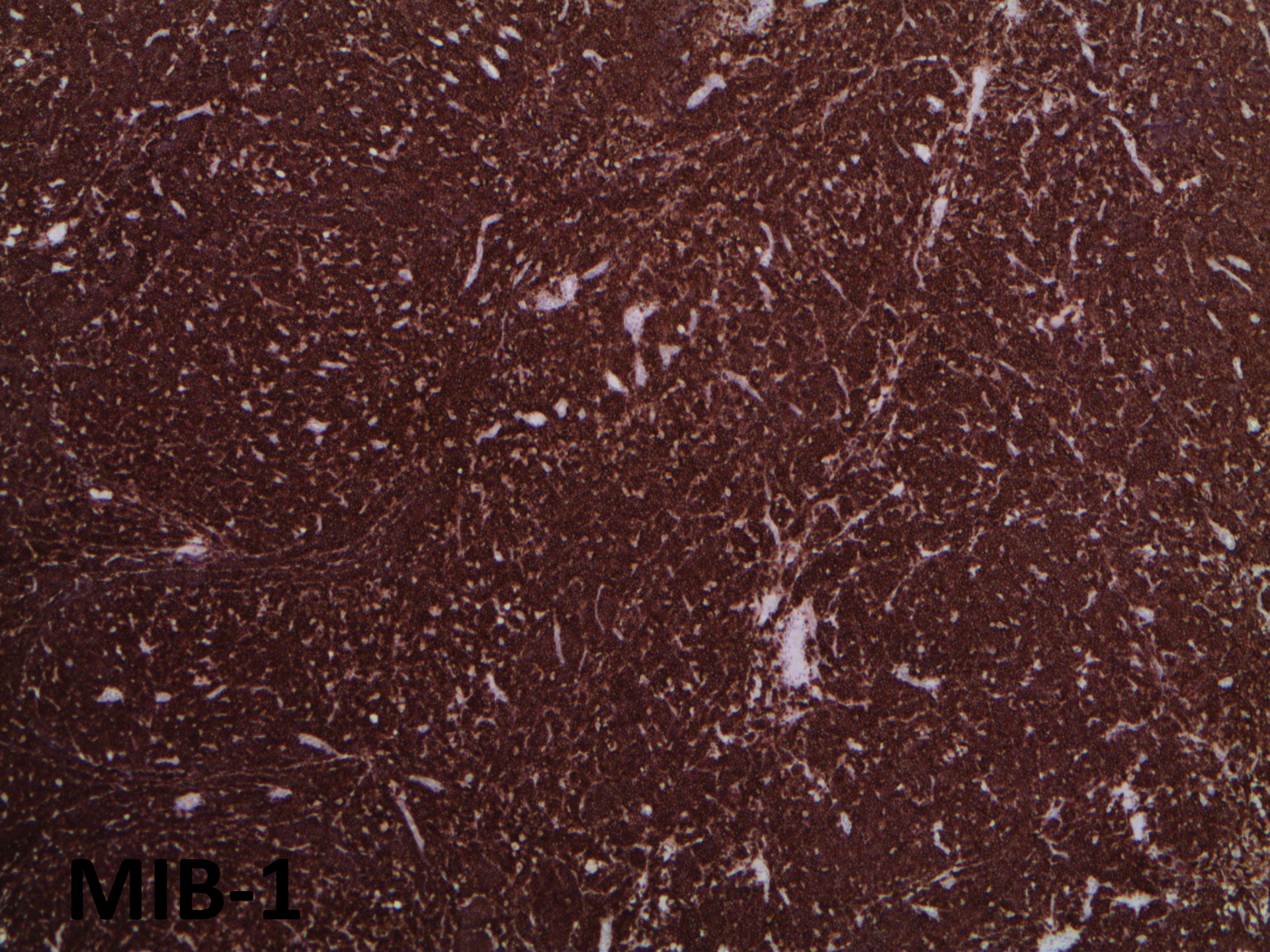

MIB-1

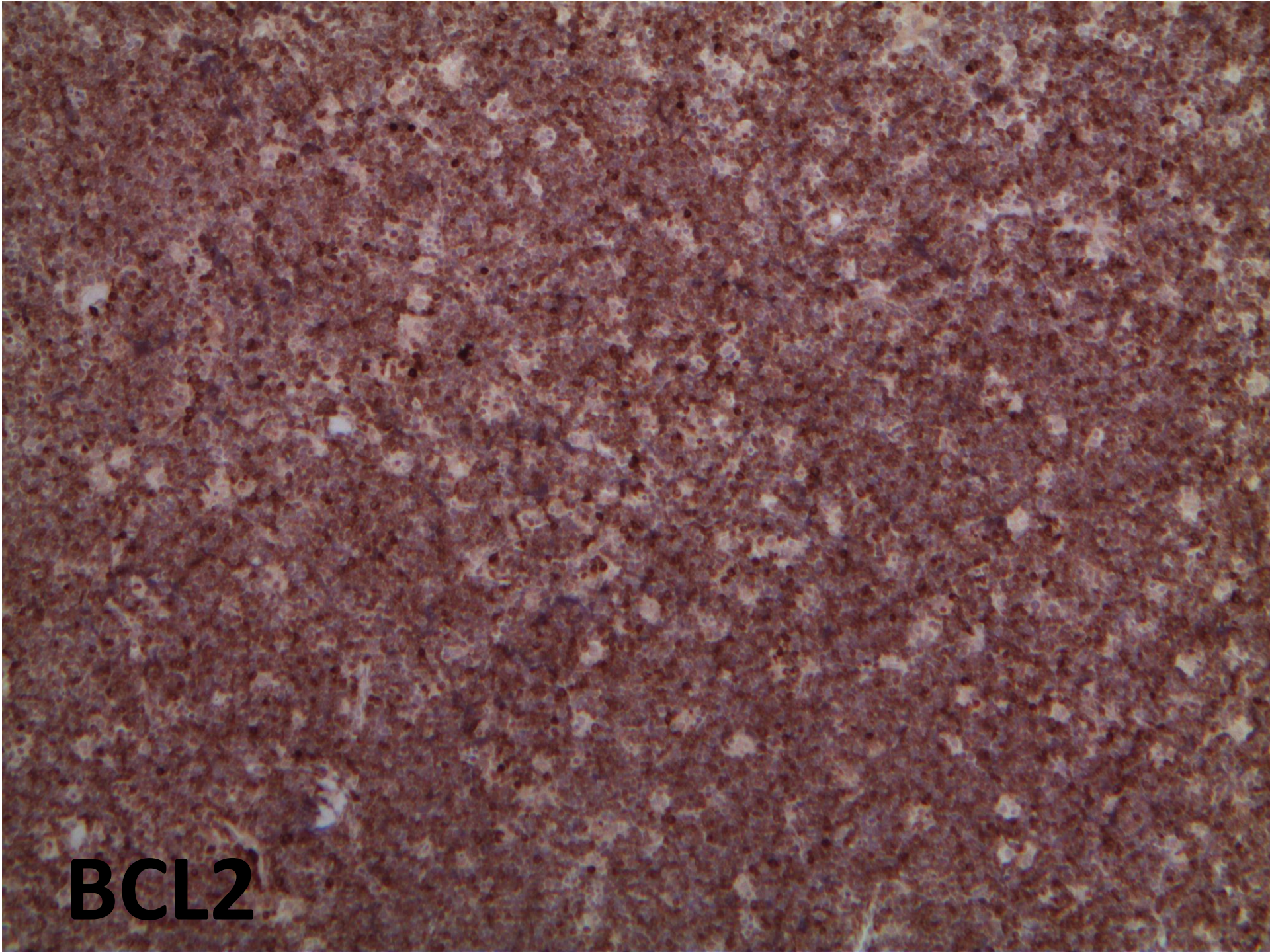

BCL2

Case 55



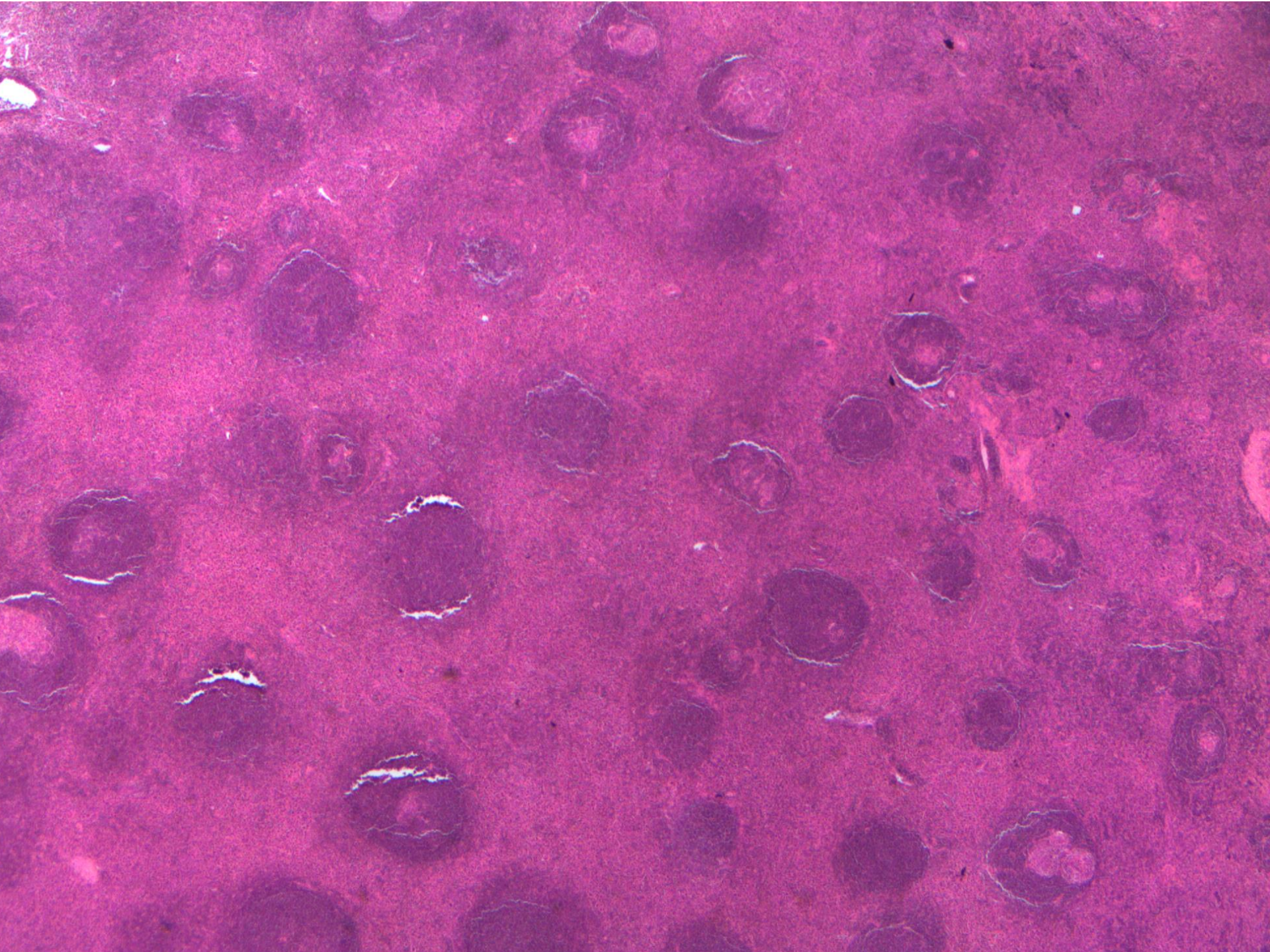

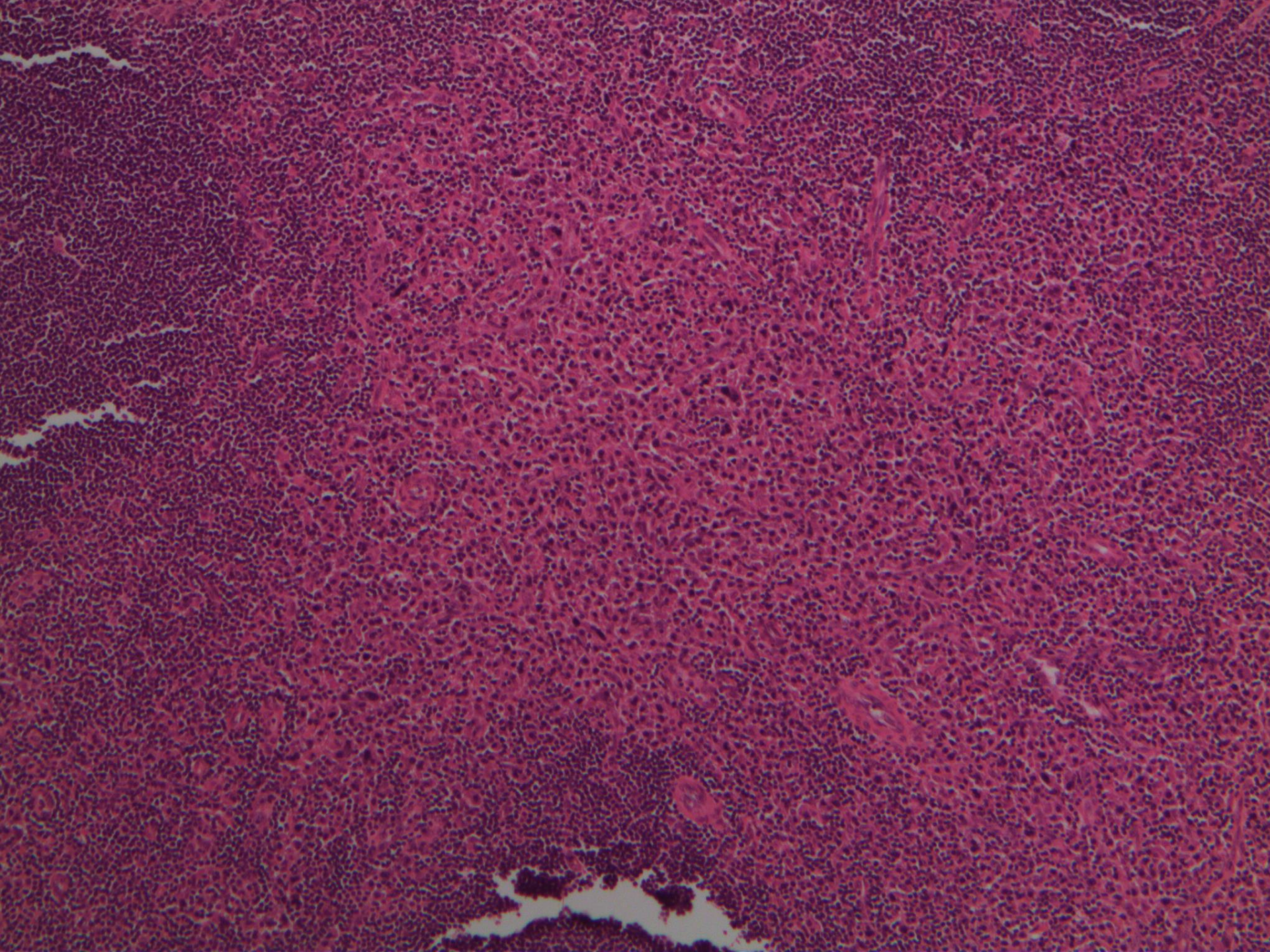

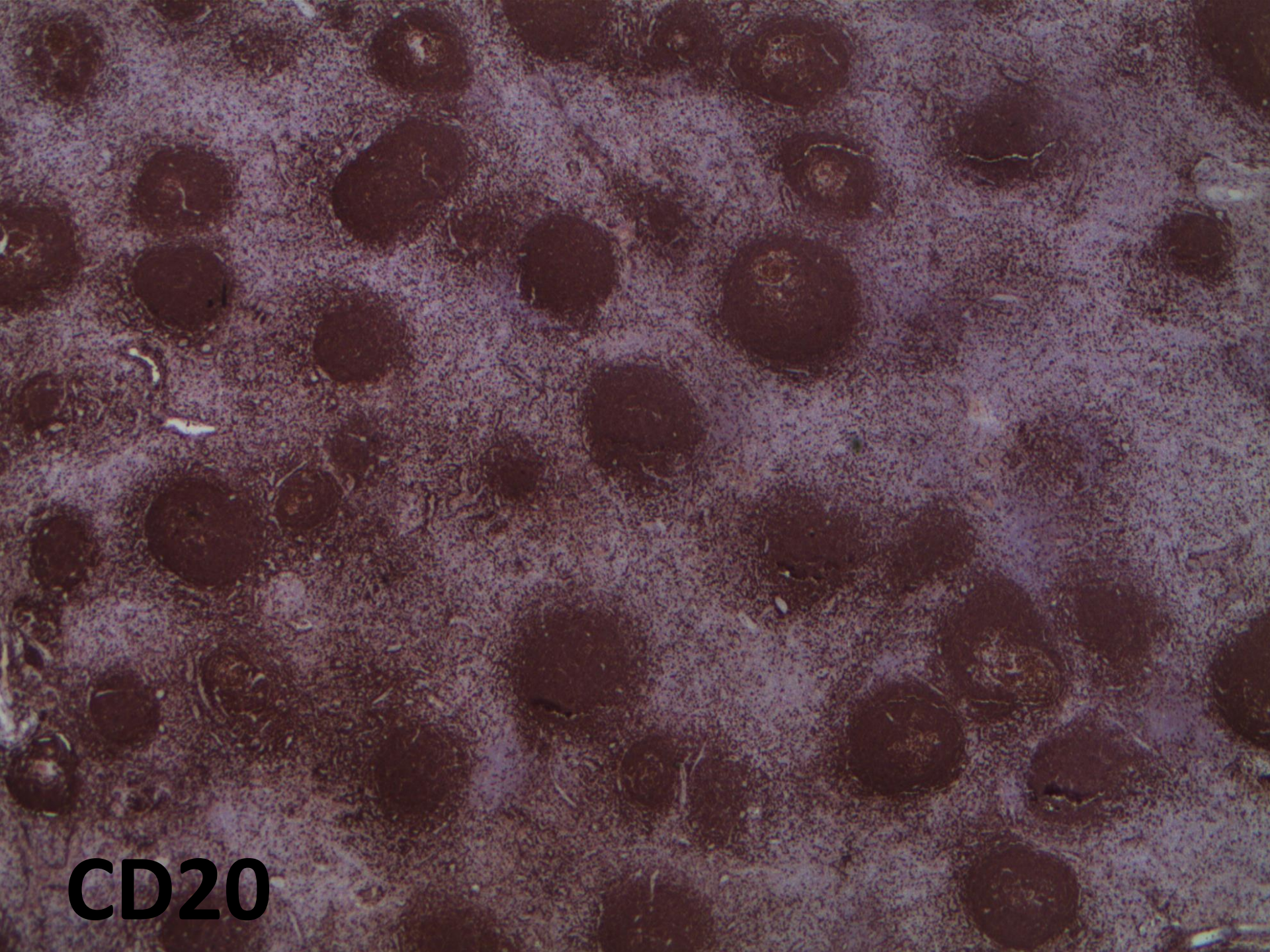

CD20



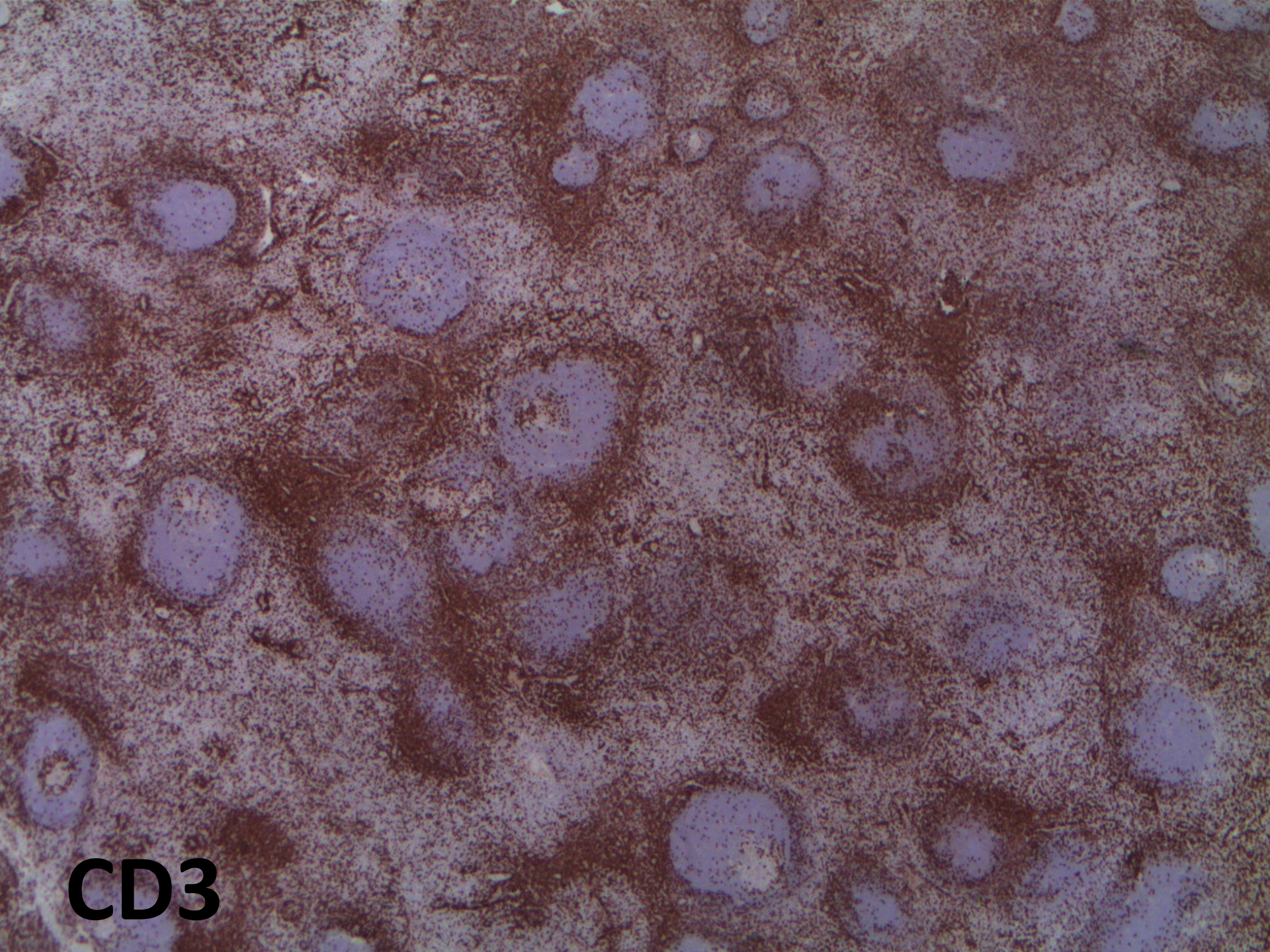

CD3

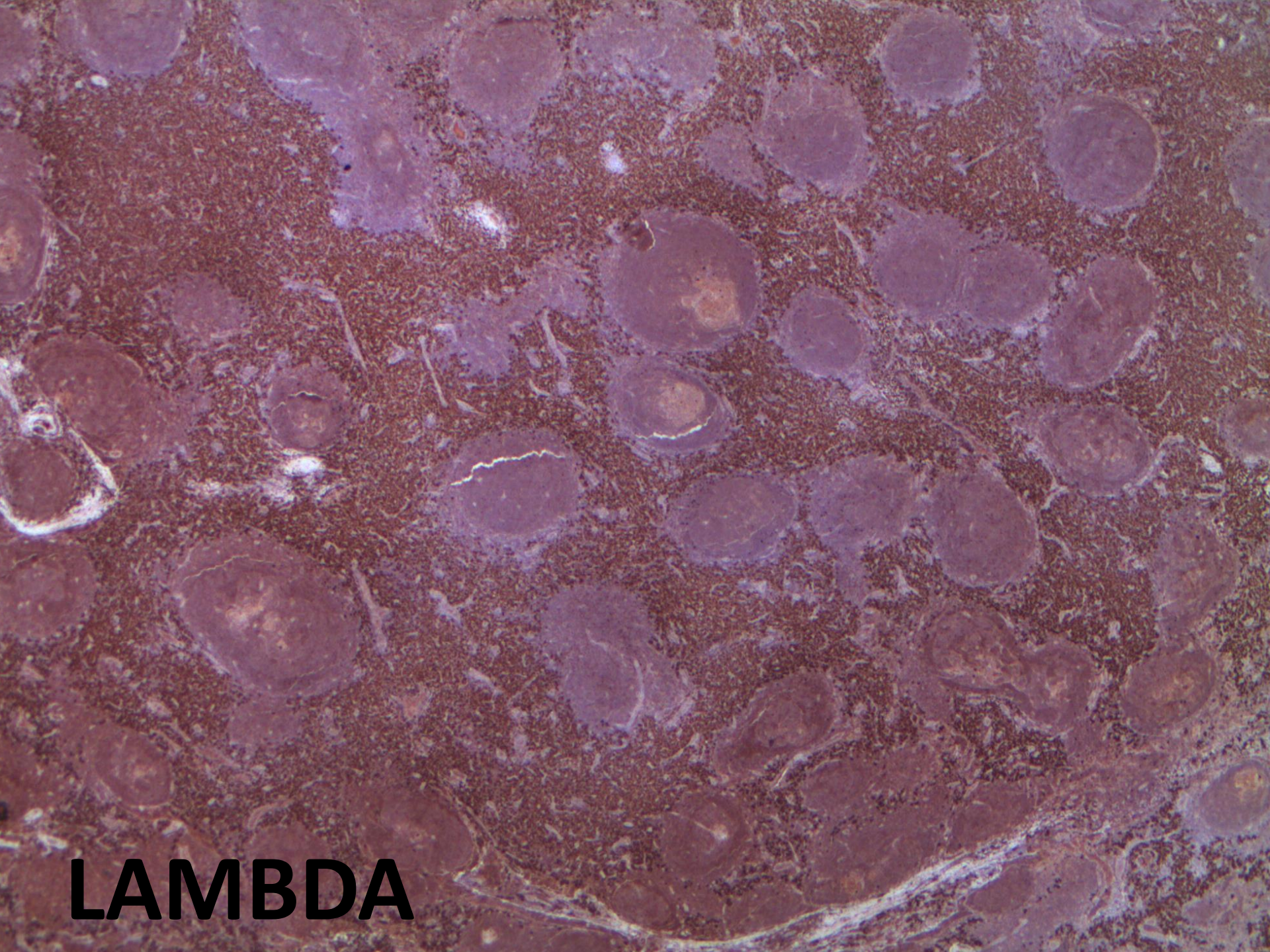

LAMBDA

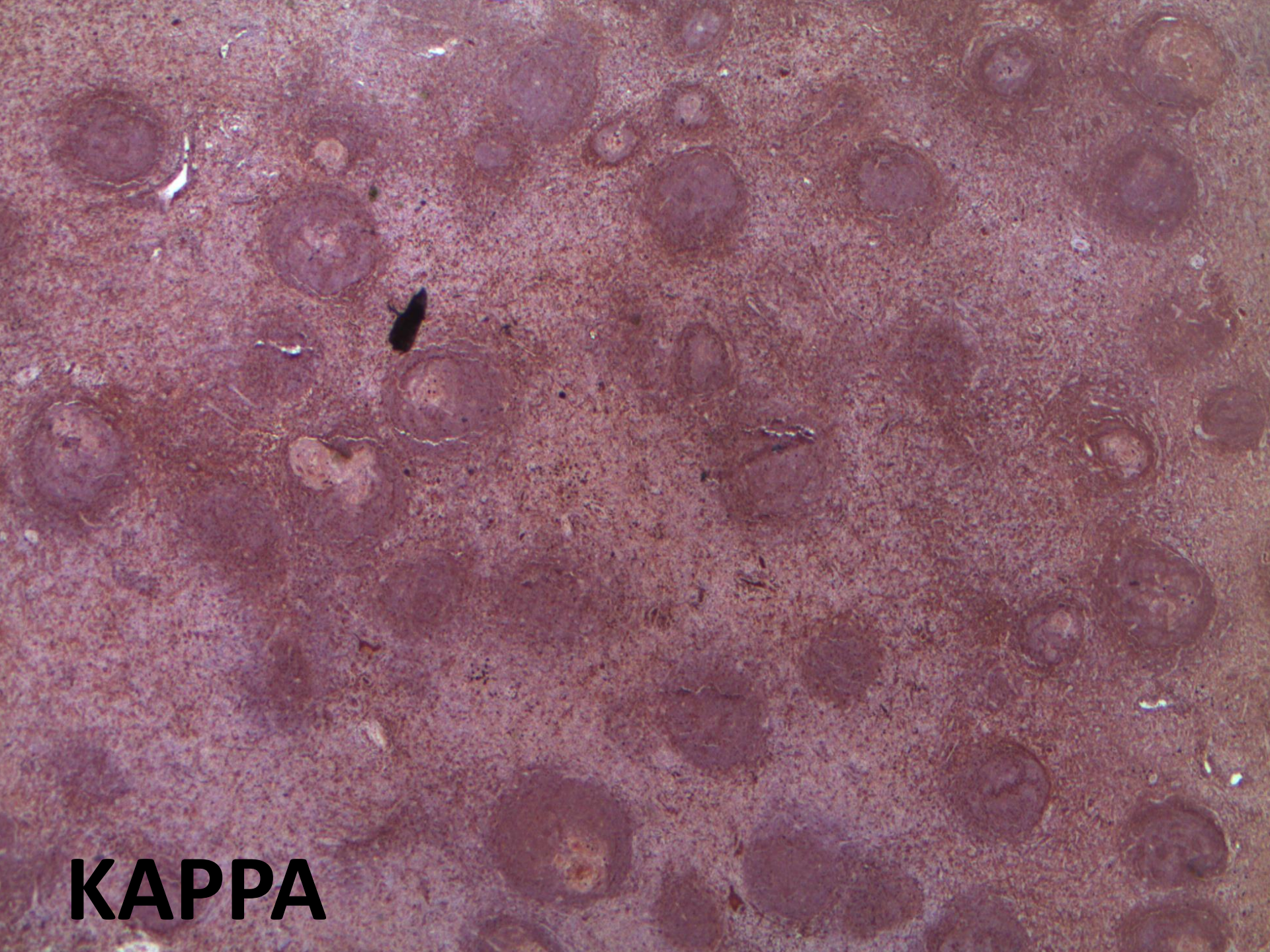

KAPPA

Case 13



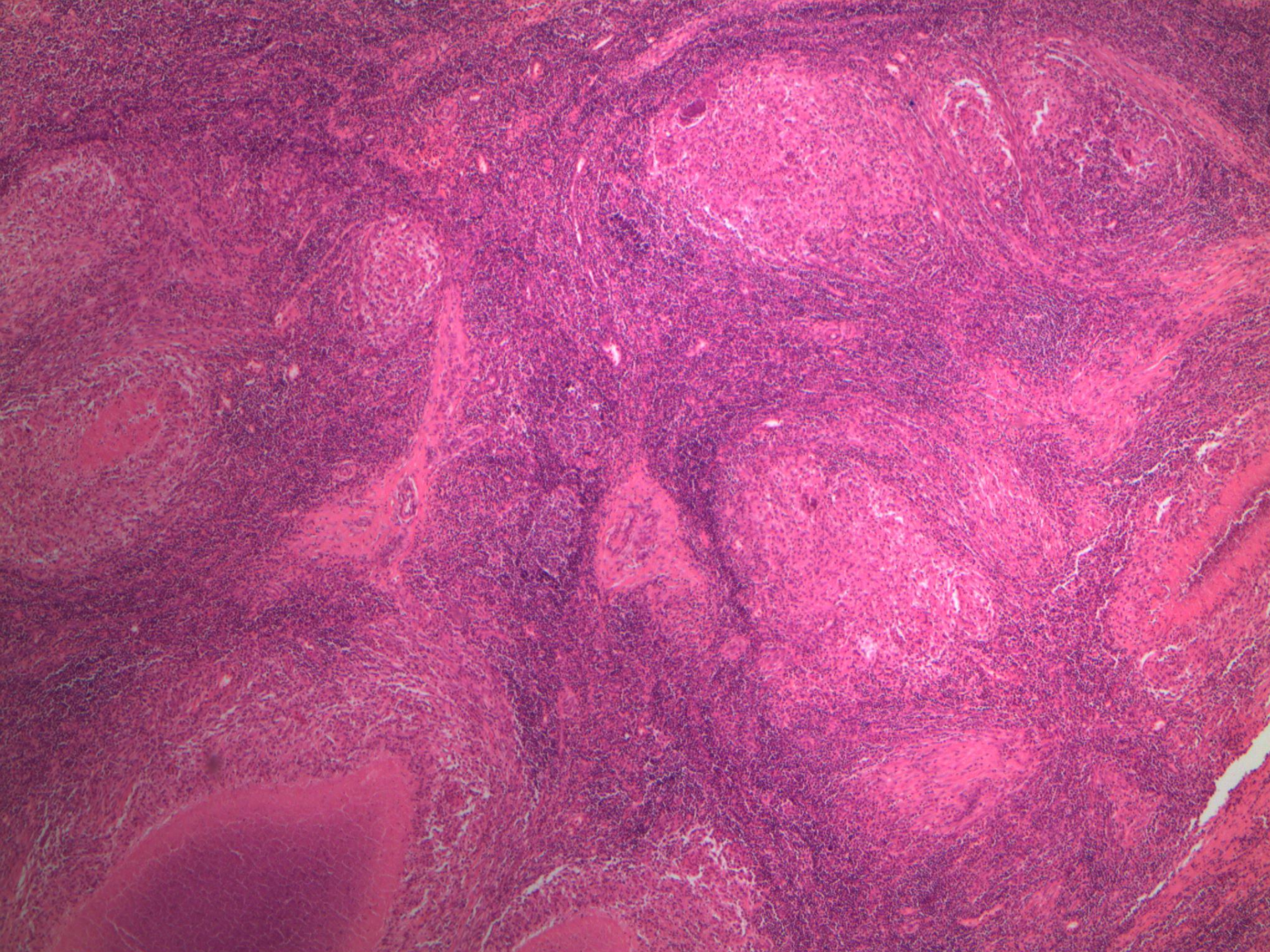

Case 2



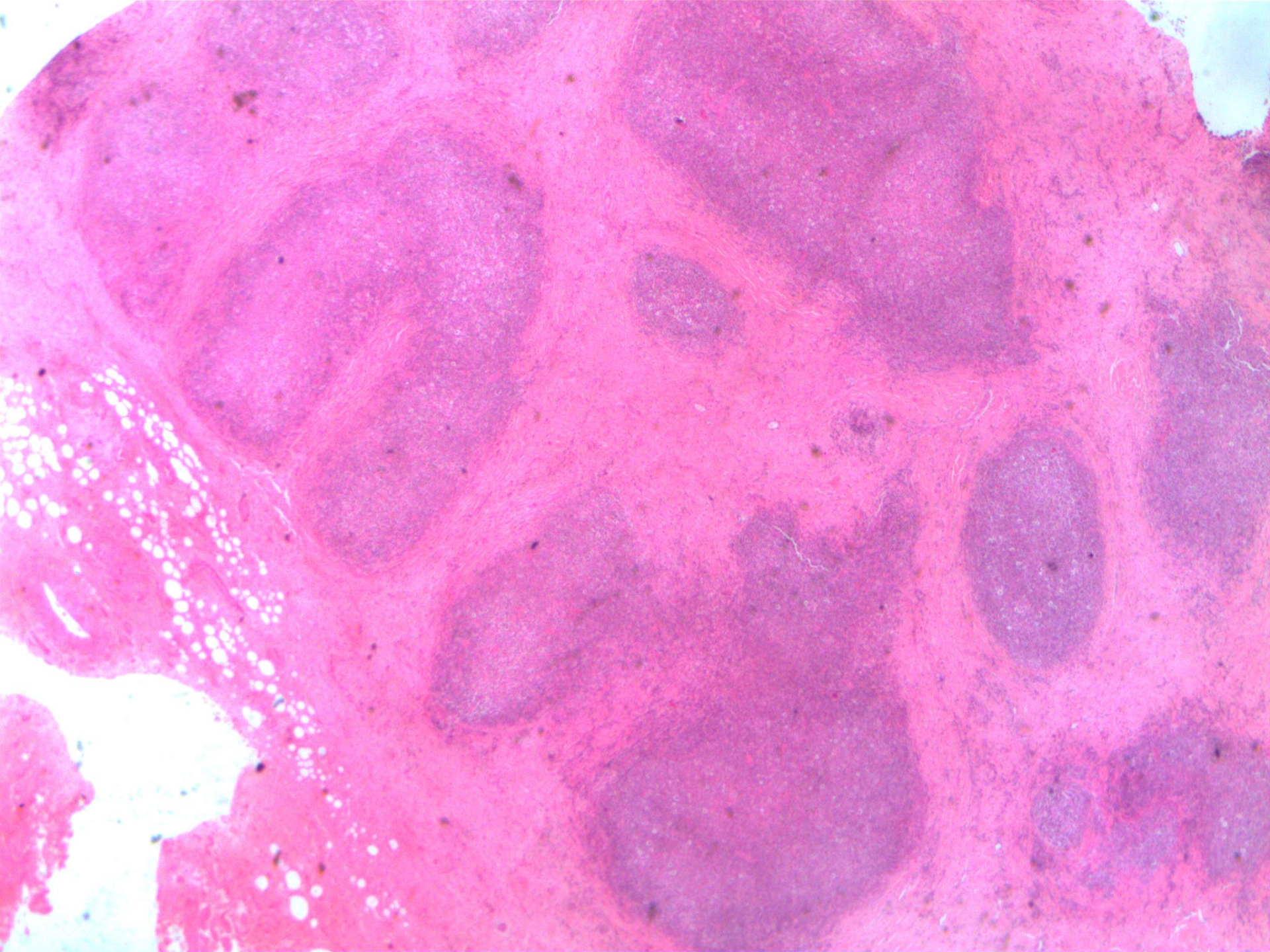

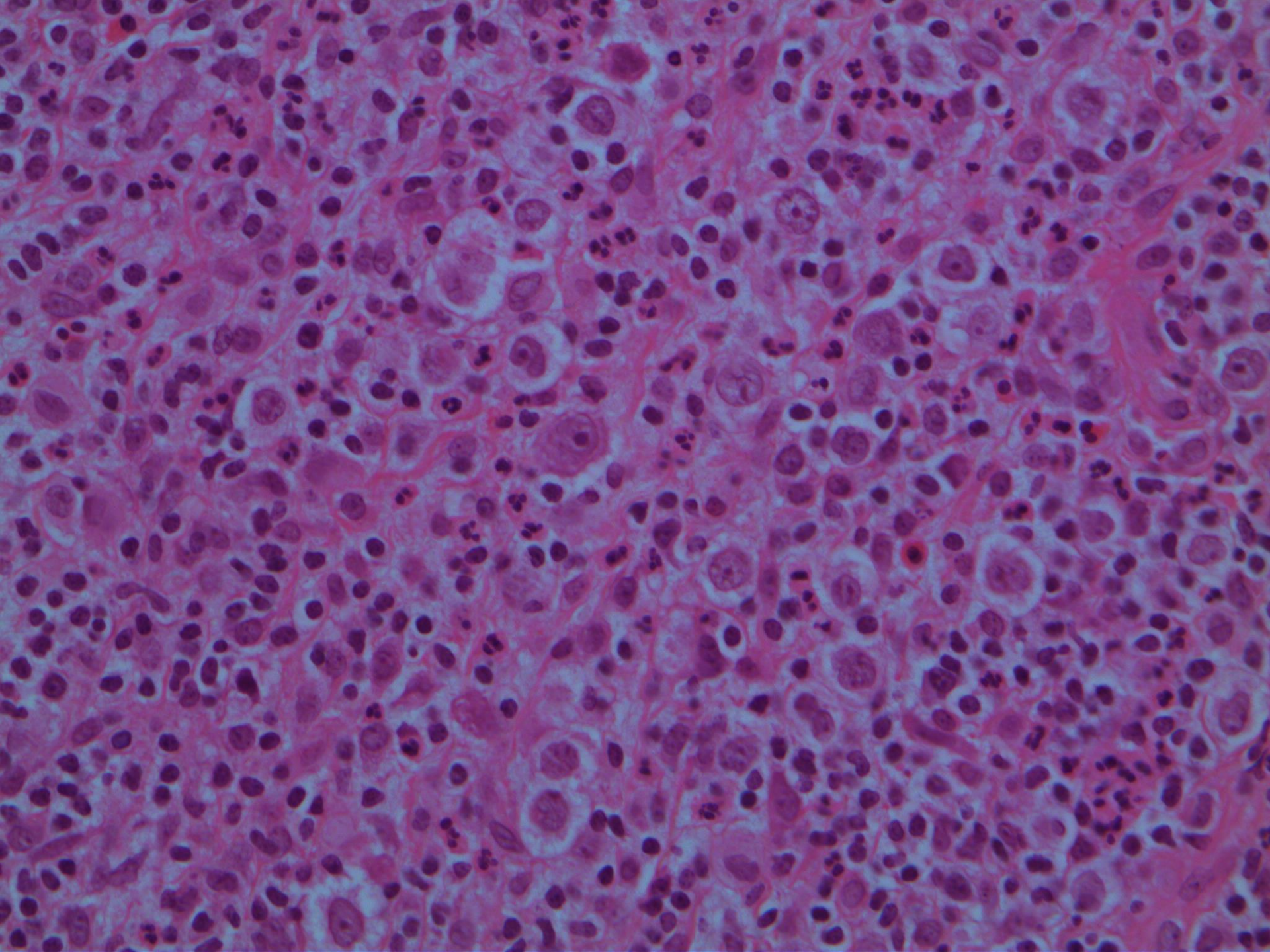

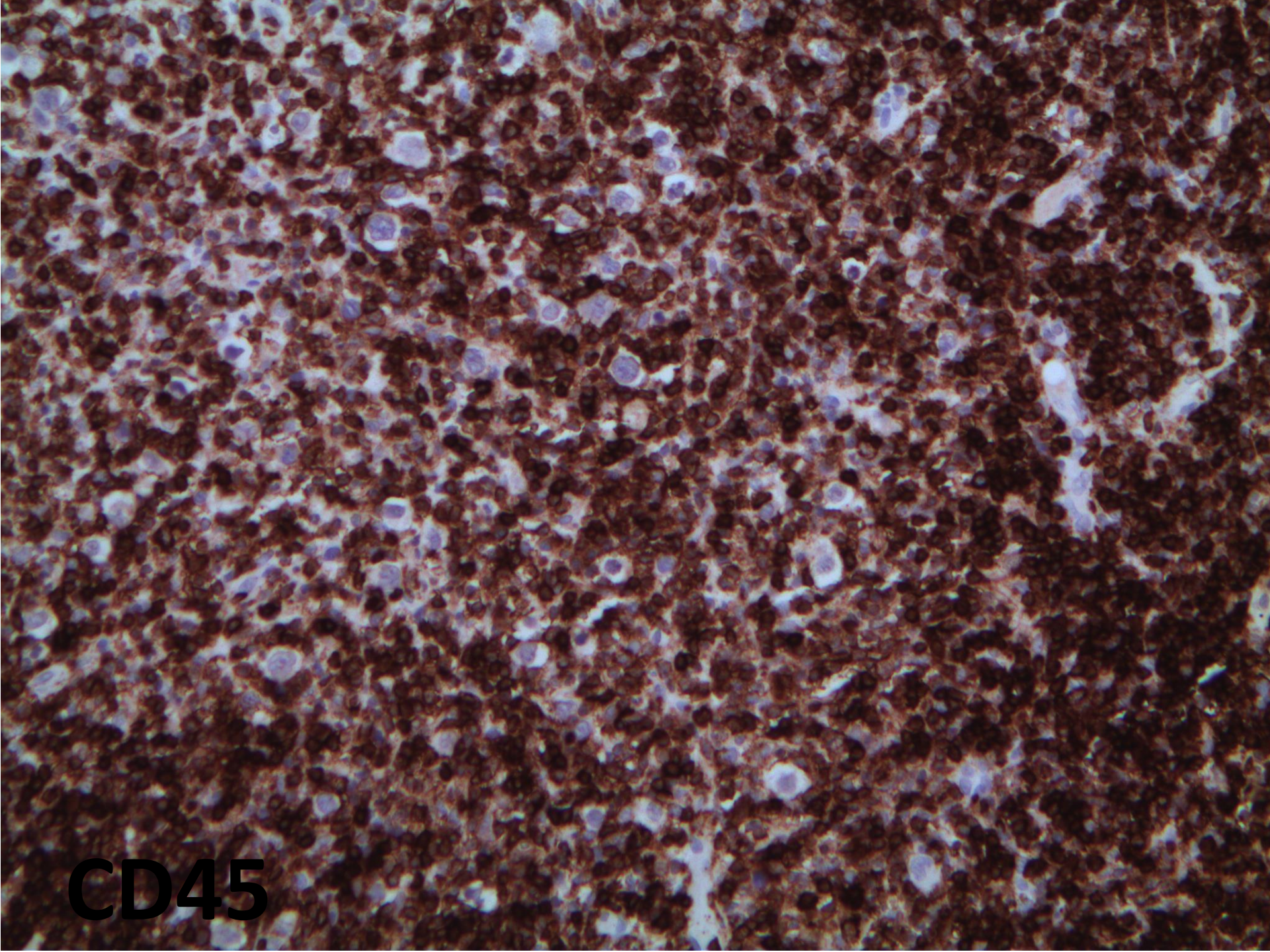

CD45



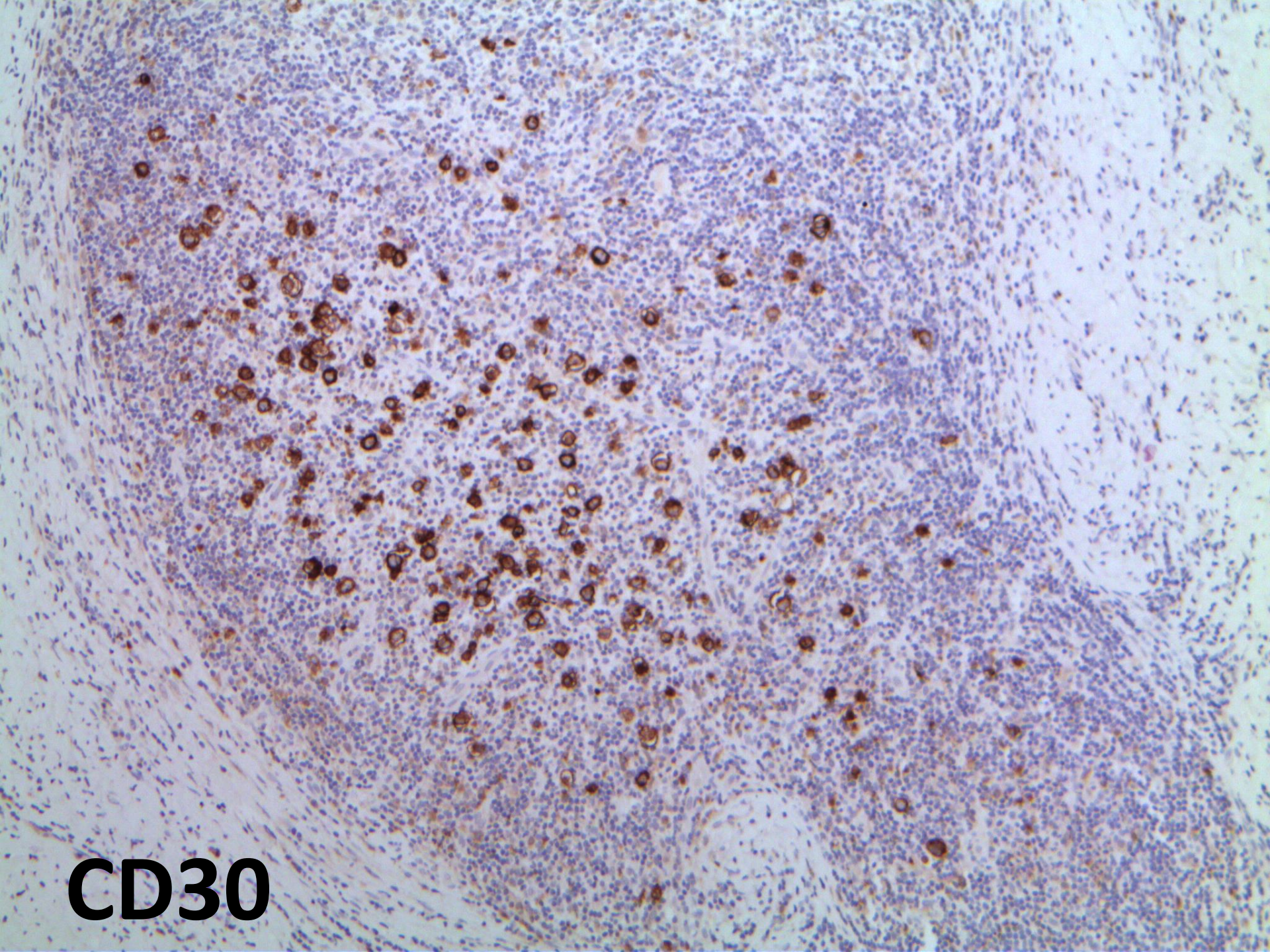

CD30

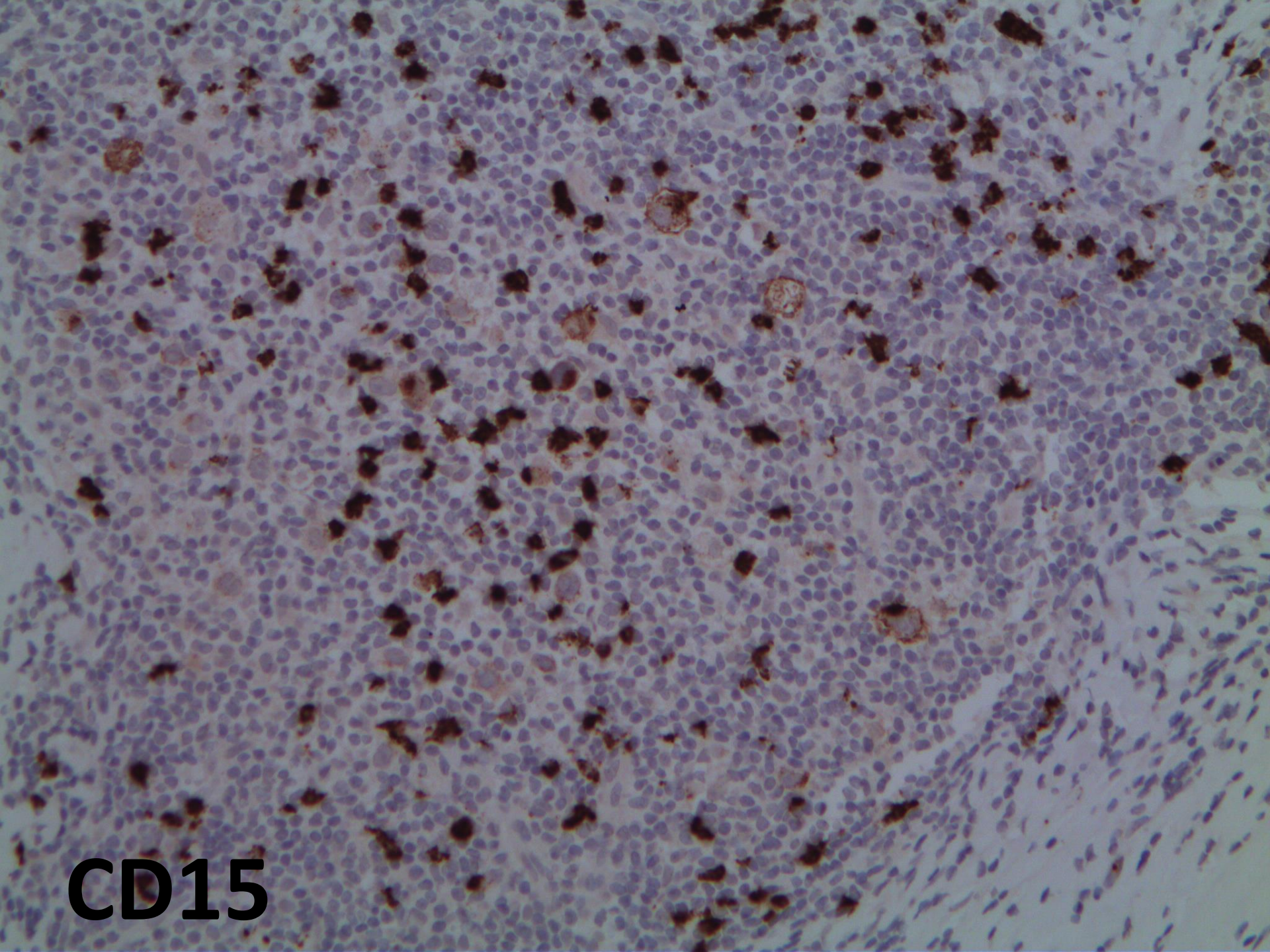

CD15

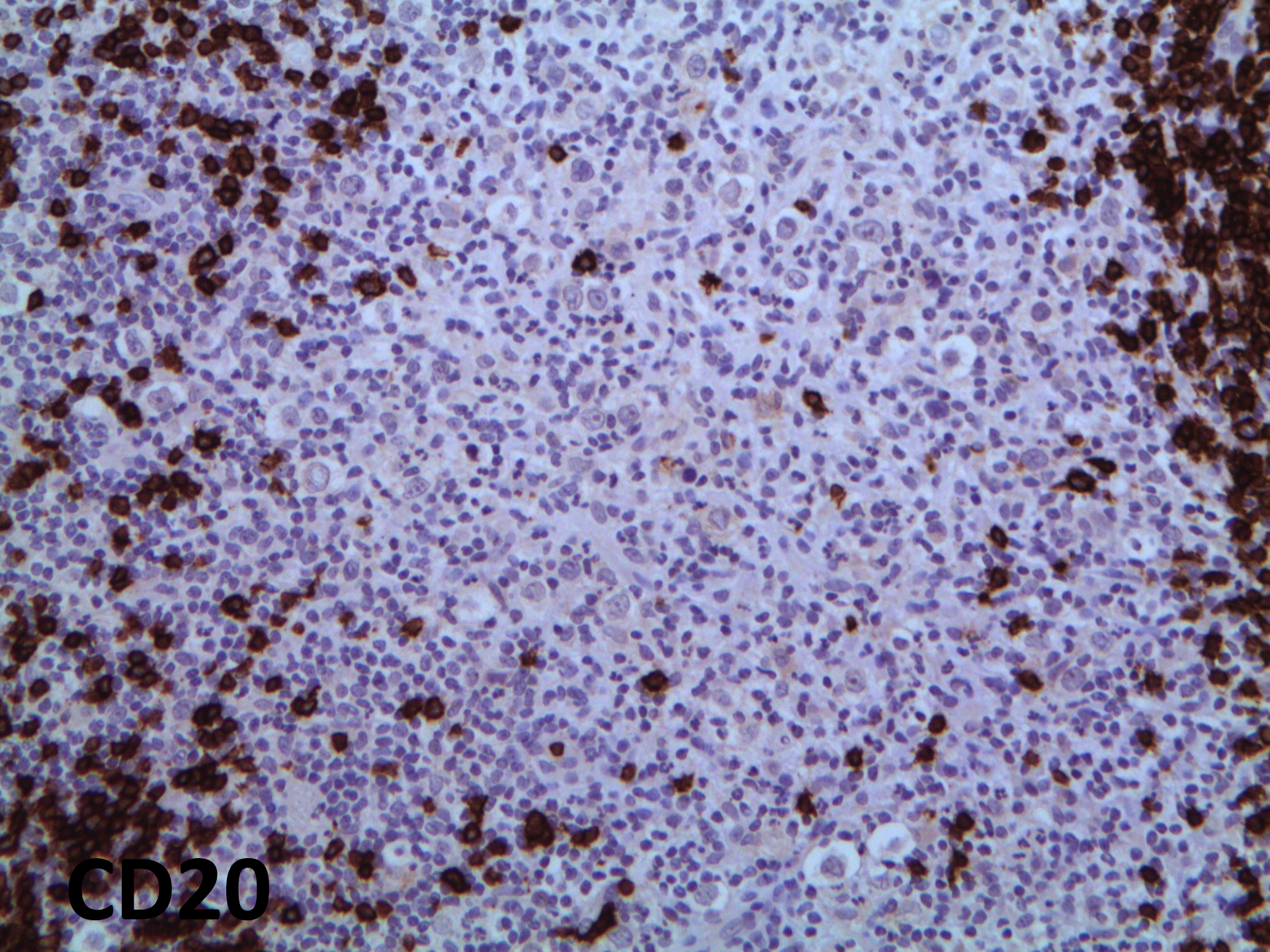

CD20

Case 201

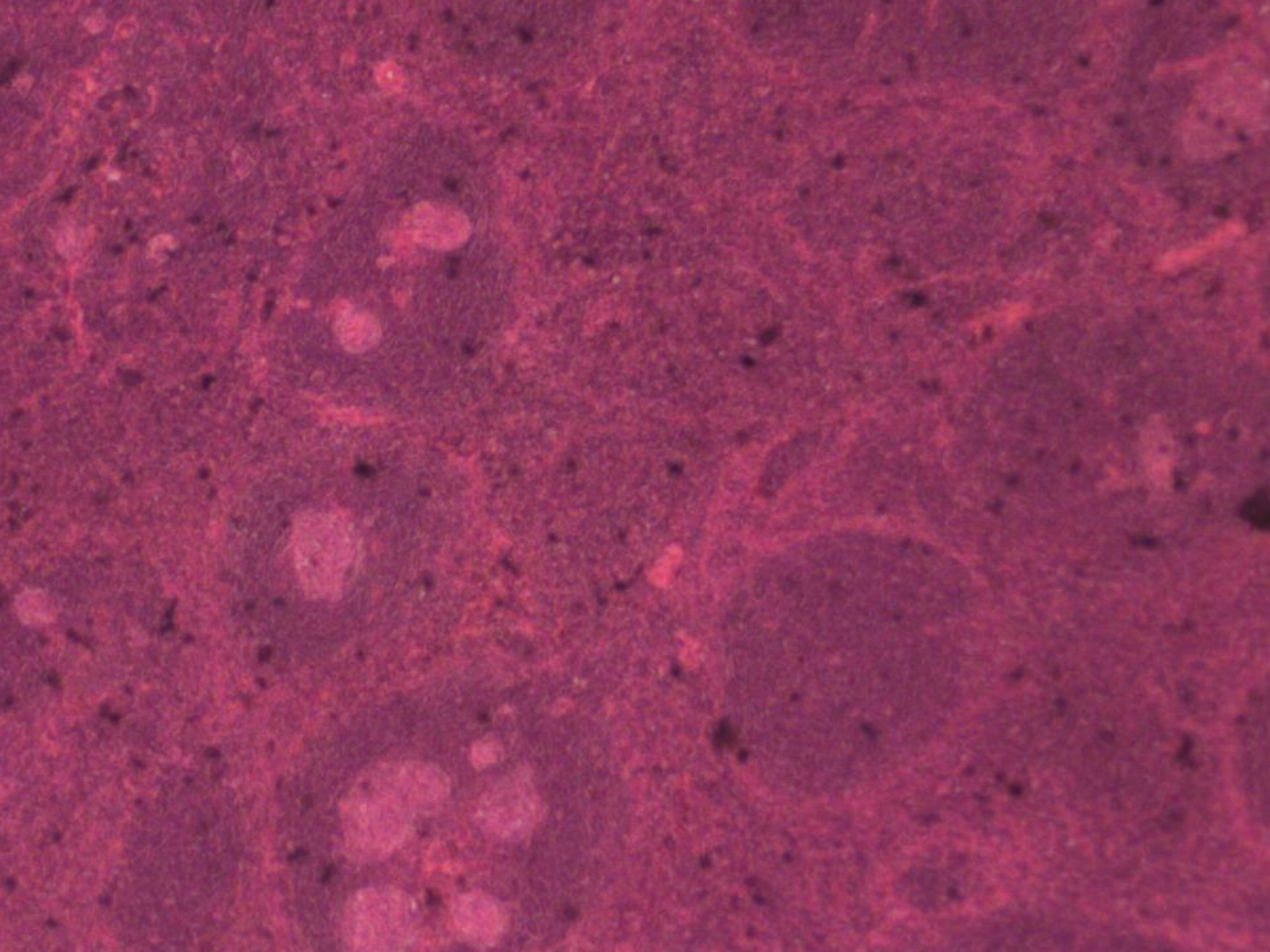

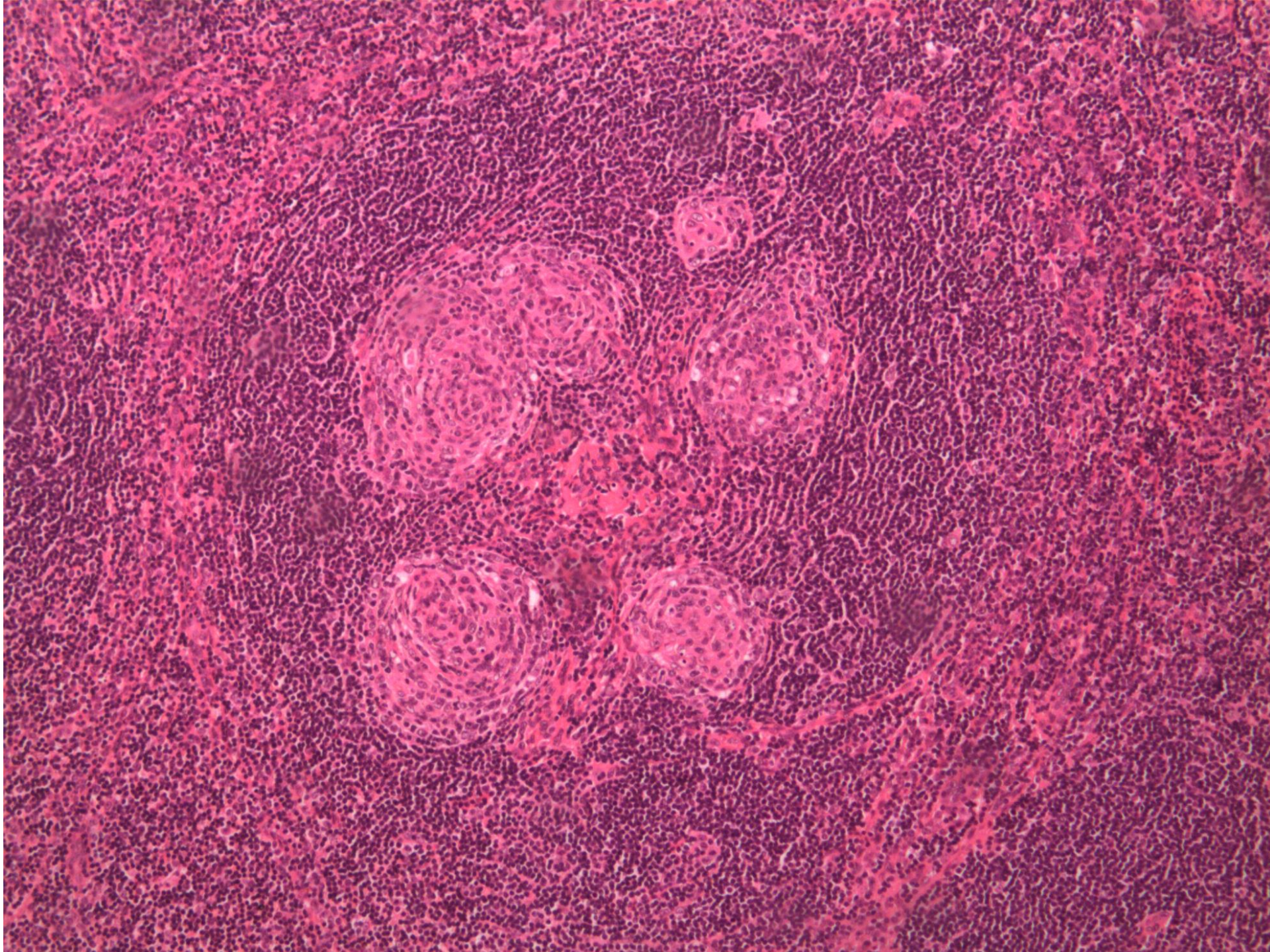

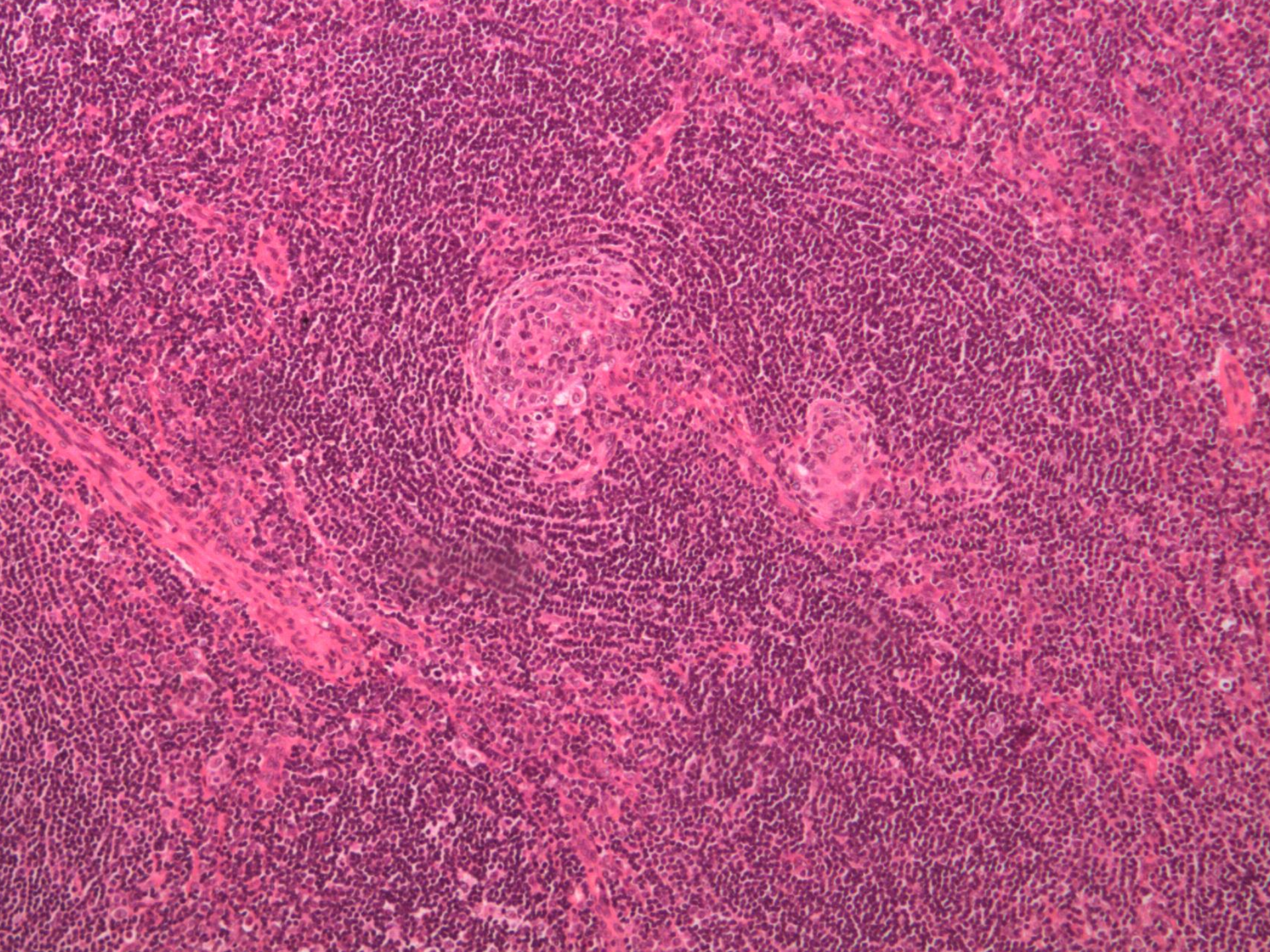

Case 10



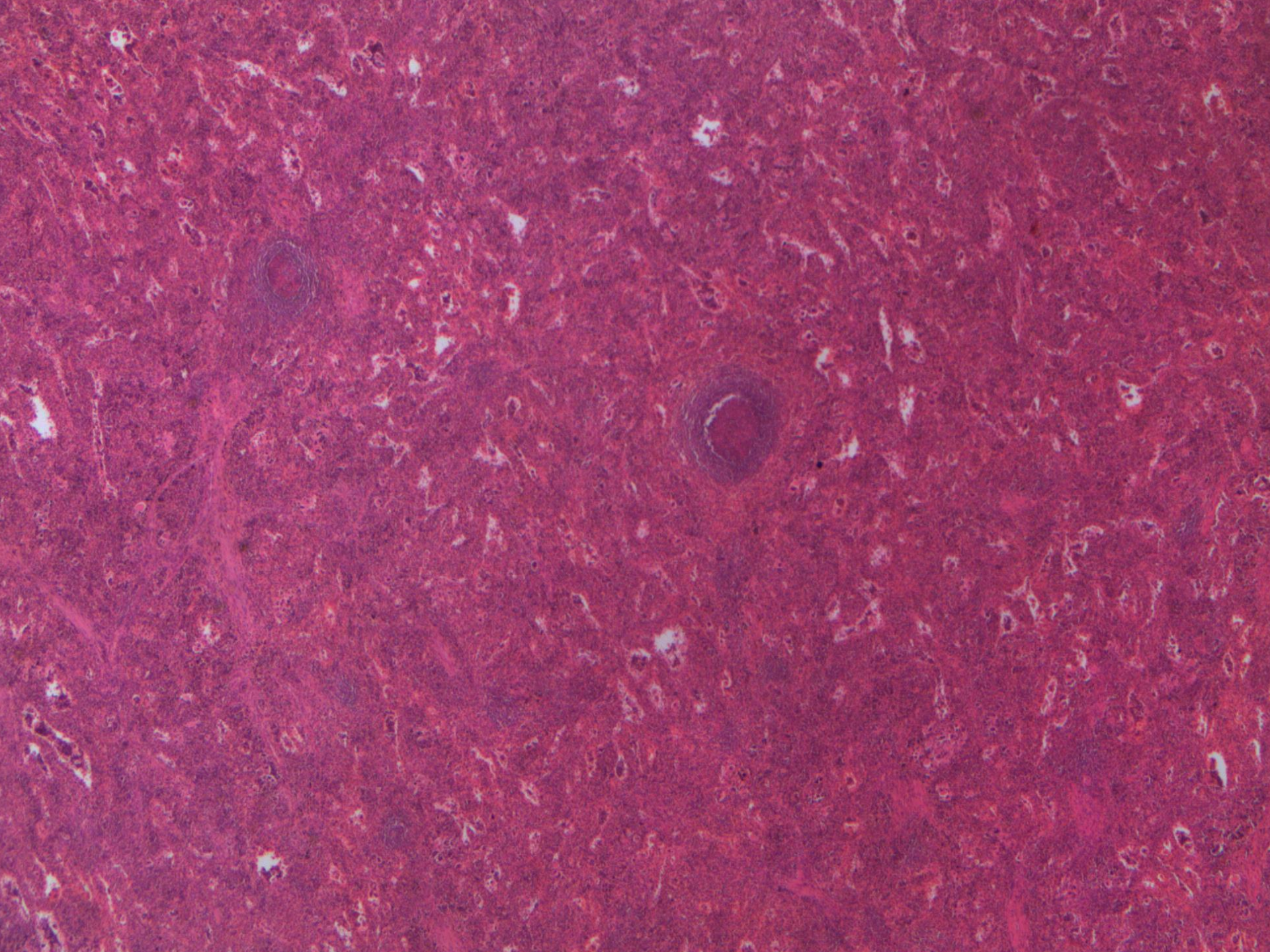

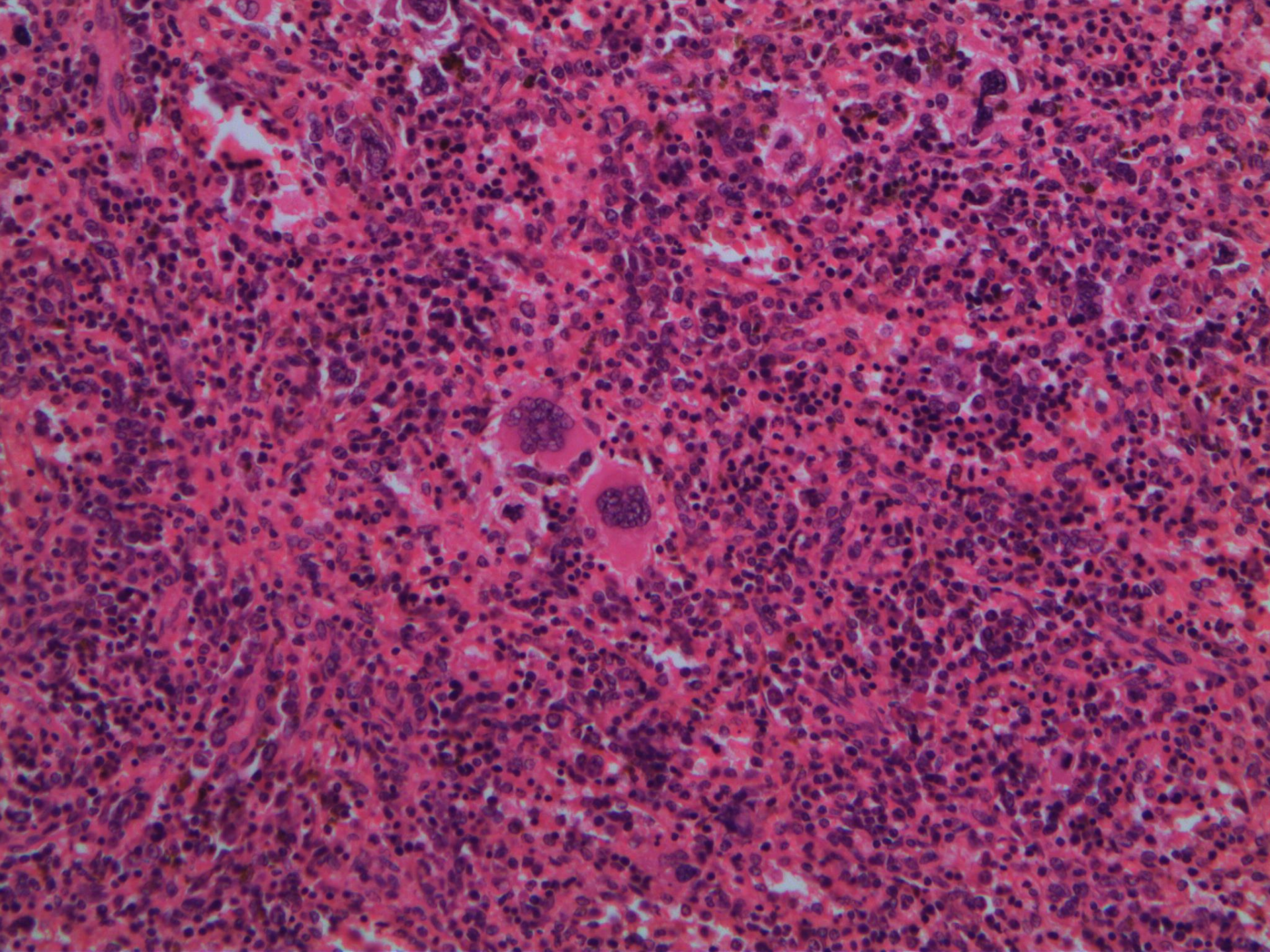

Case 34



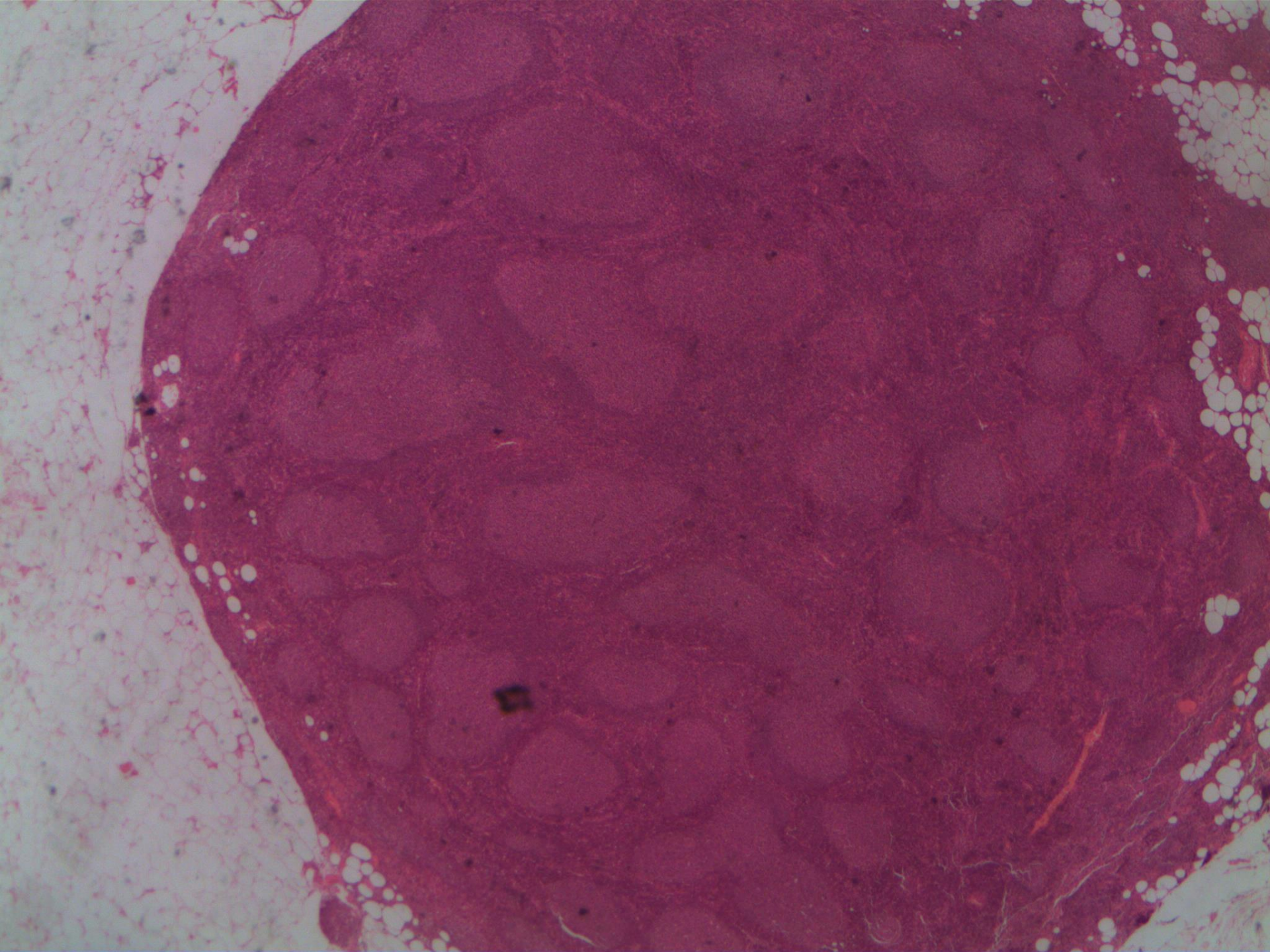

Case 33



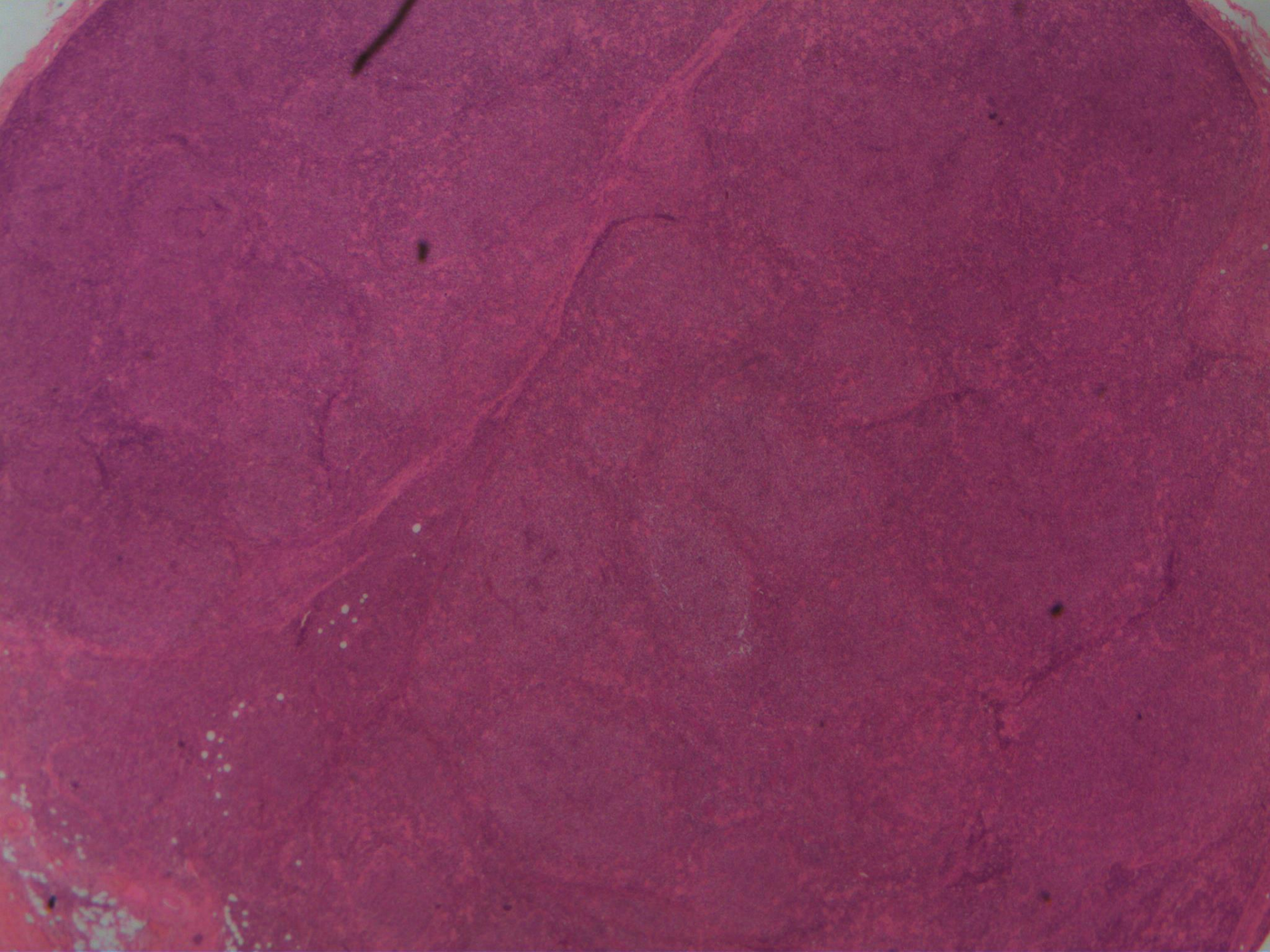

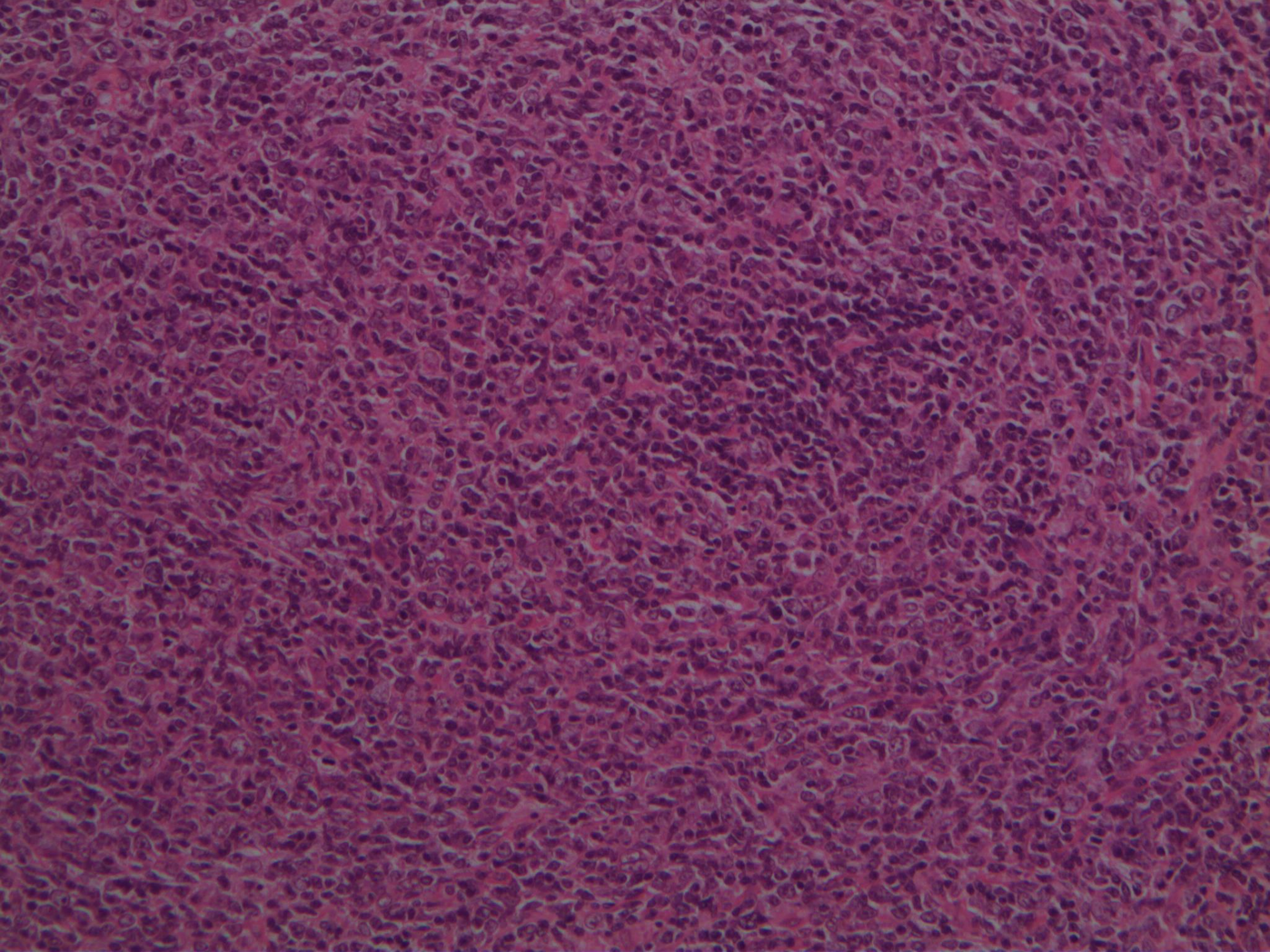

Case 11

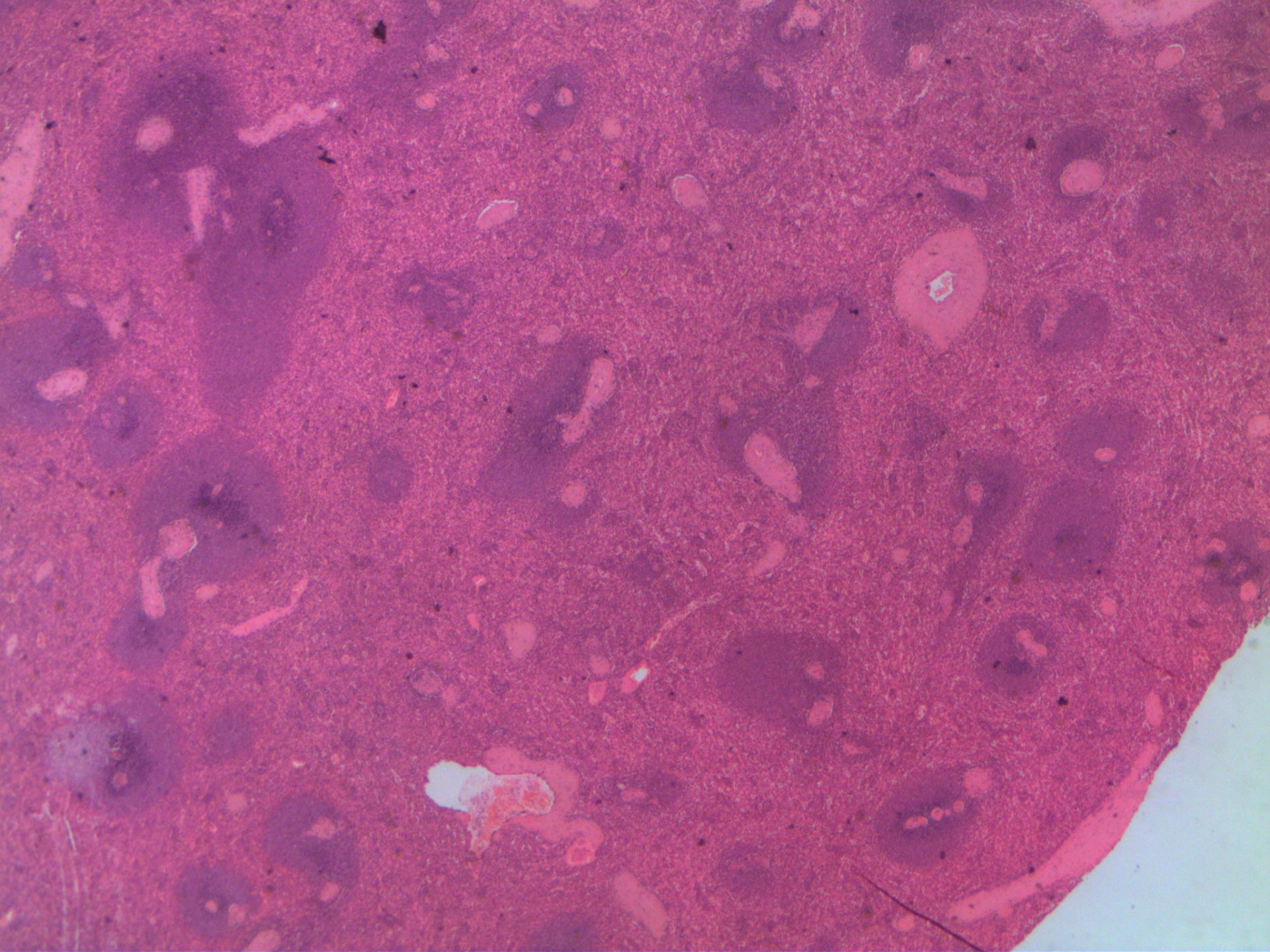

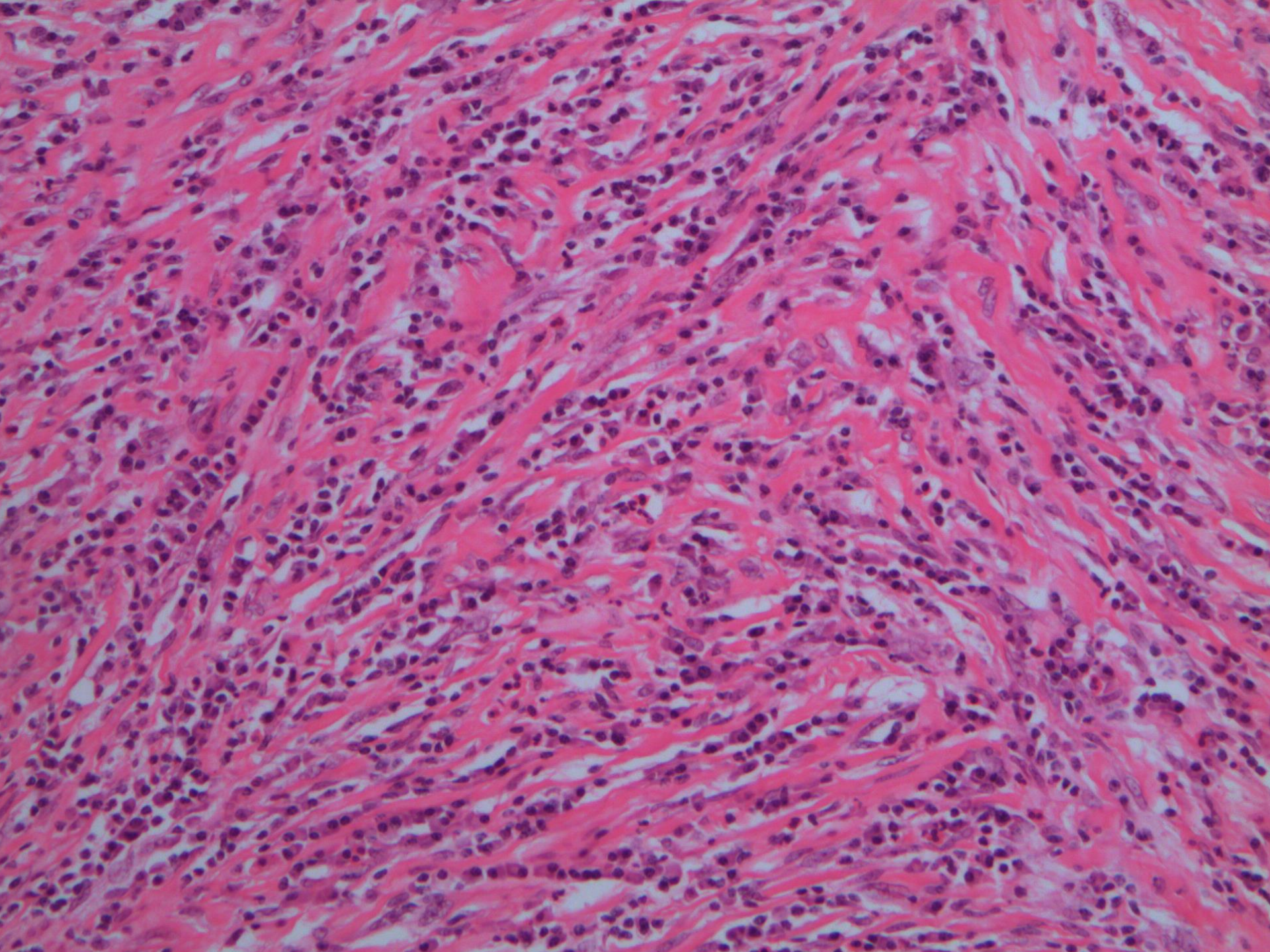

Case 57

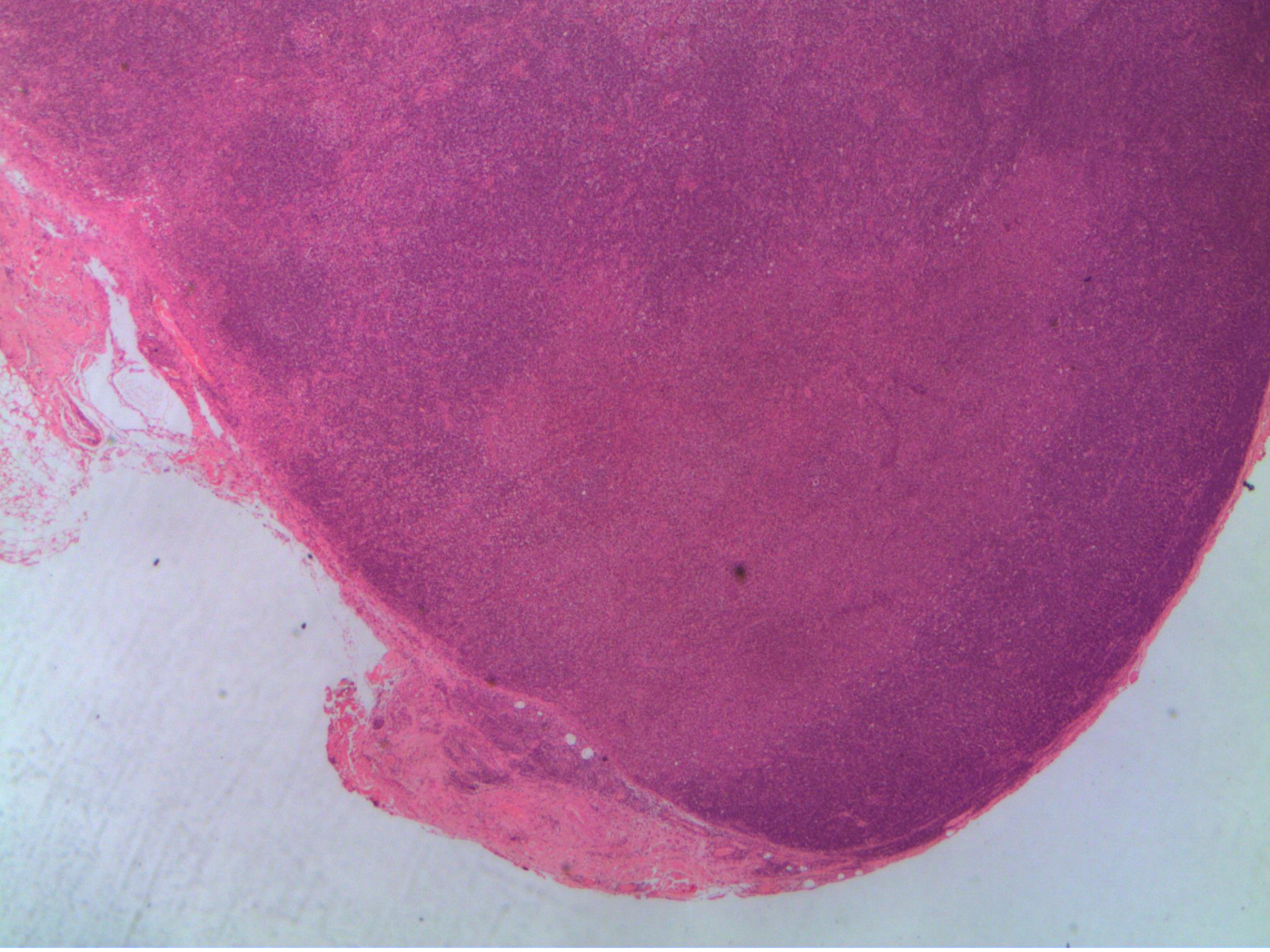

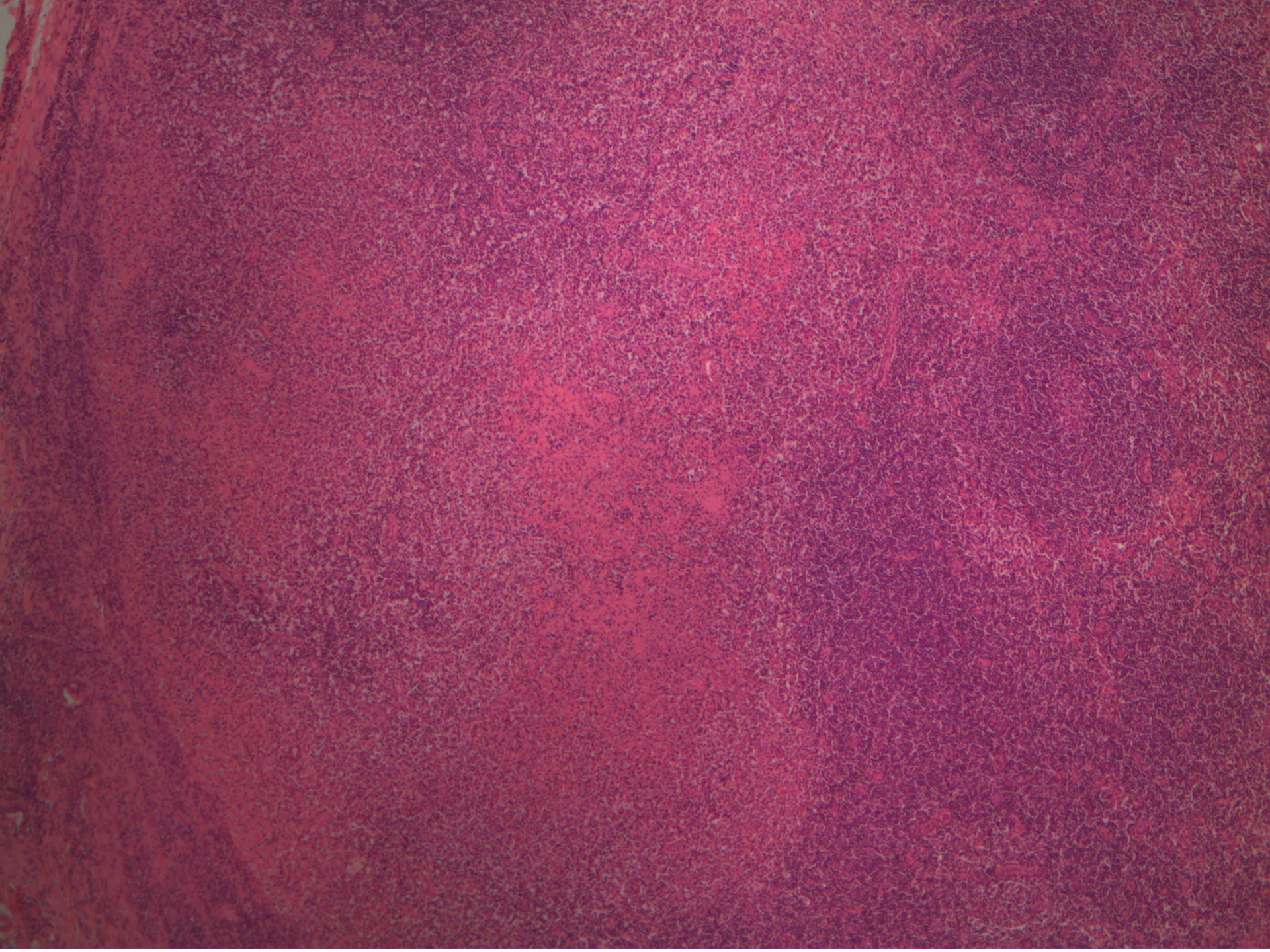

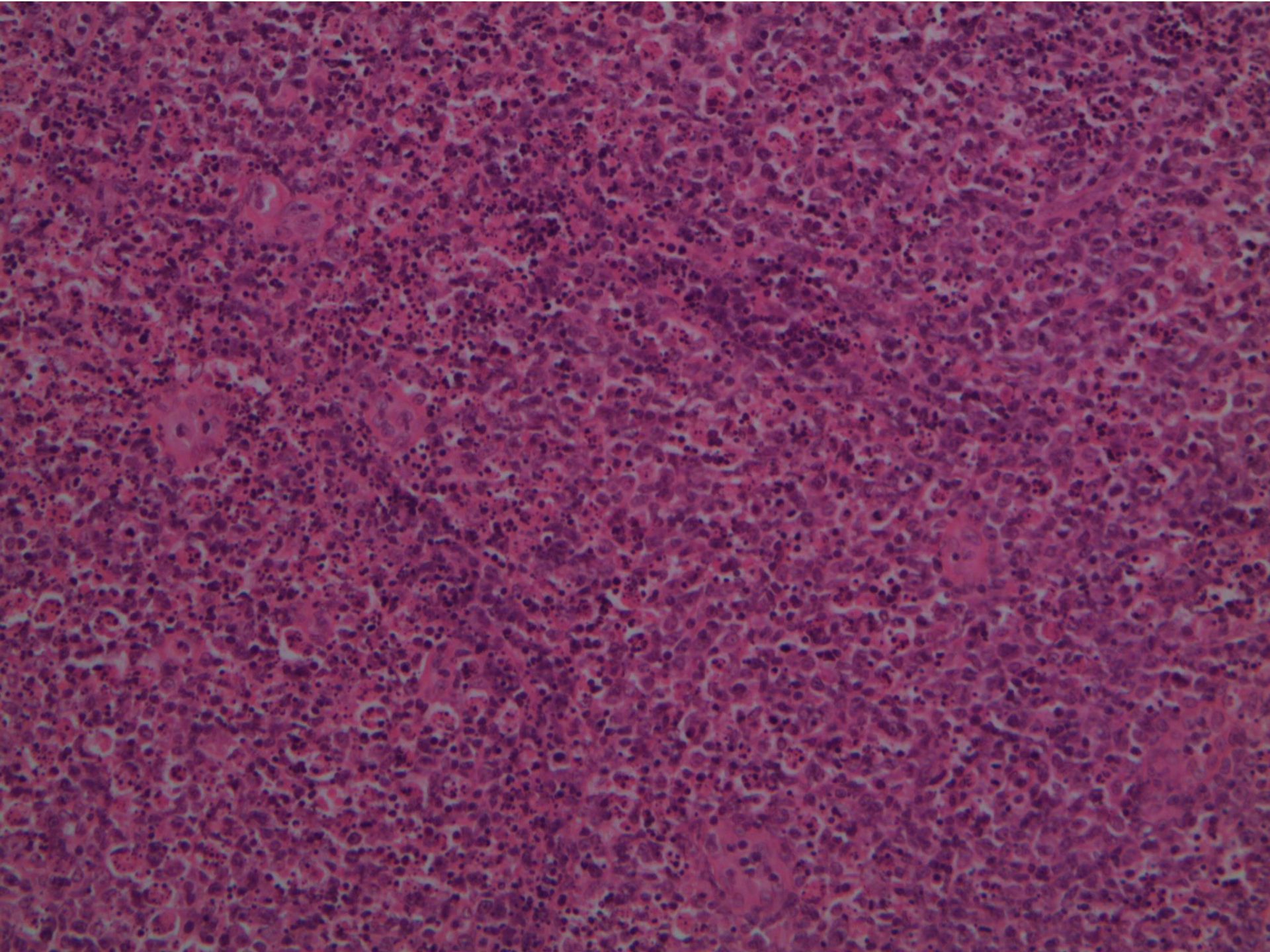

Case 14



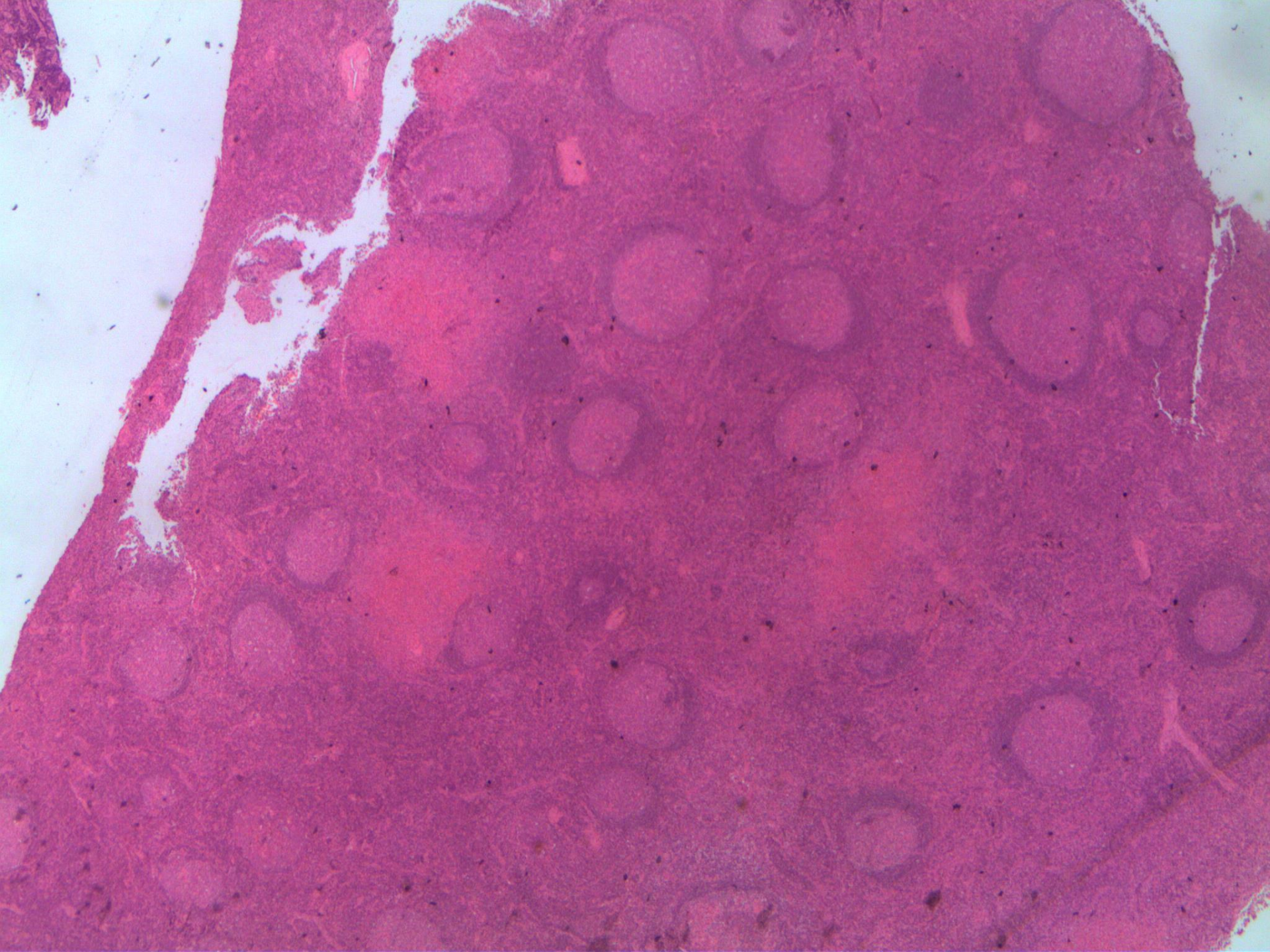

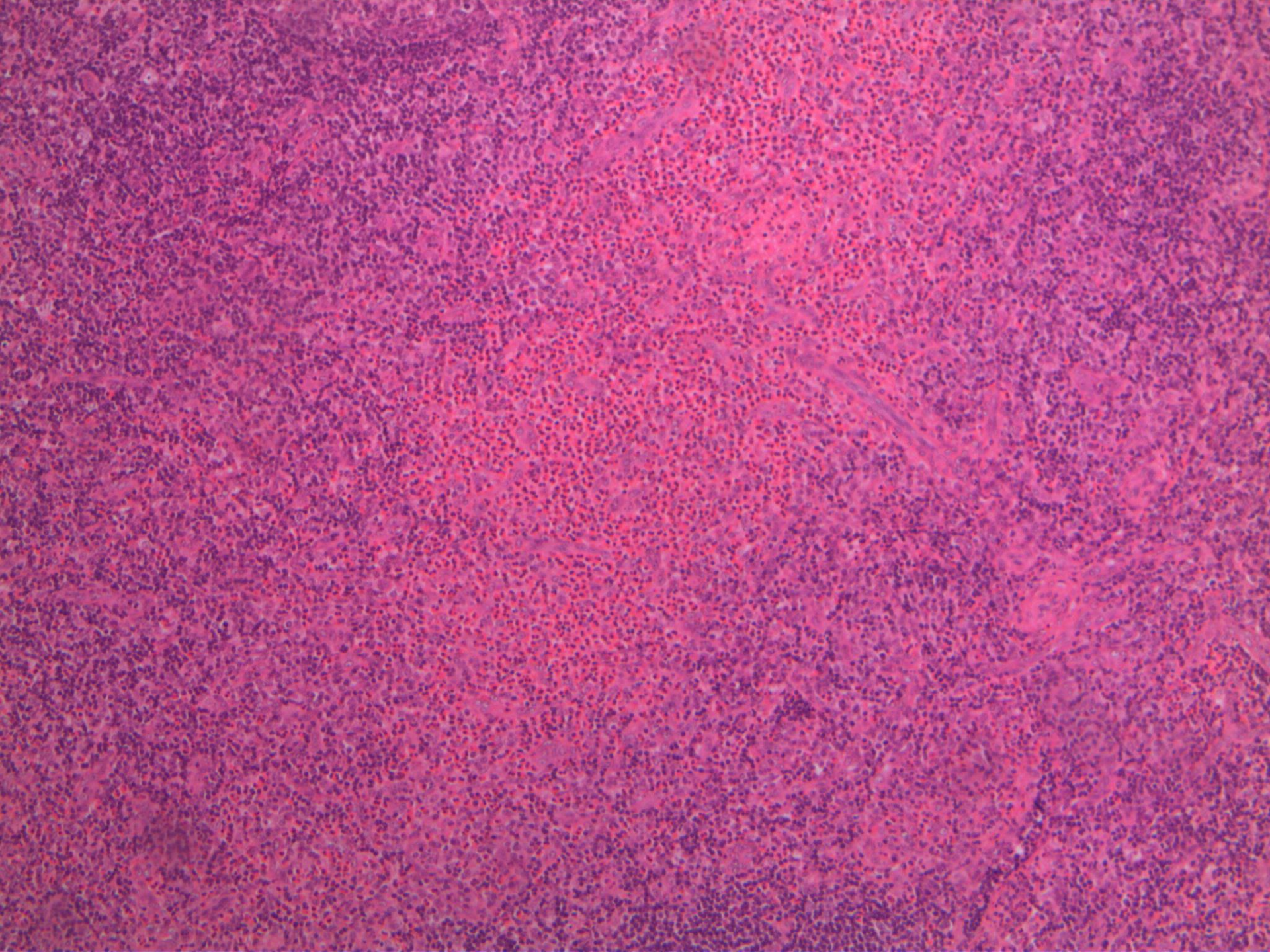

Case 17

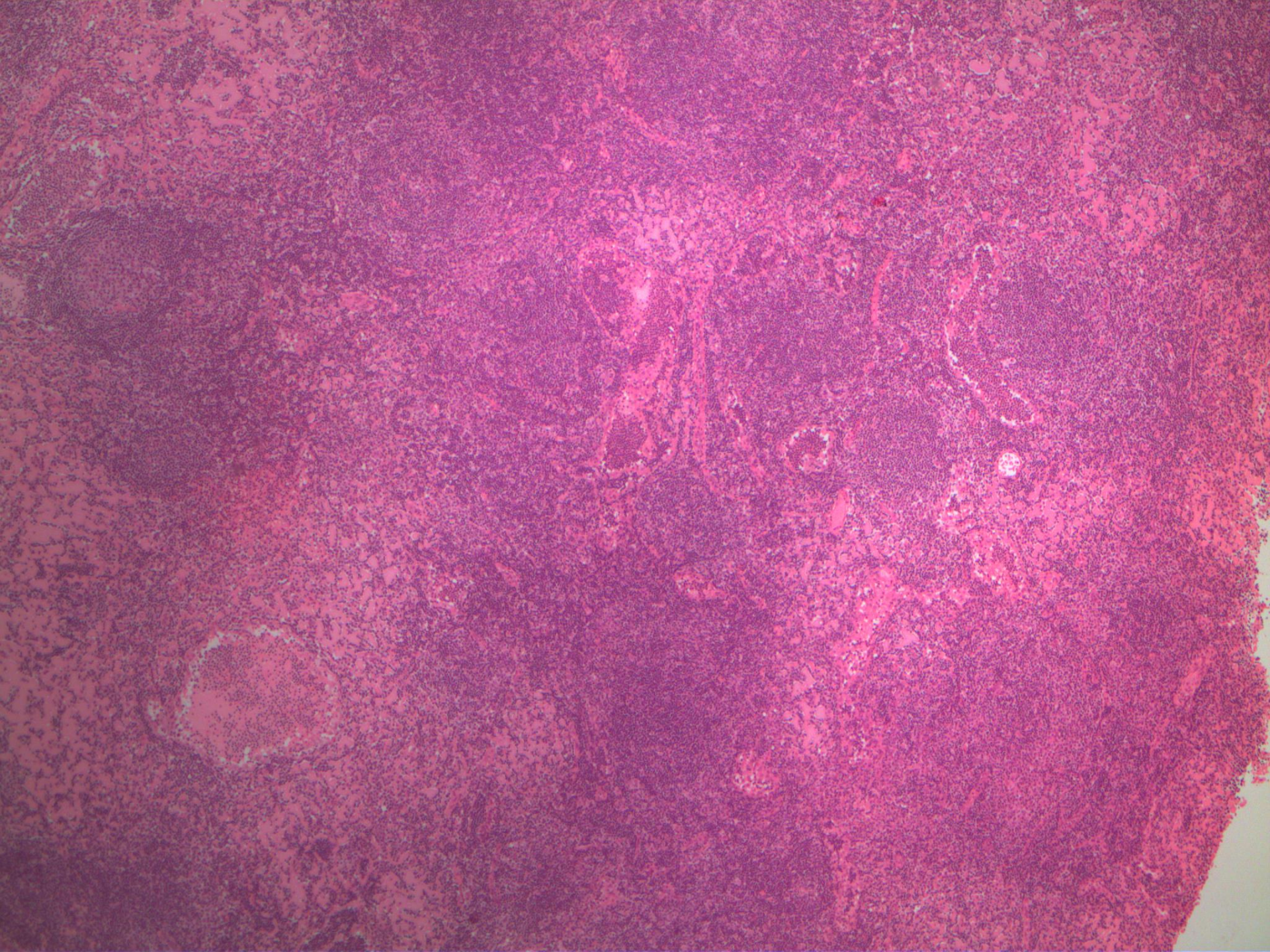

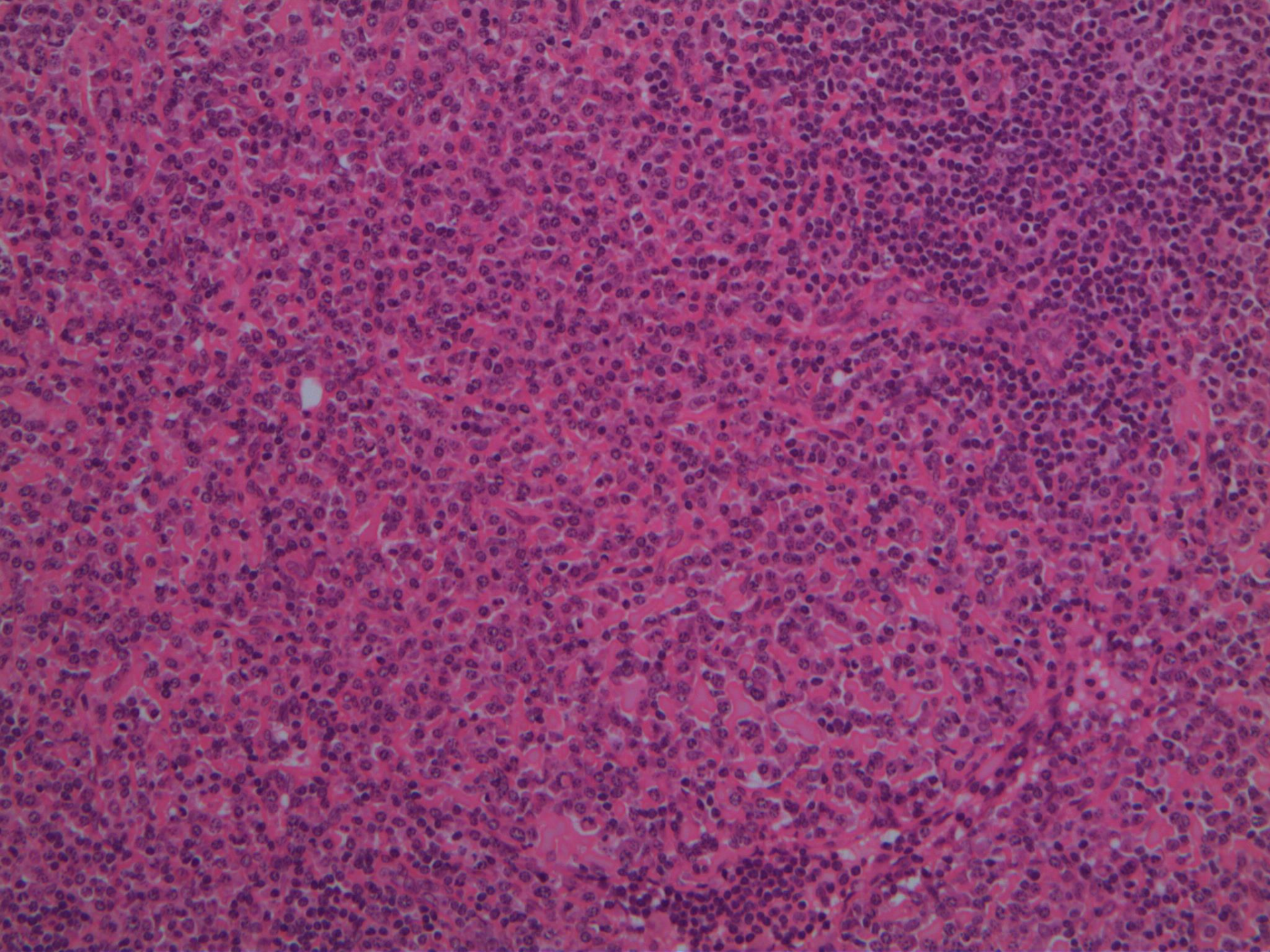

Case 19





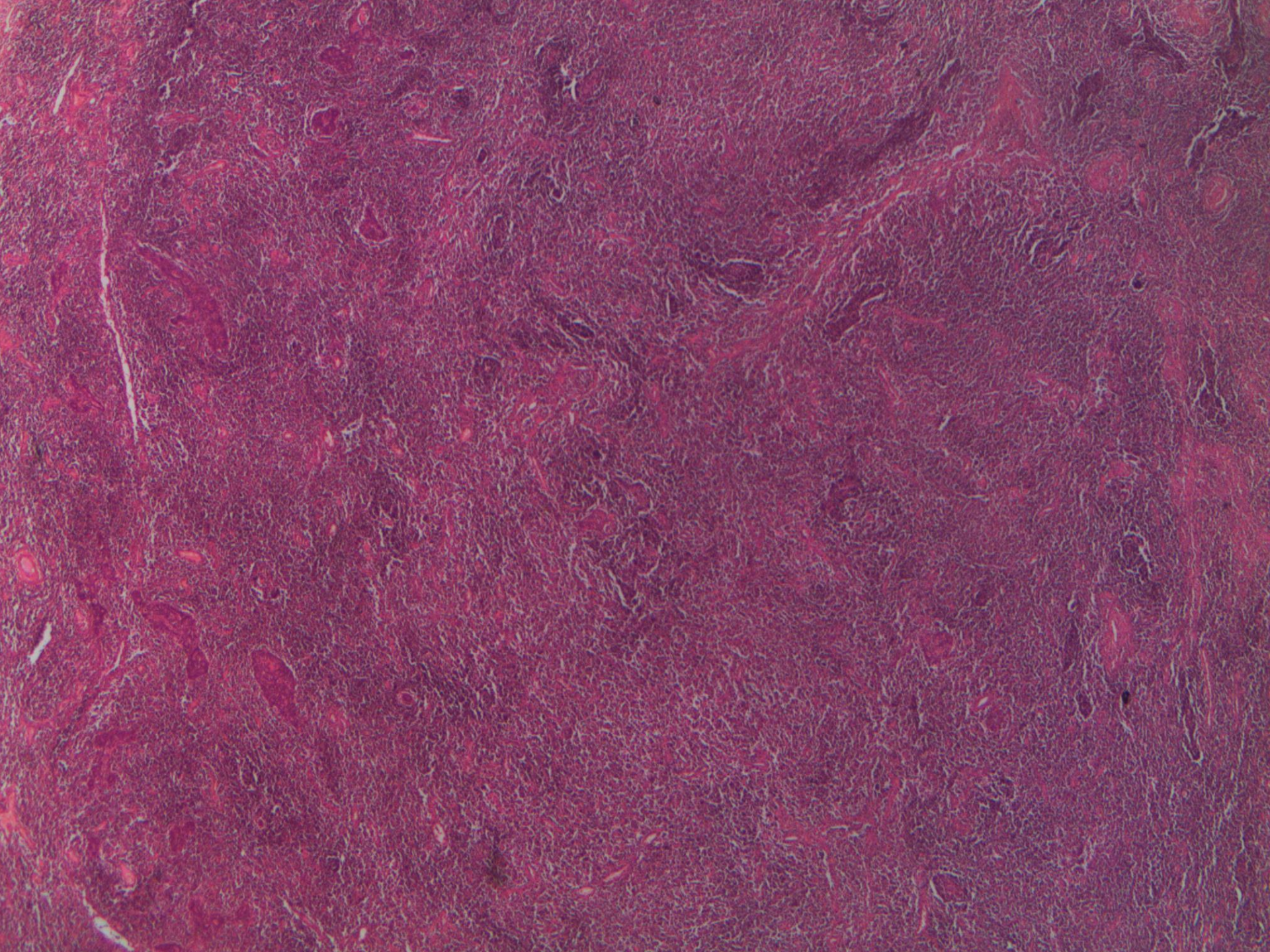

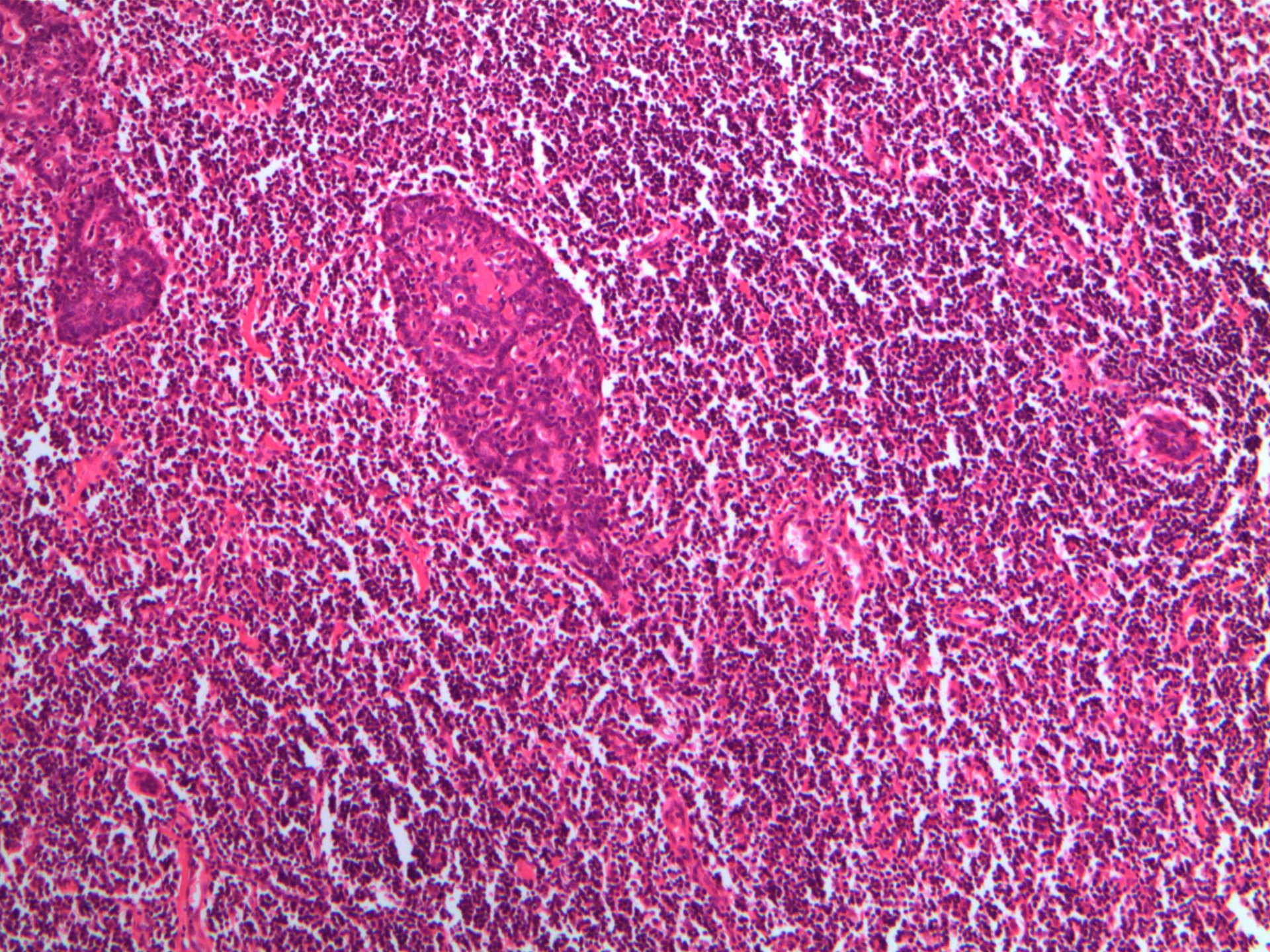

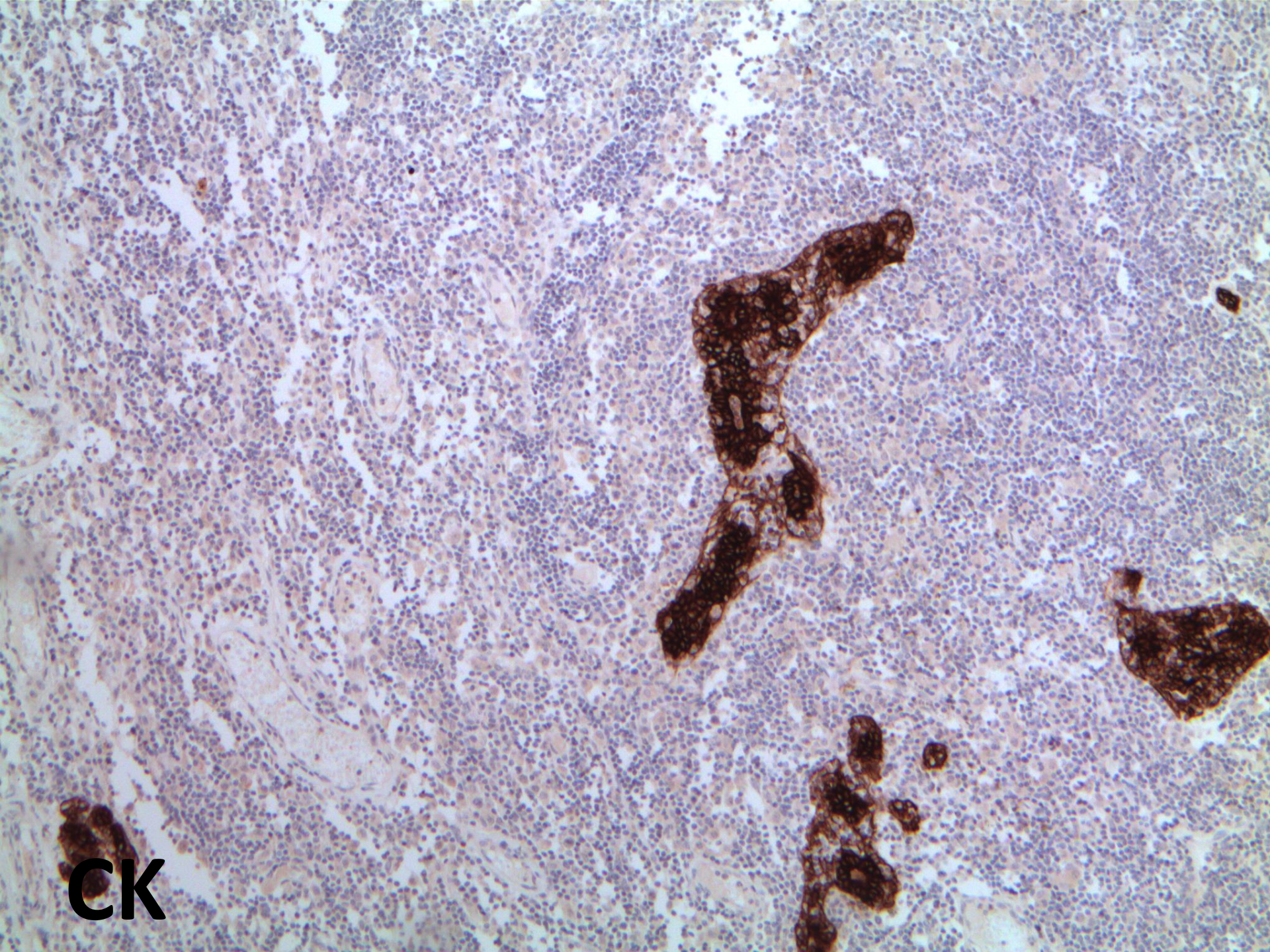

CK

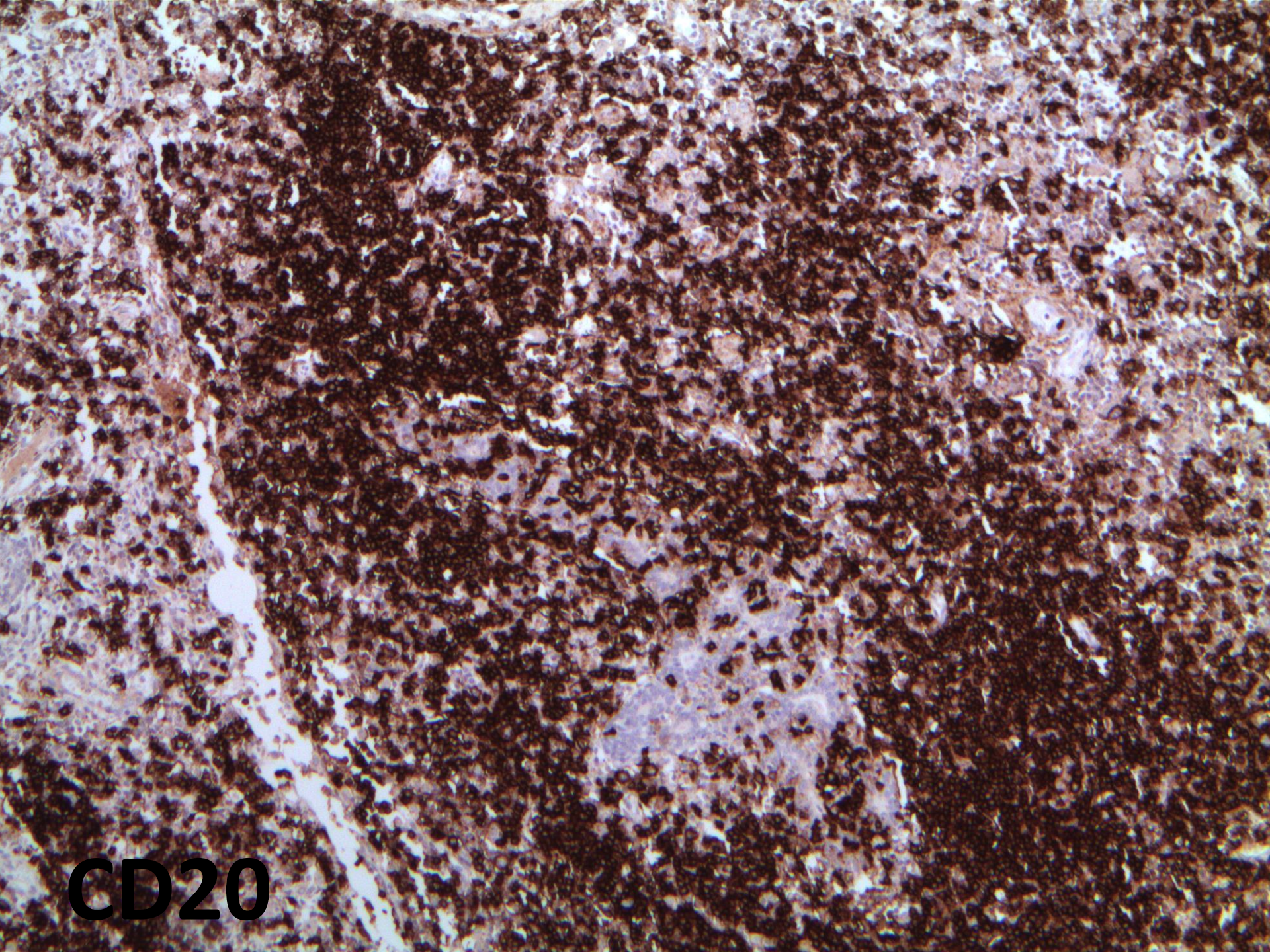

CD20

Case 41

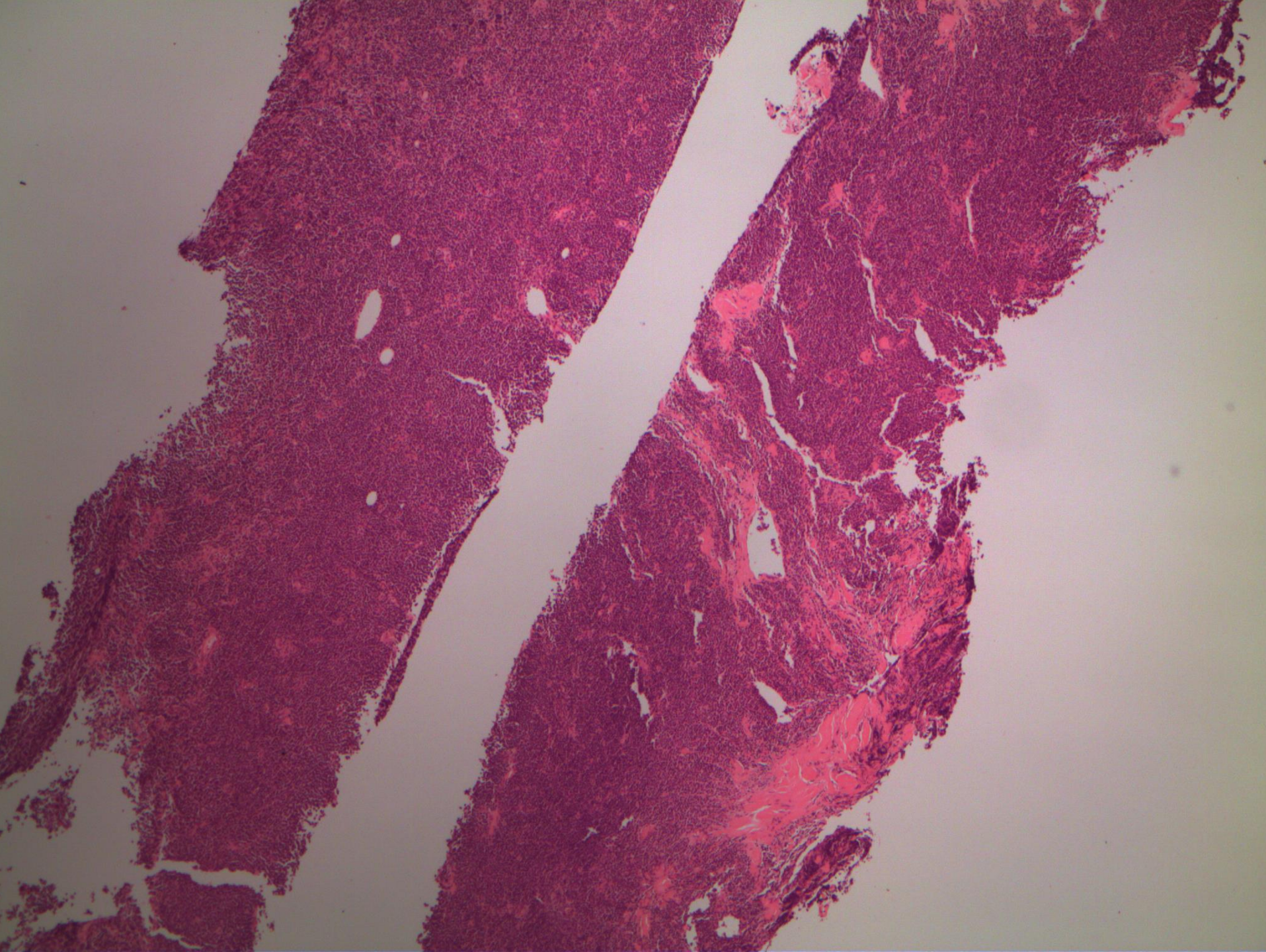

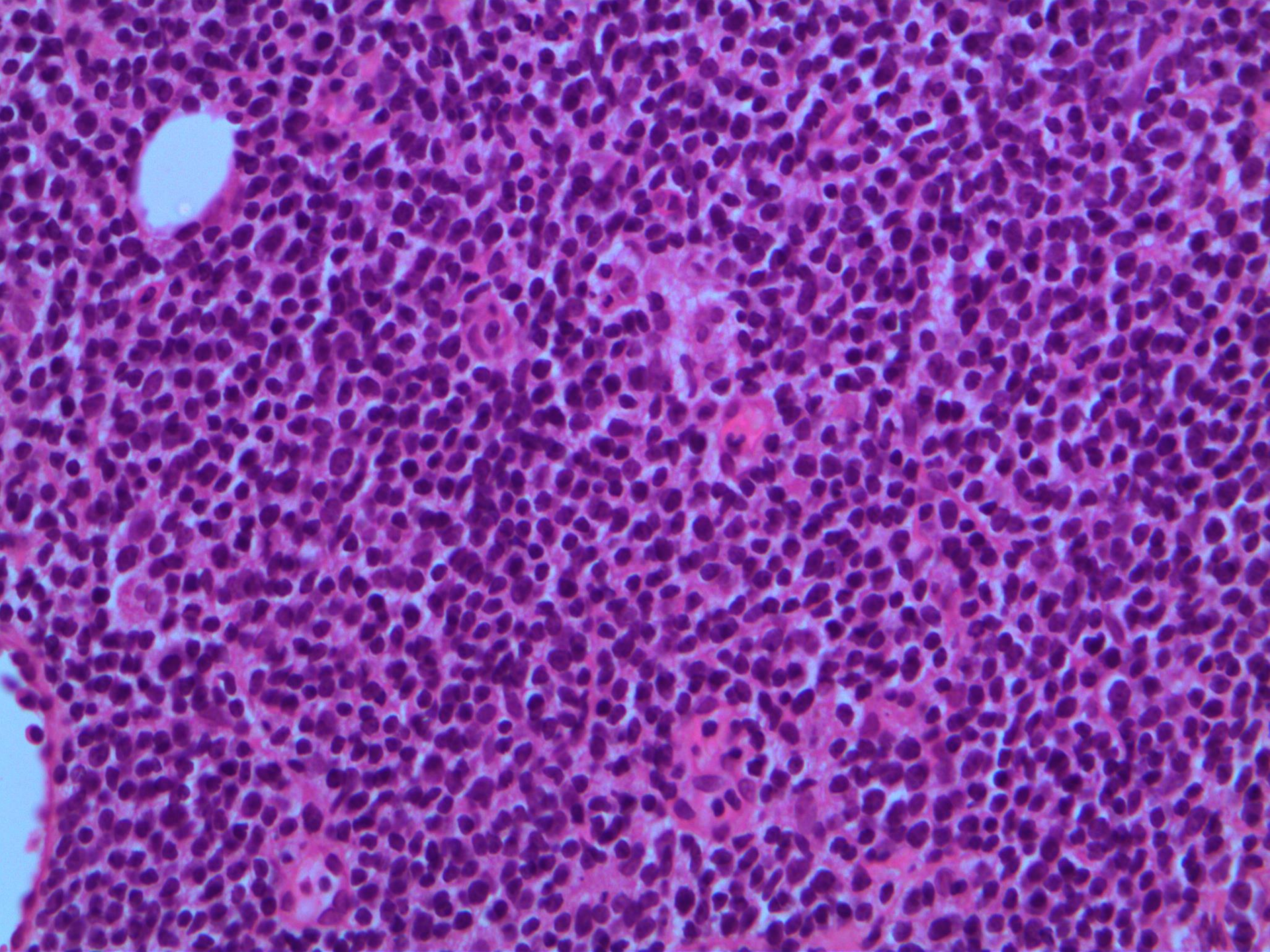

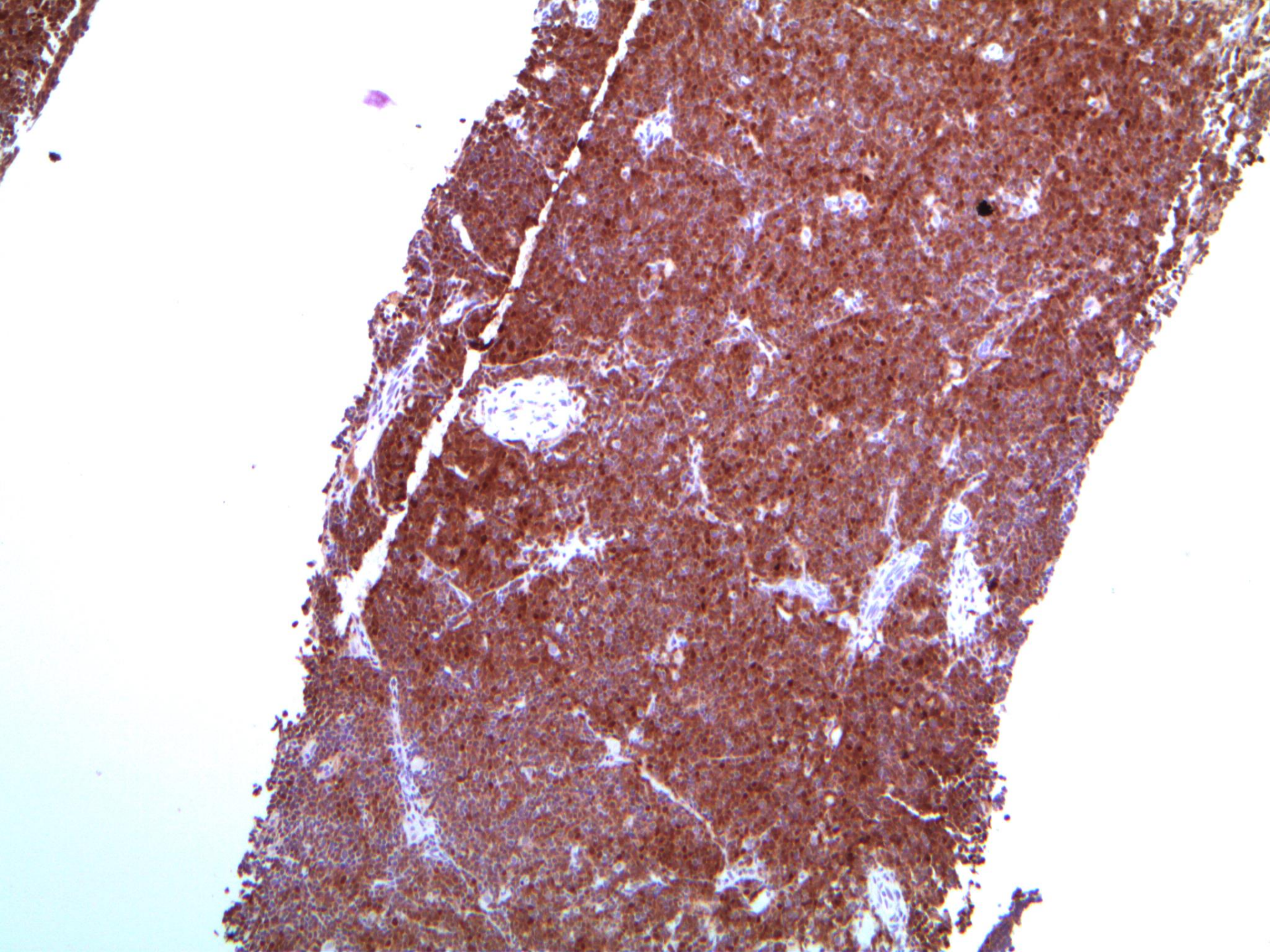

Case 202

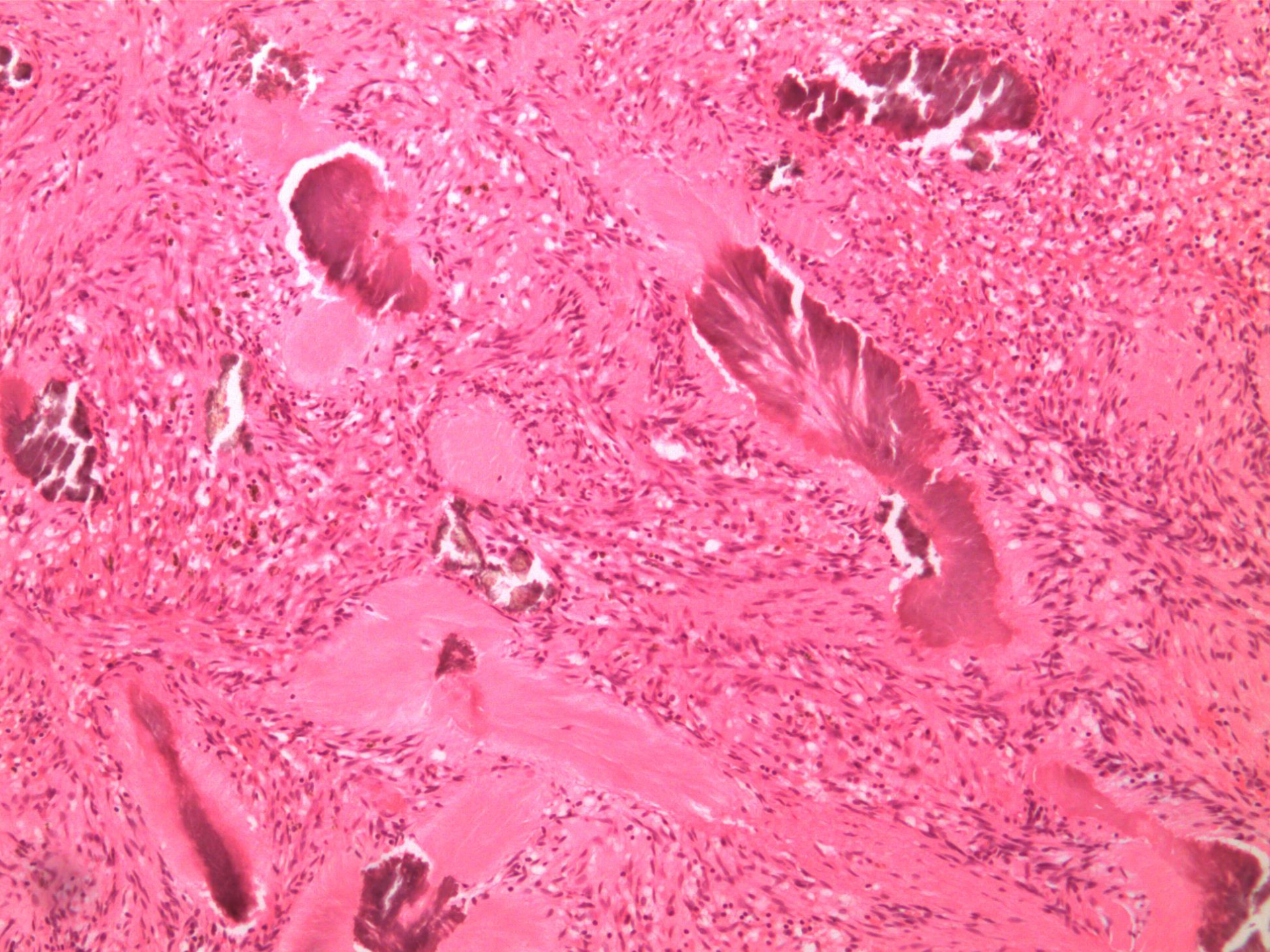

Case 12

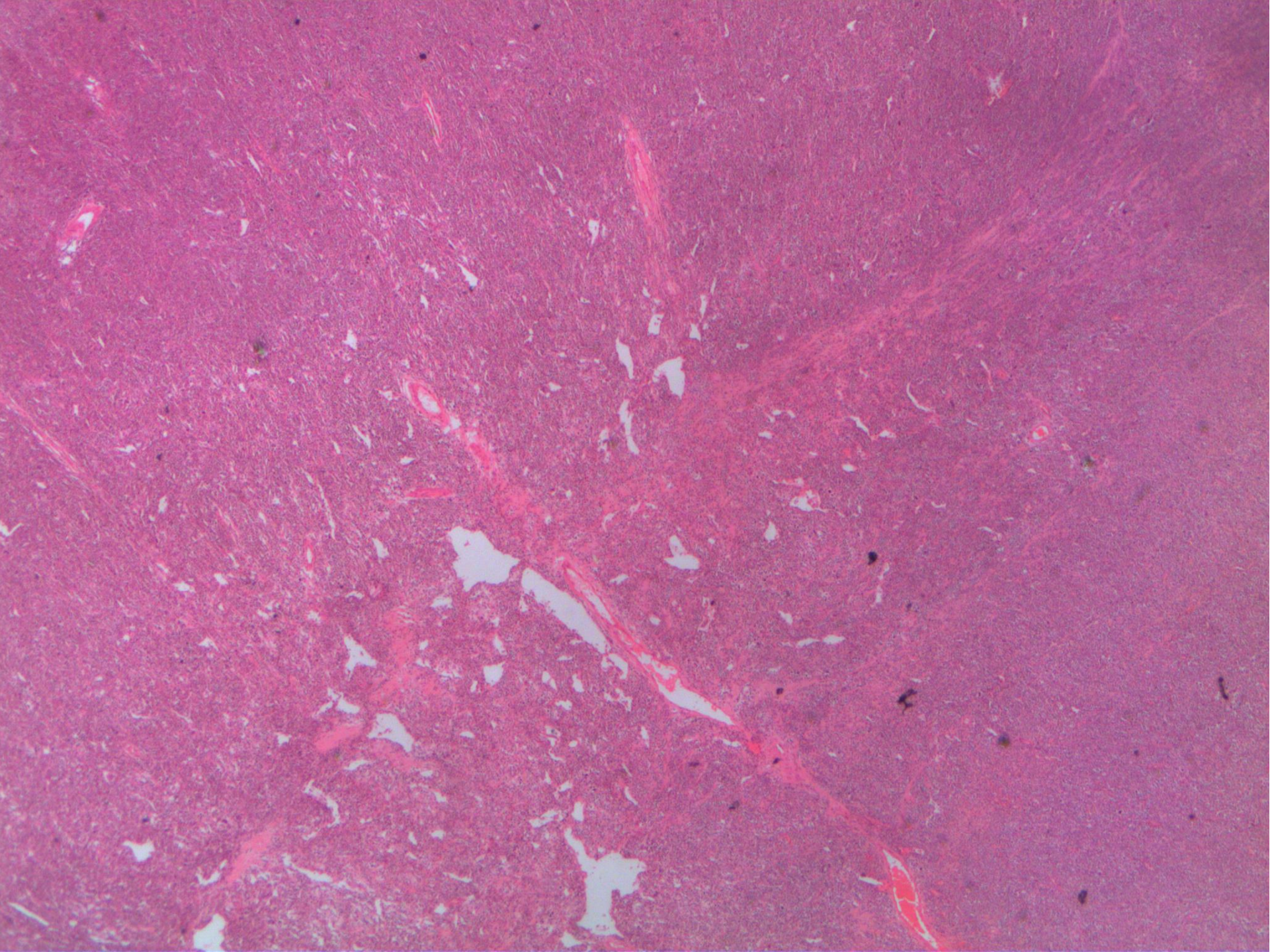

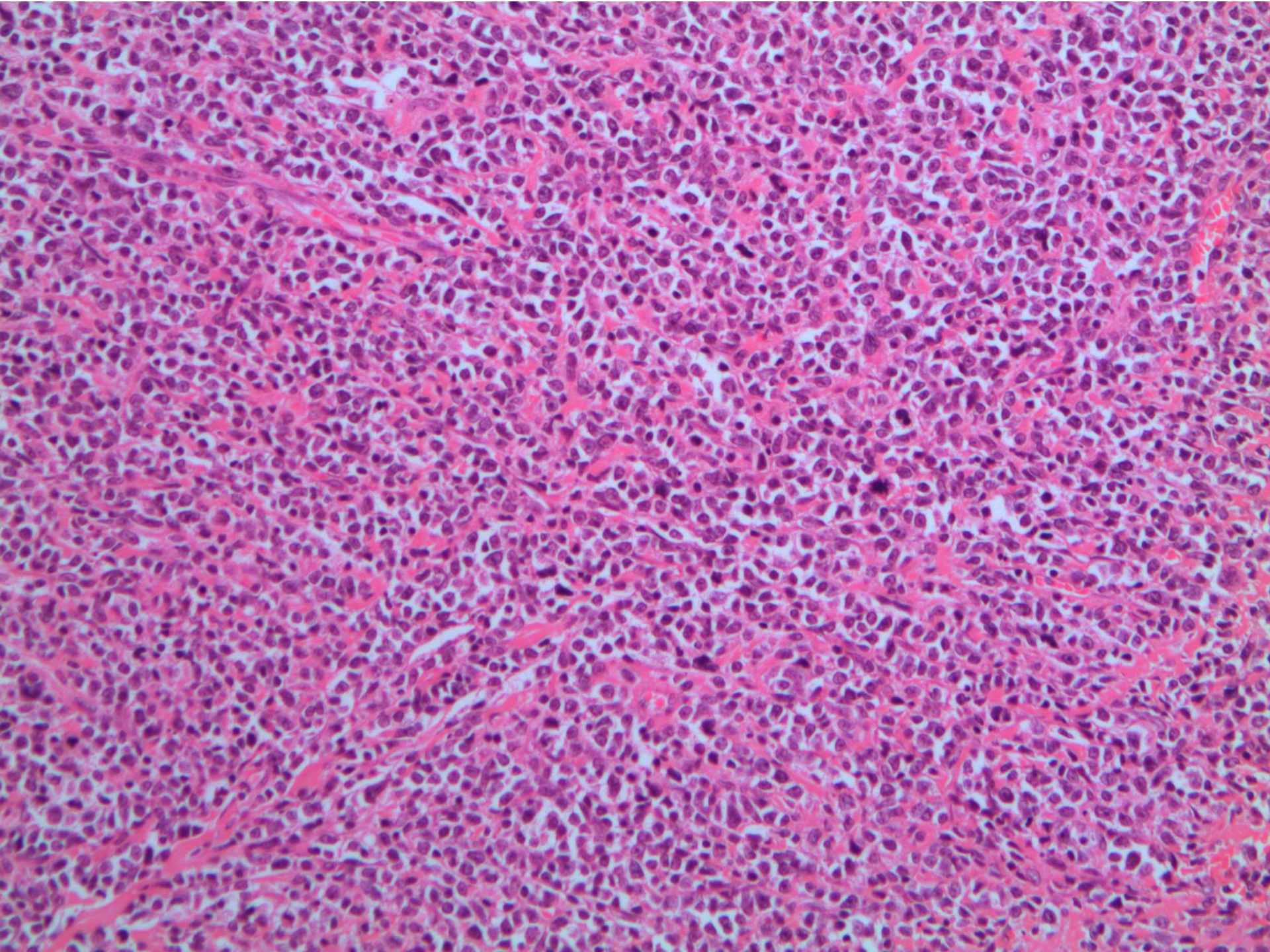

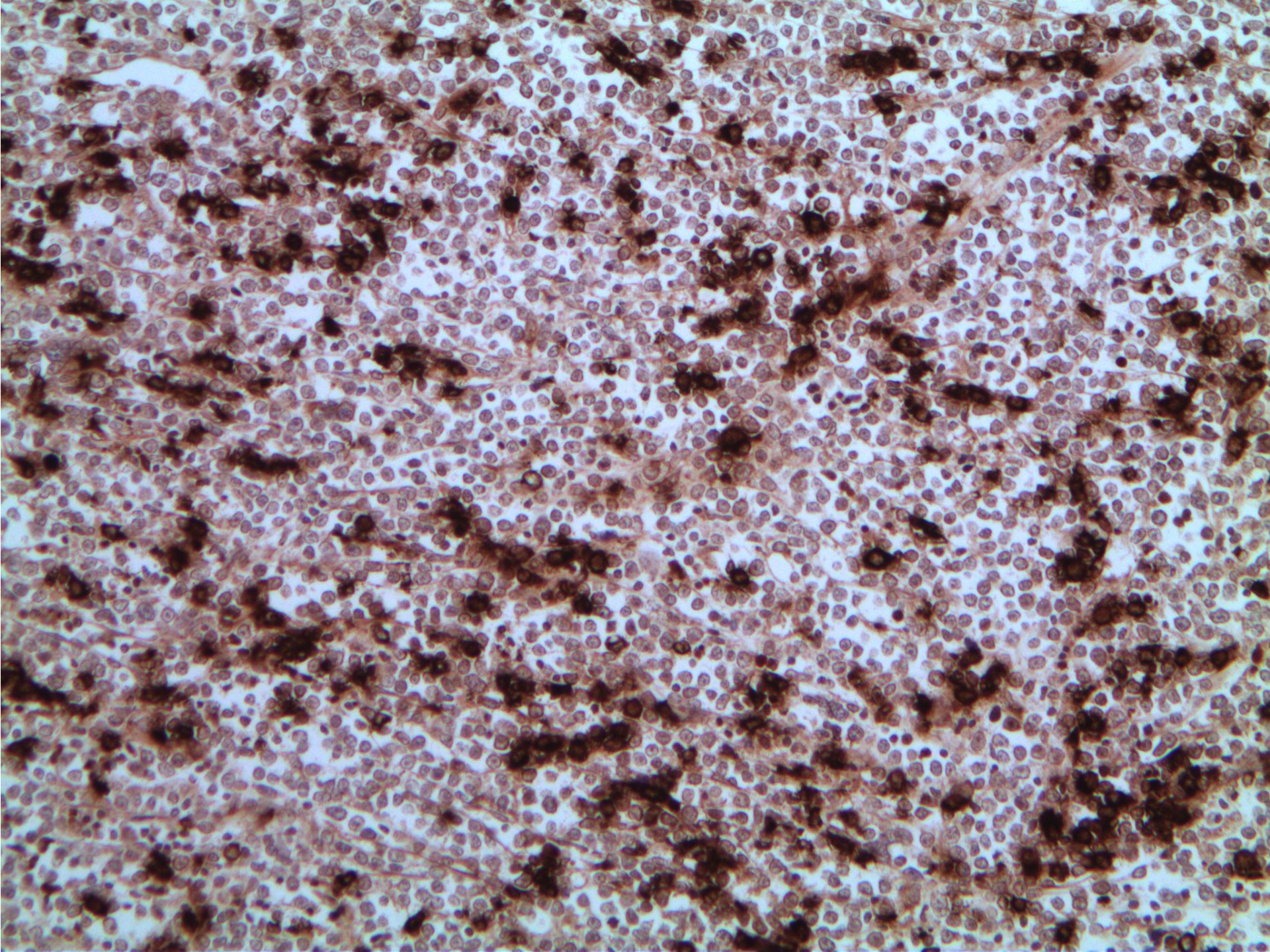

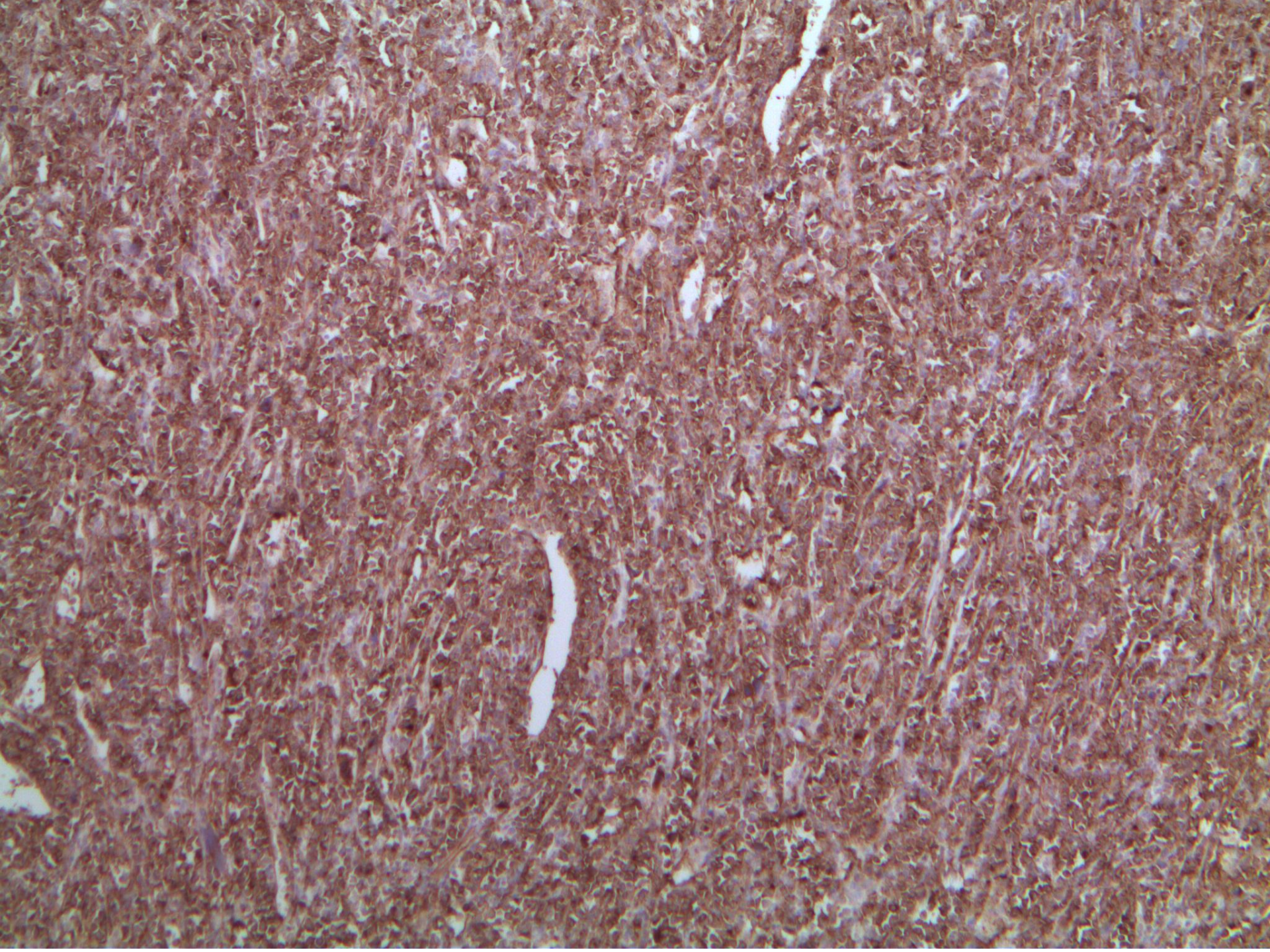

Case 22

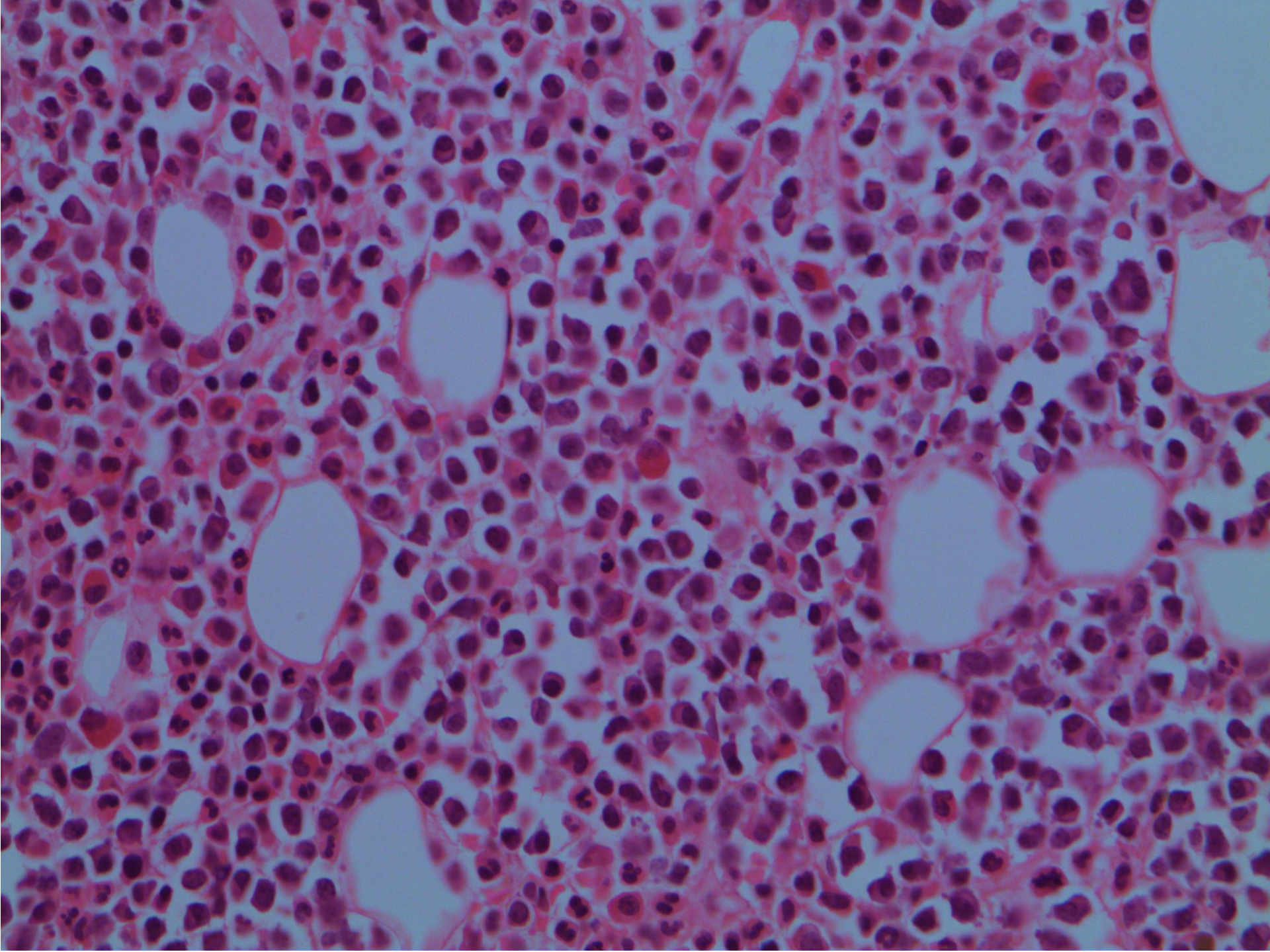

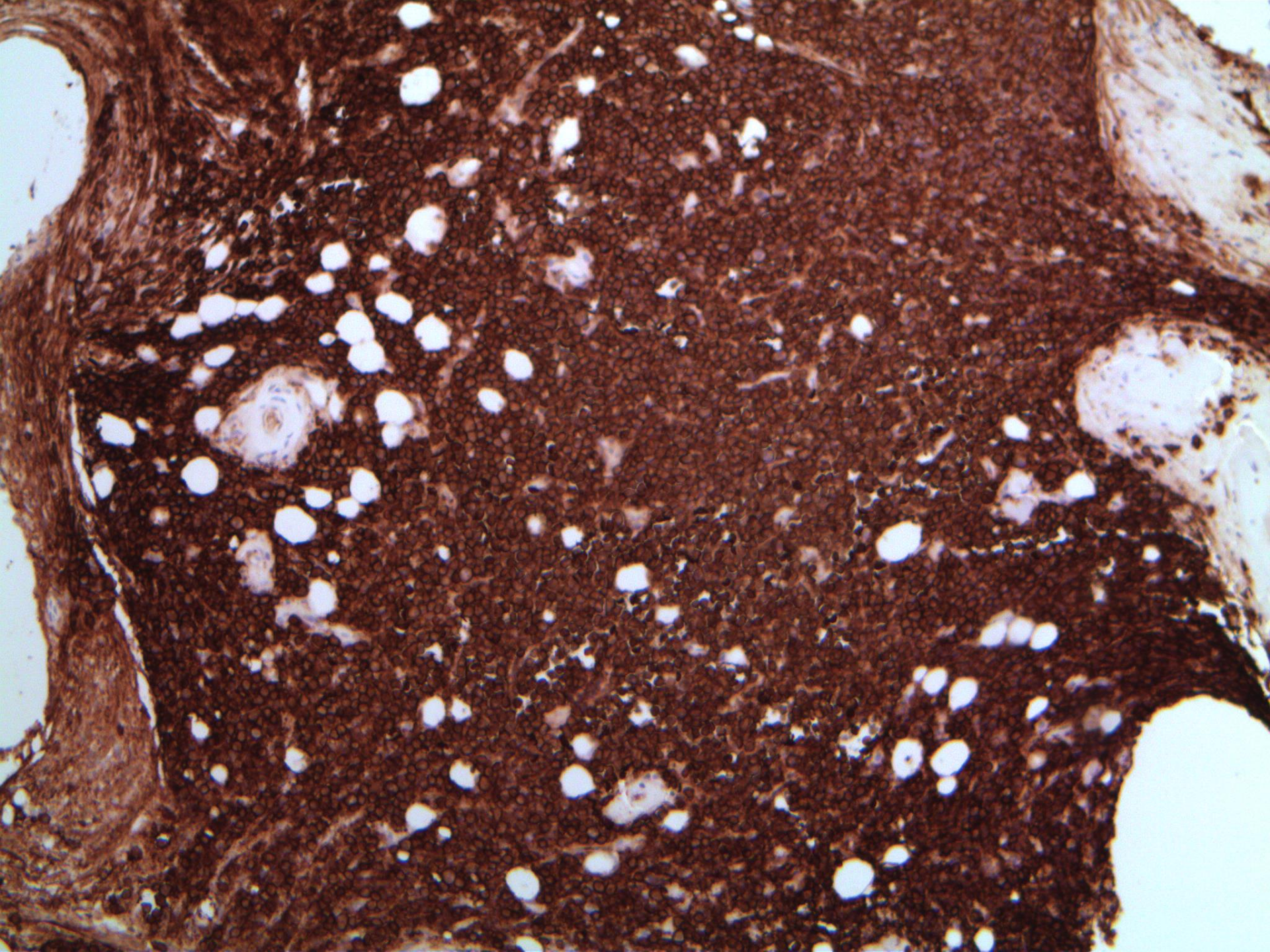

Case 4



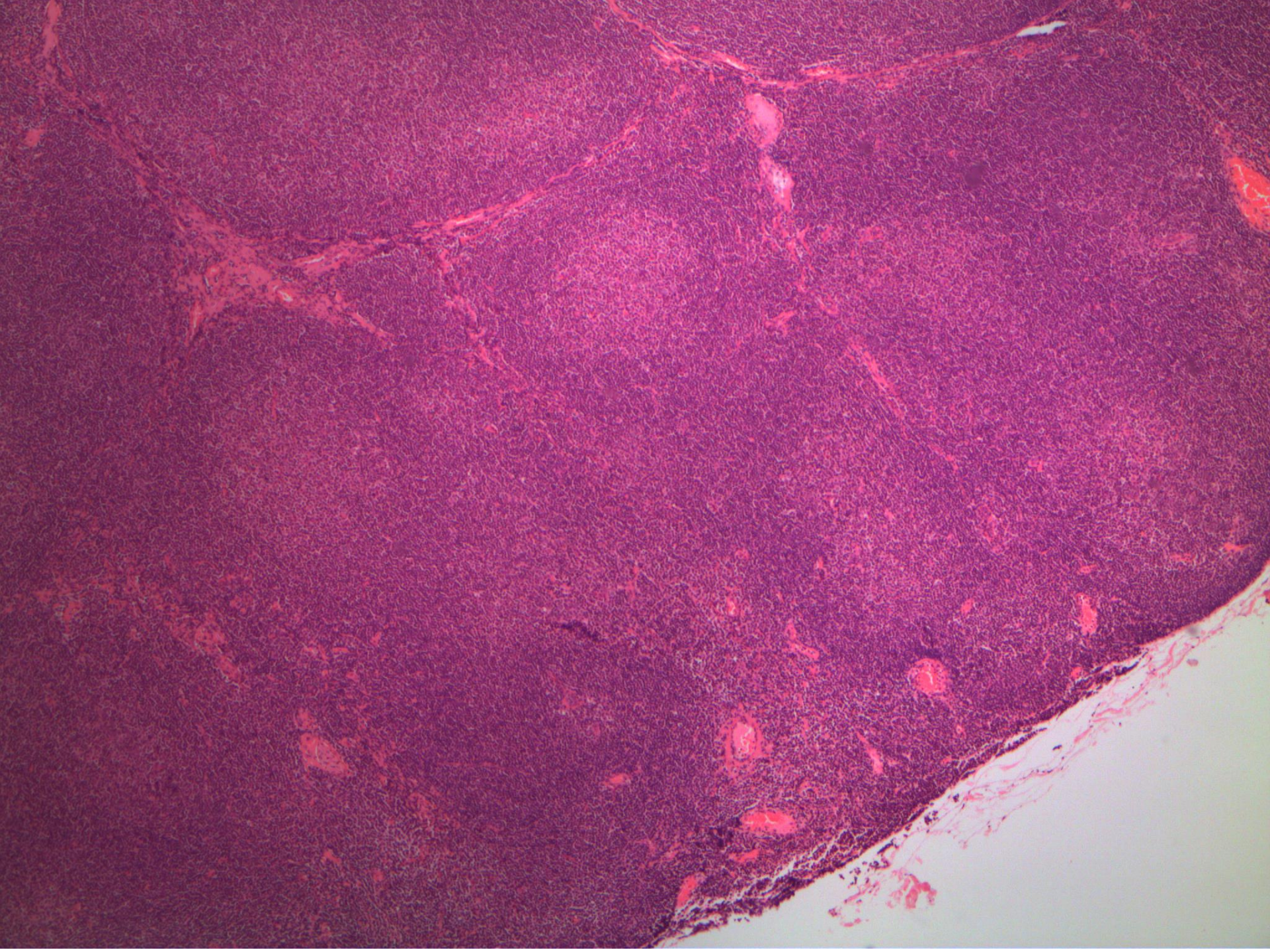

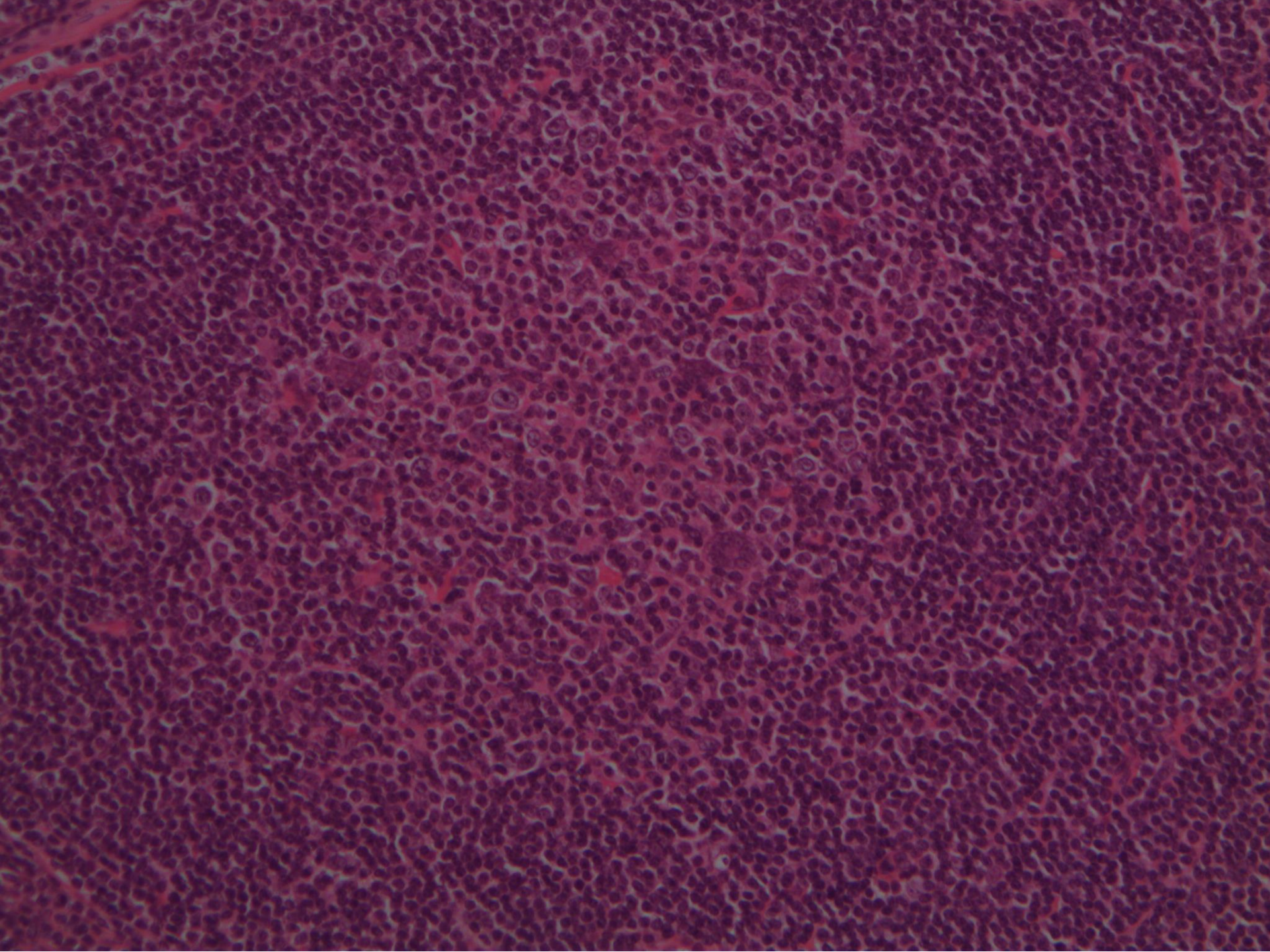

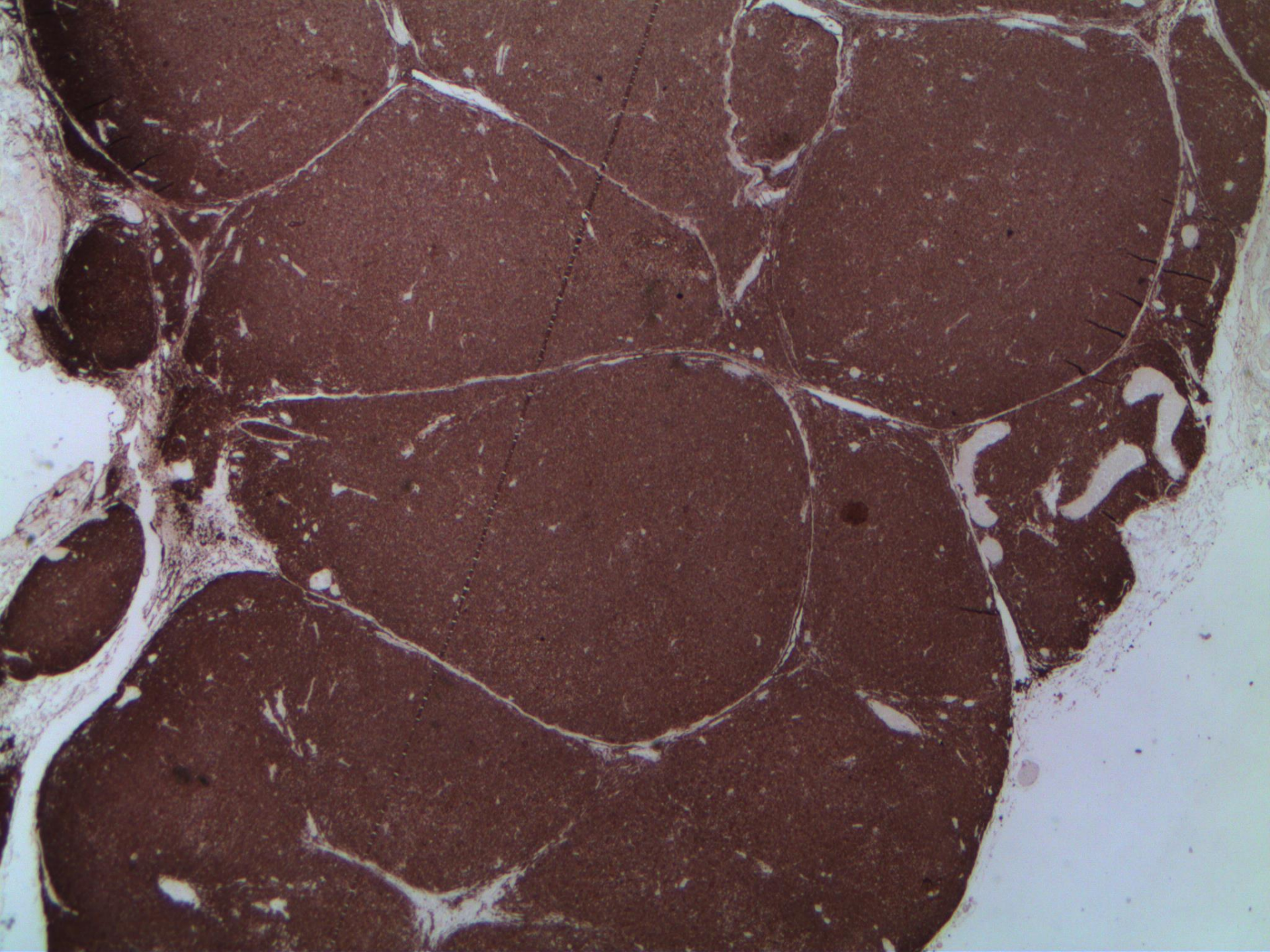

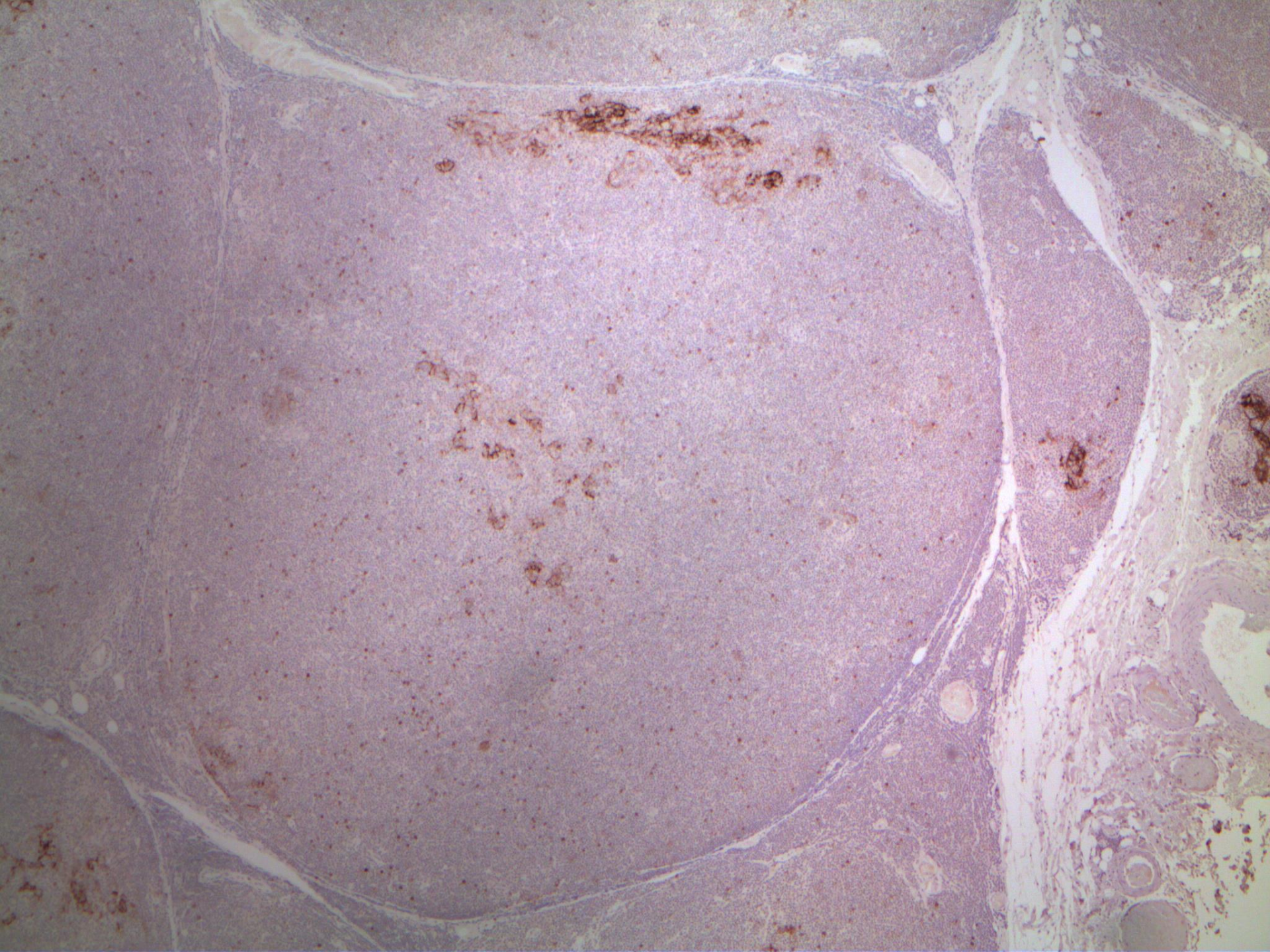

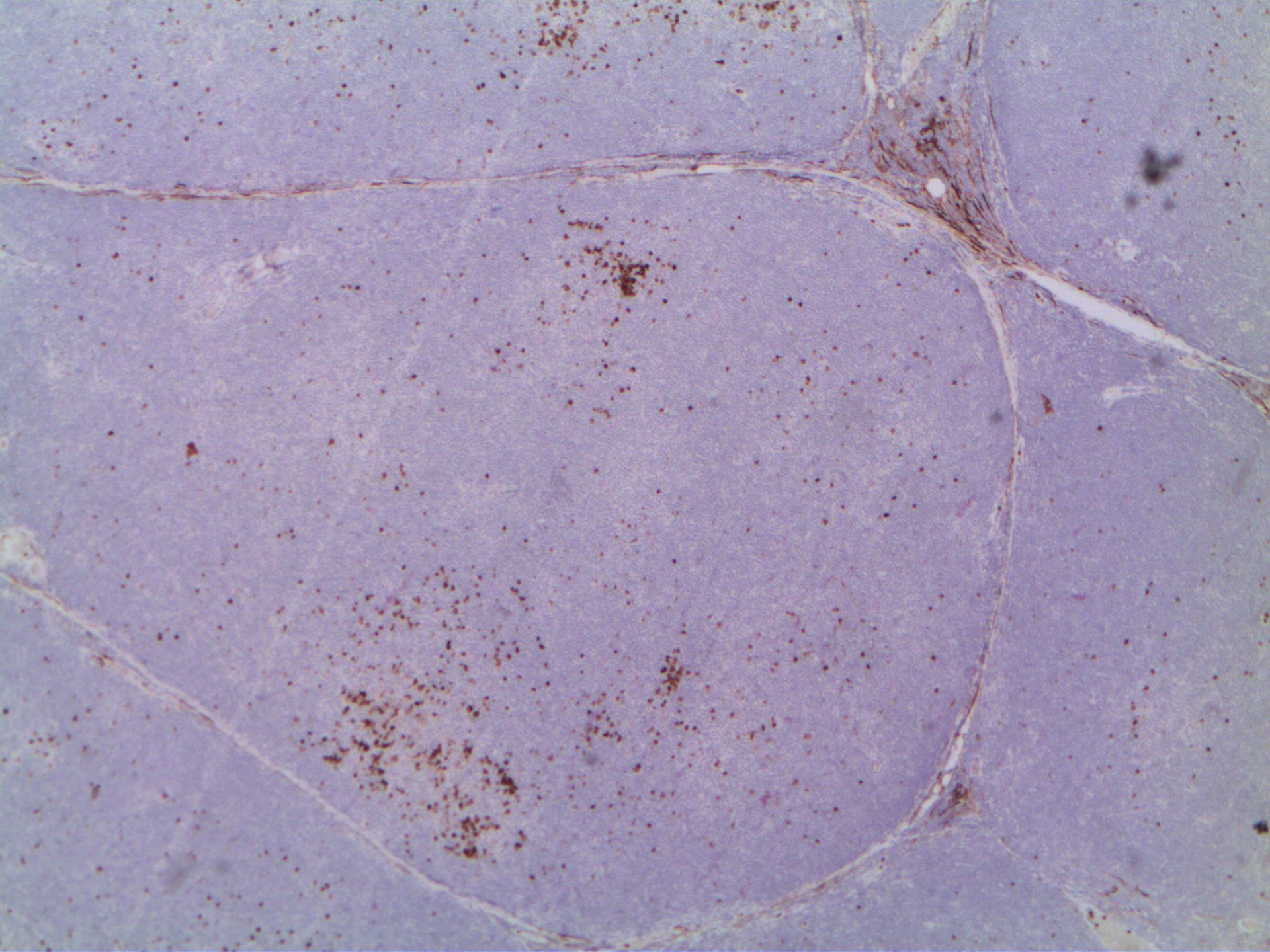

Case 16

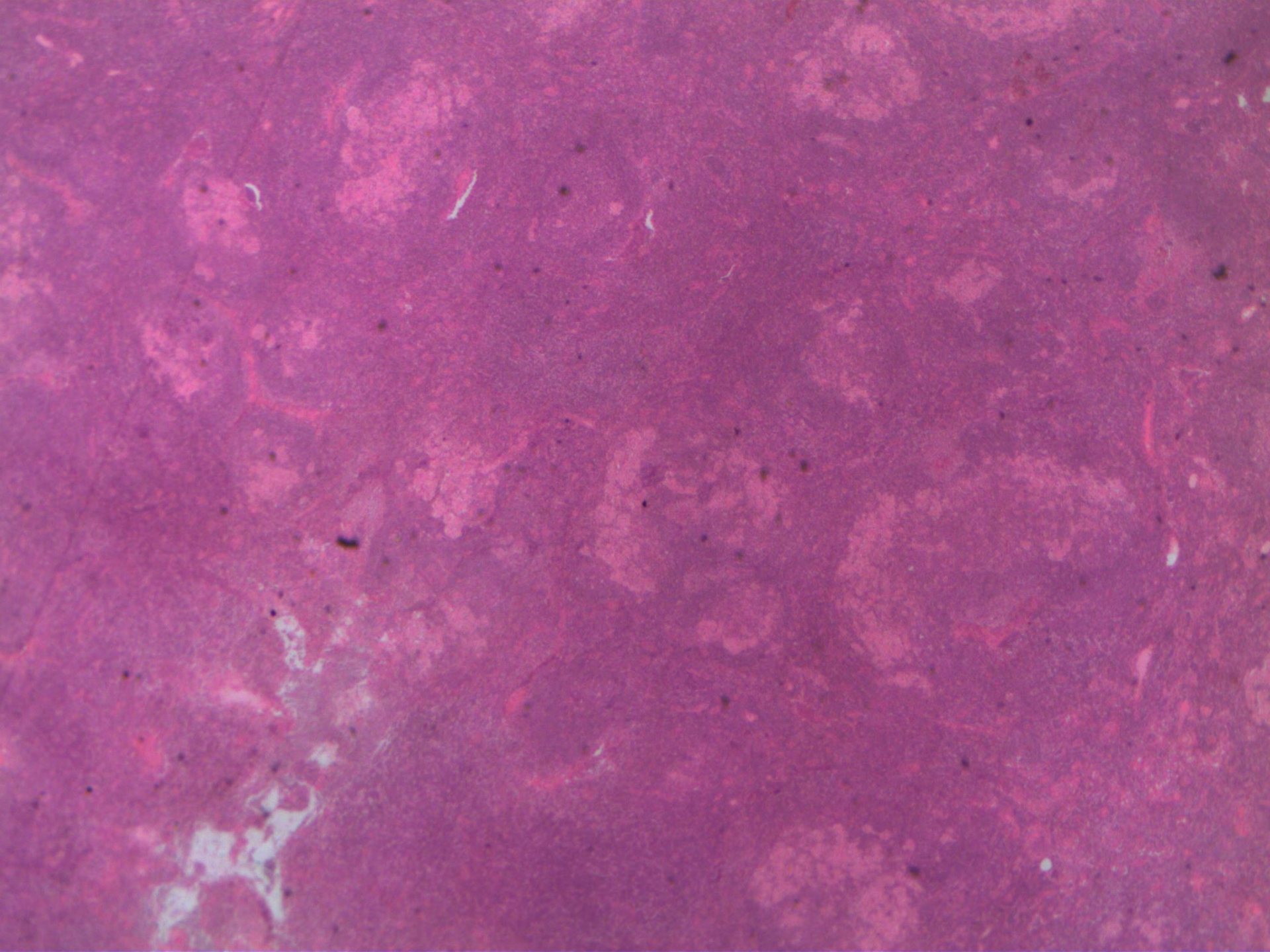

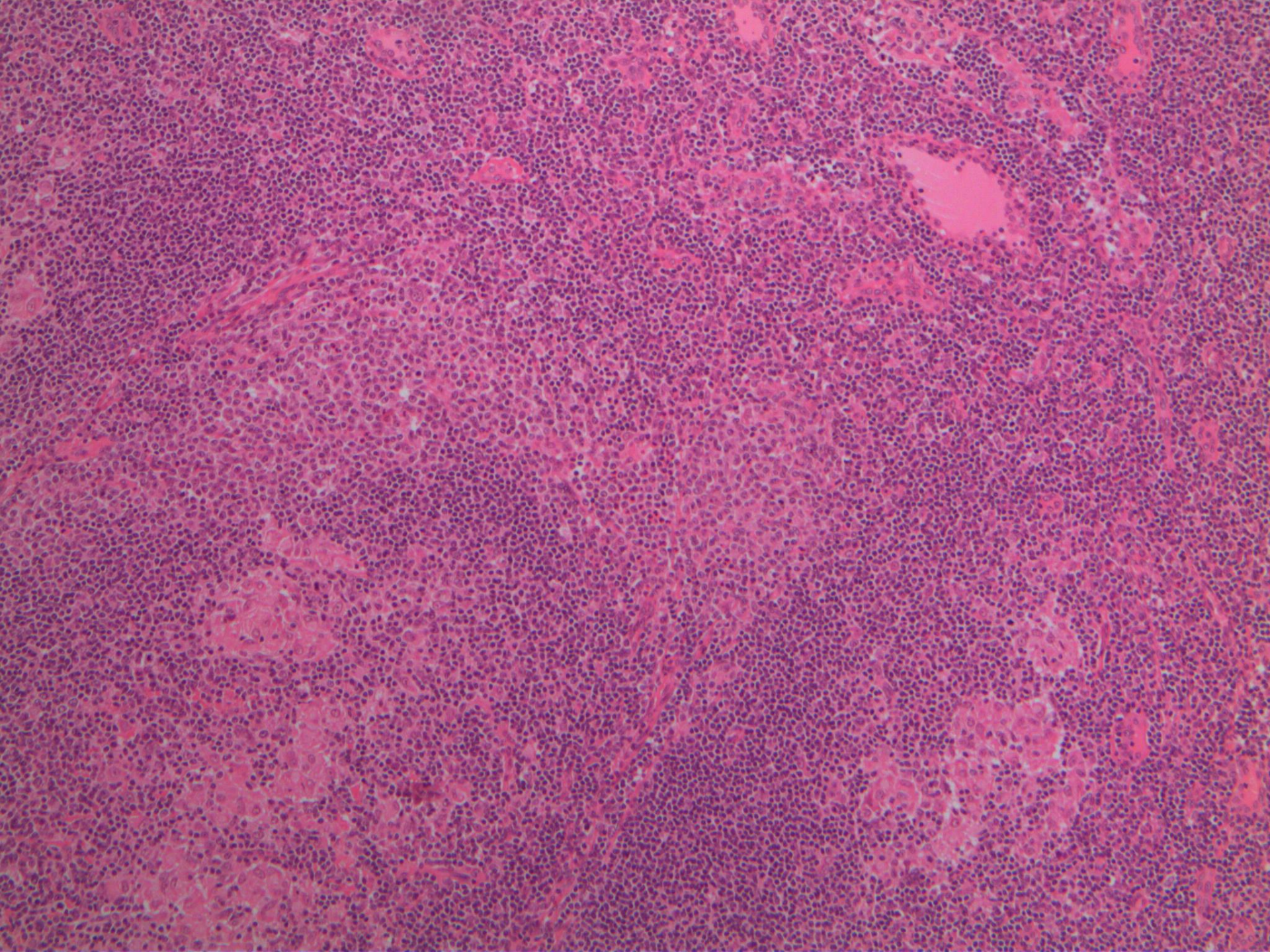

Case 102

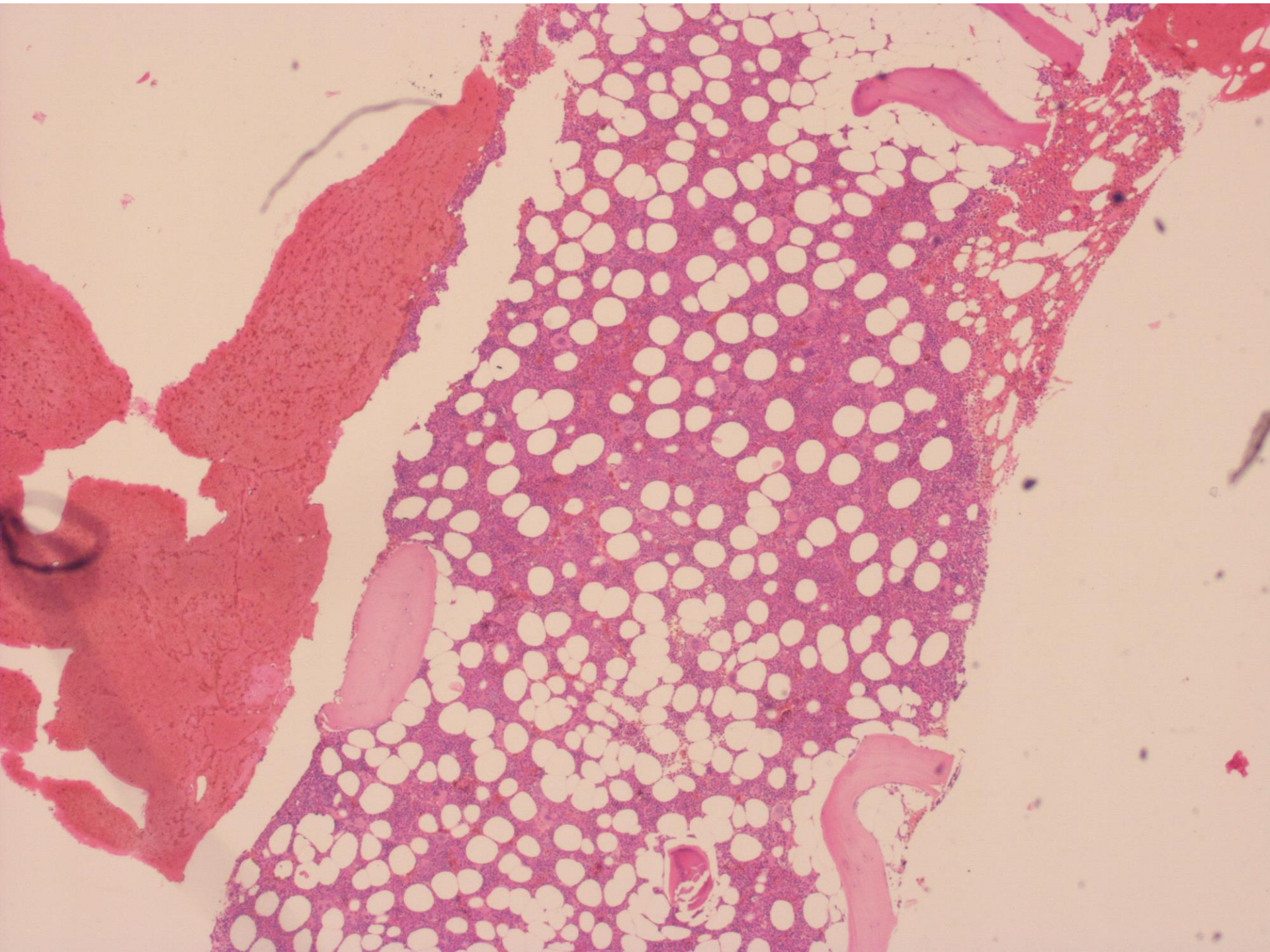

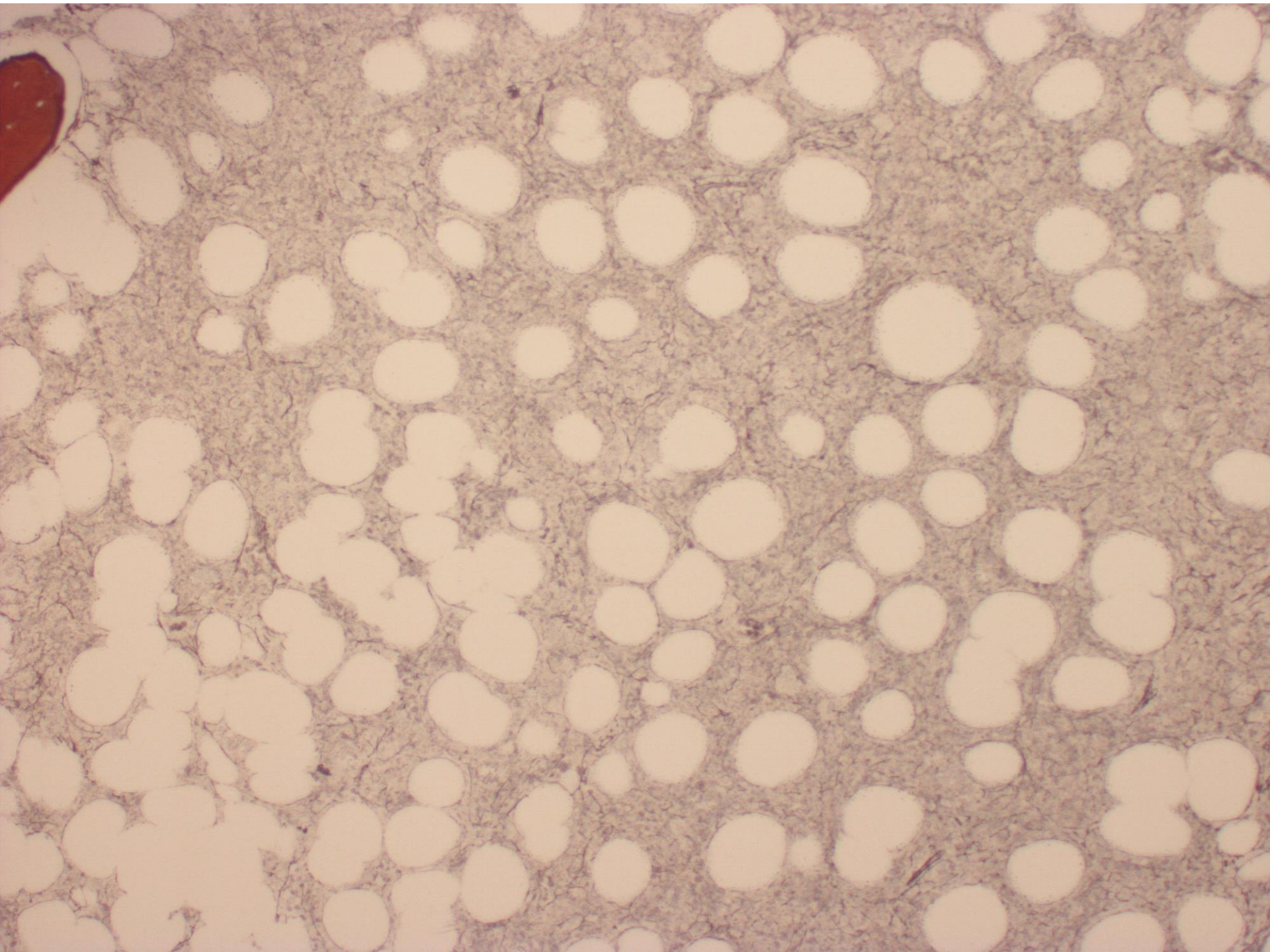

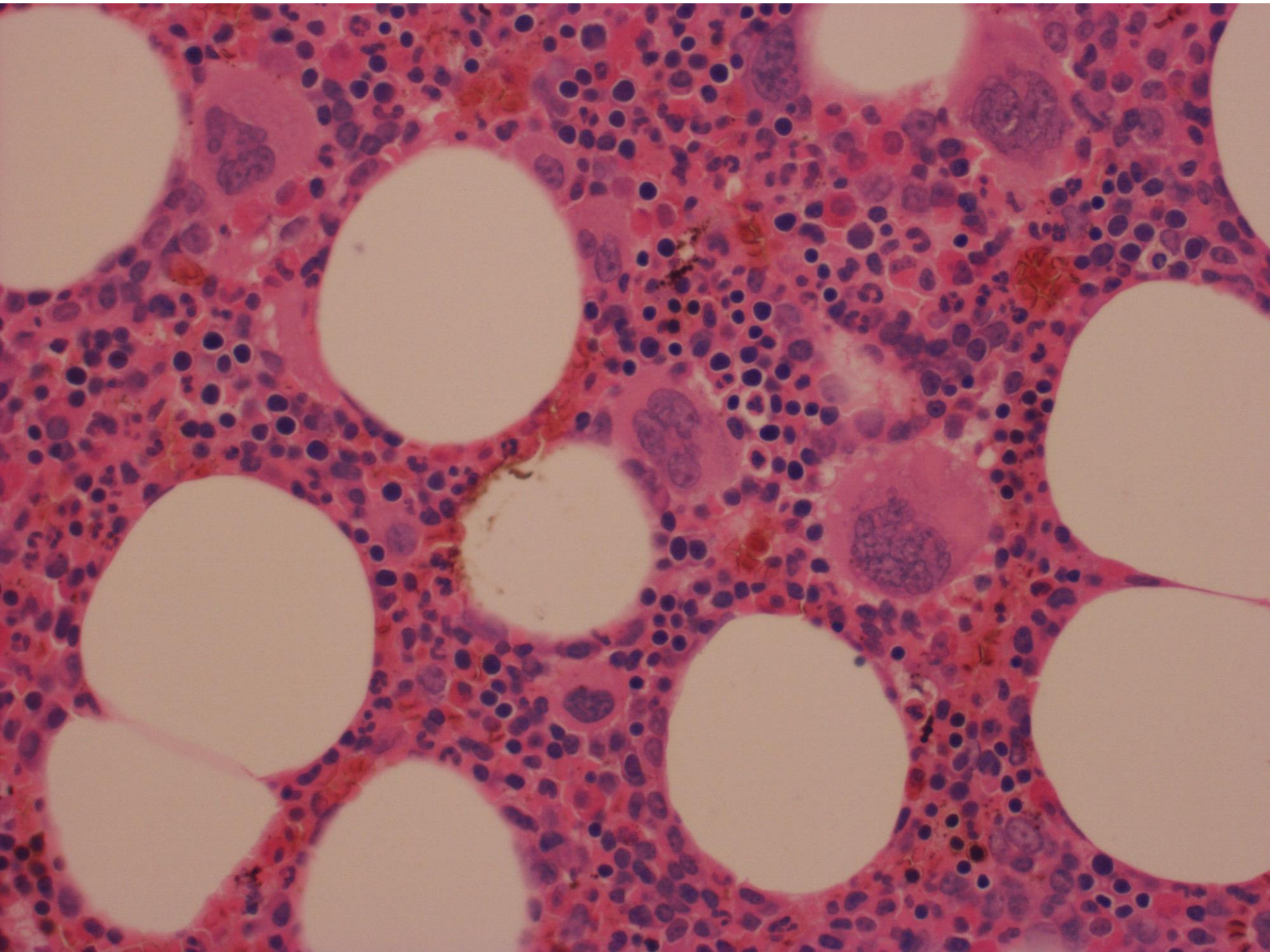

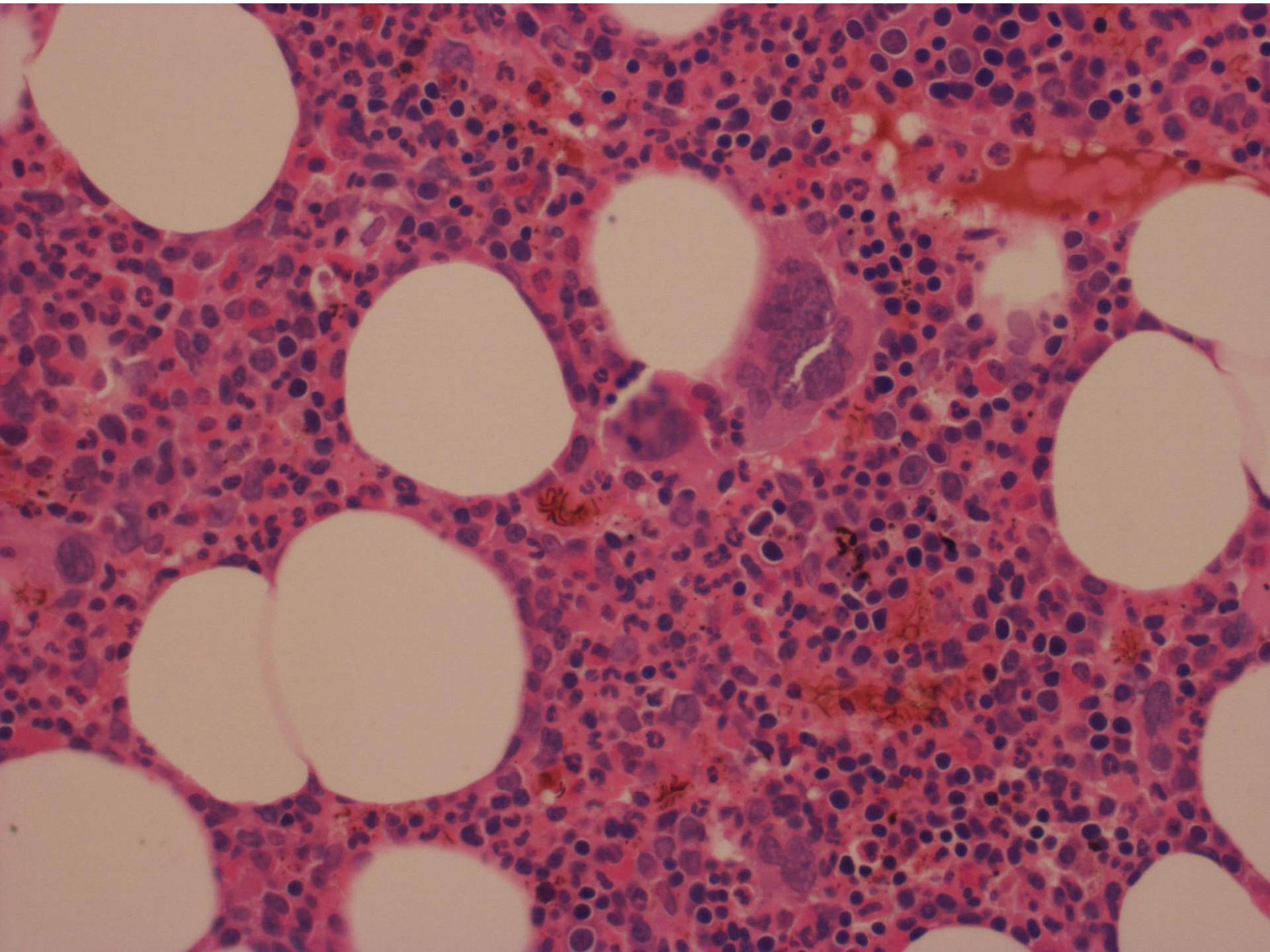

Case 103



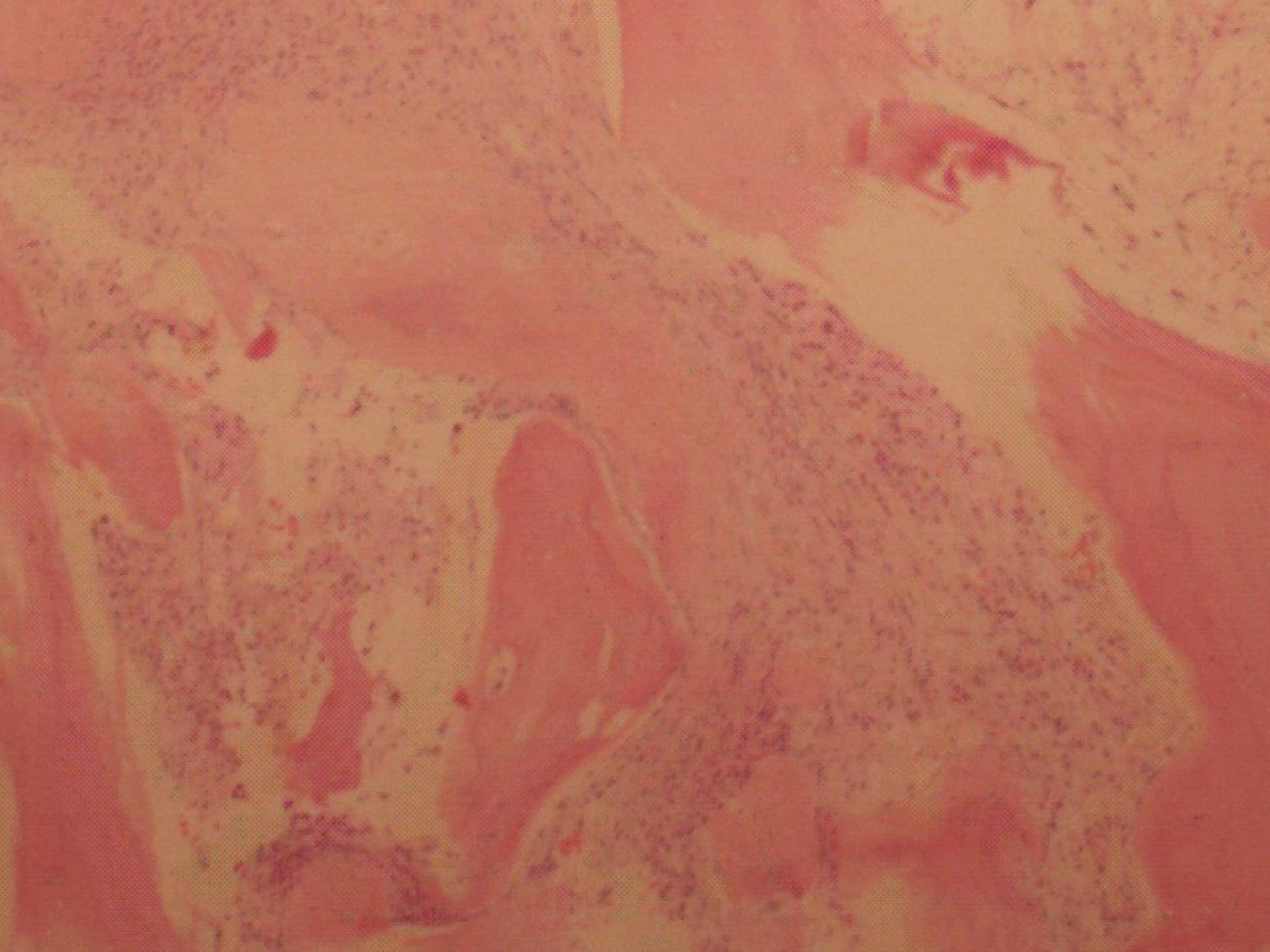

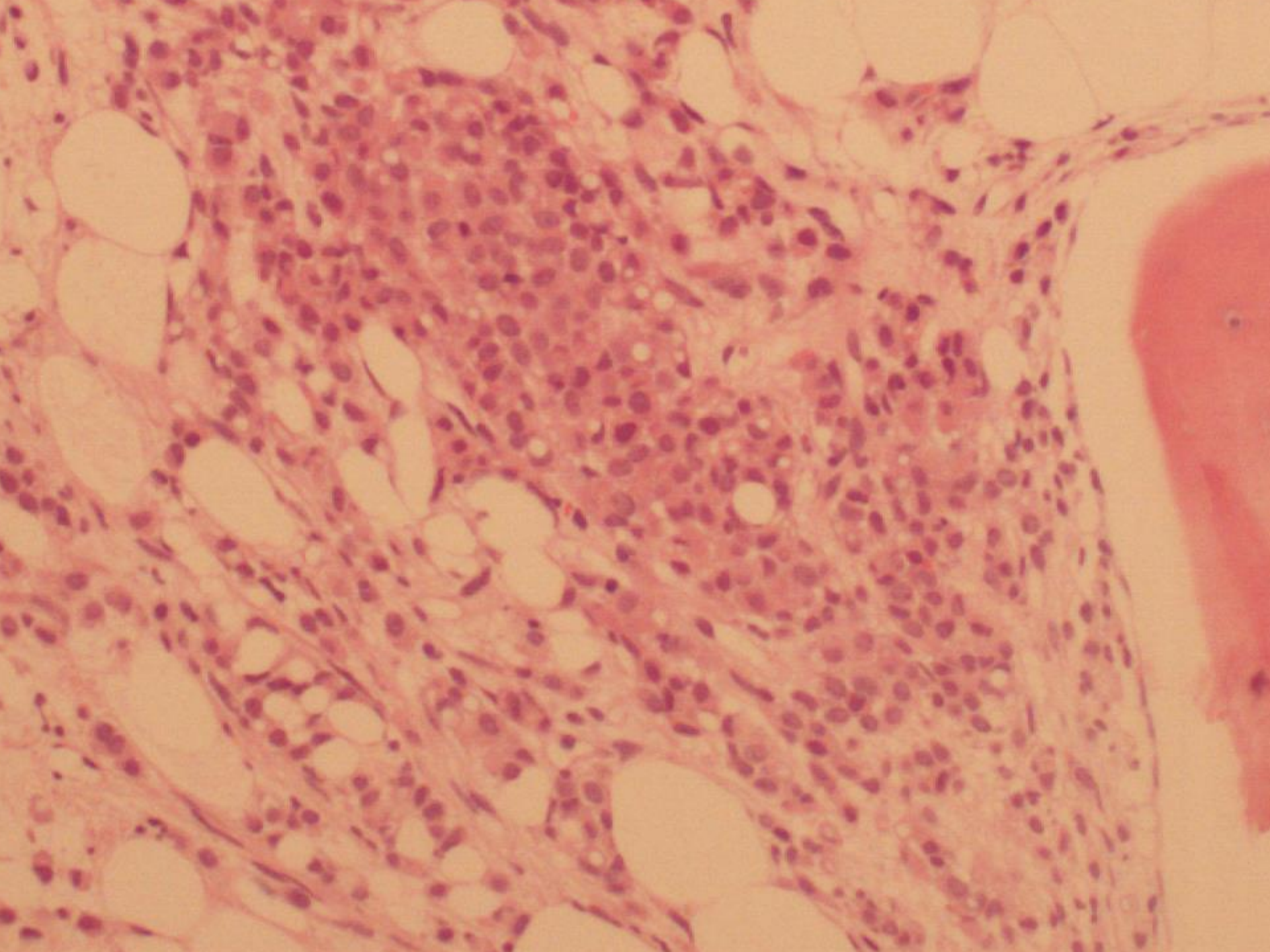

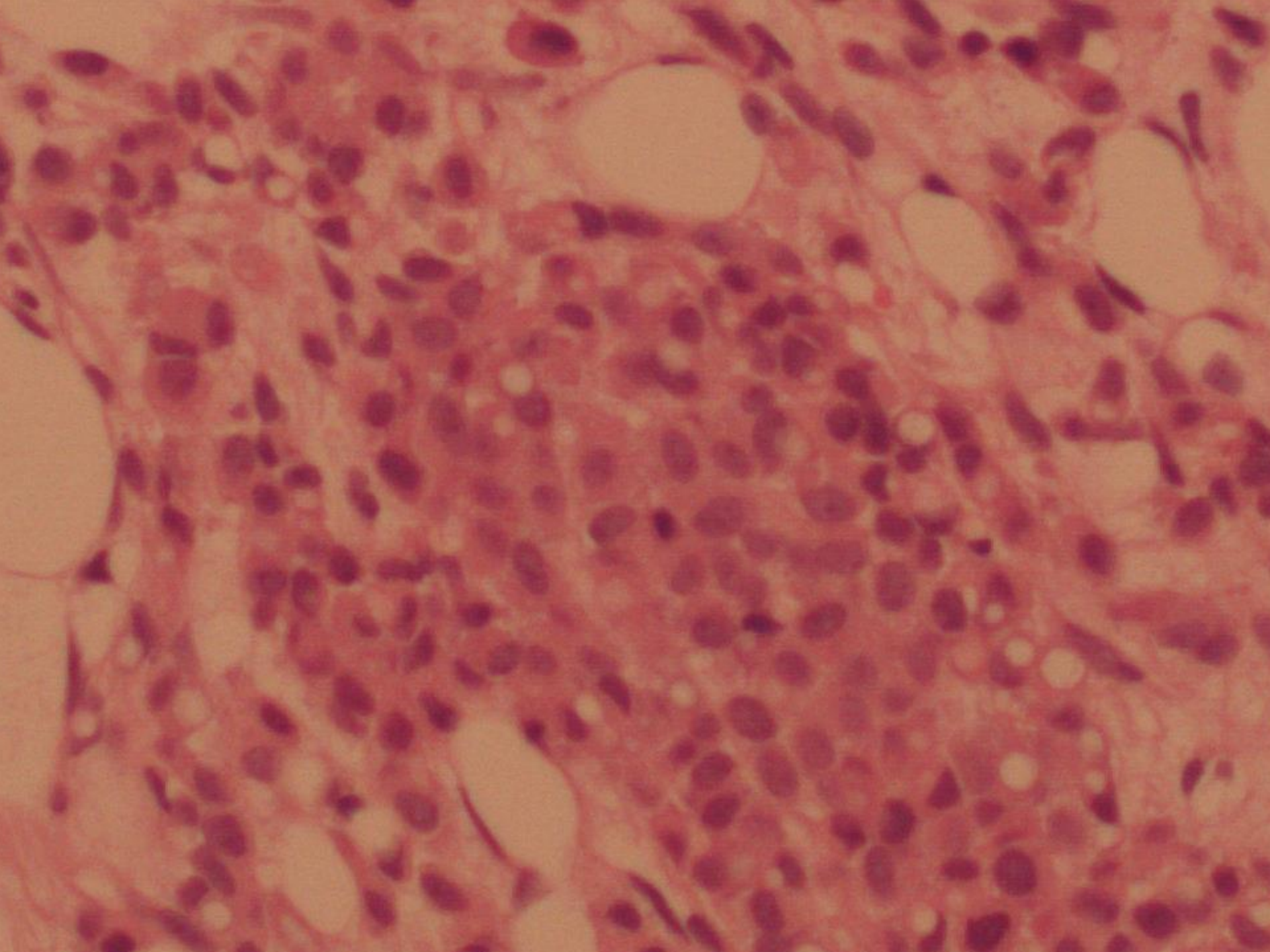

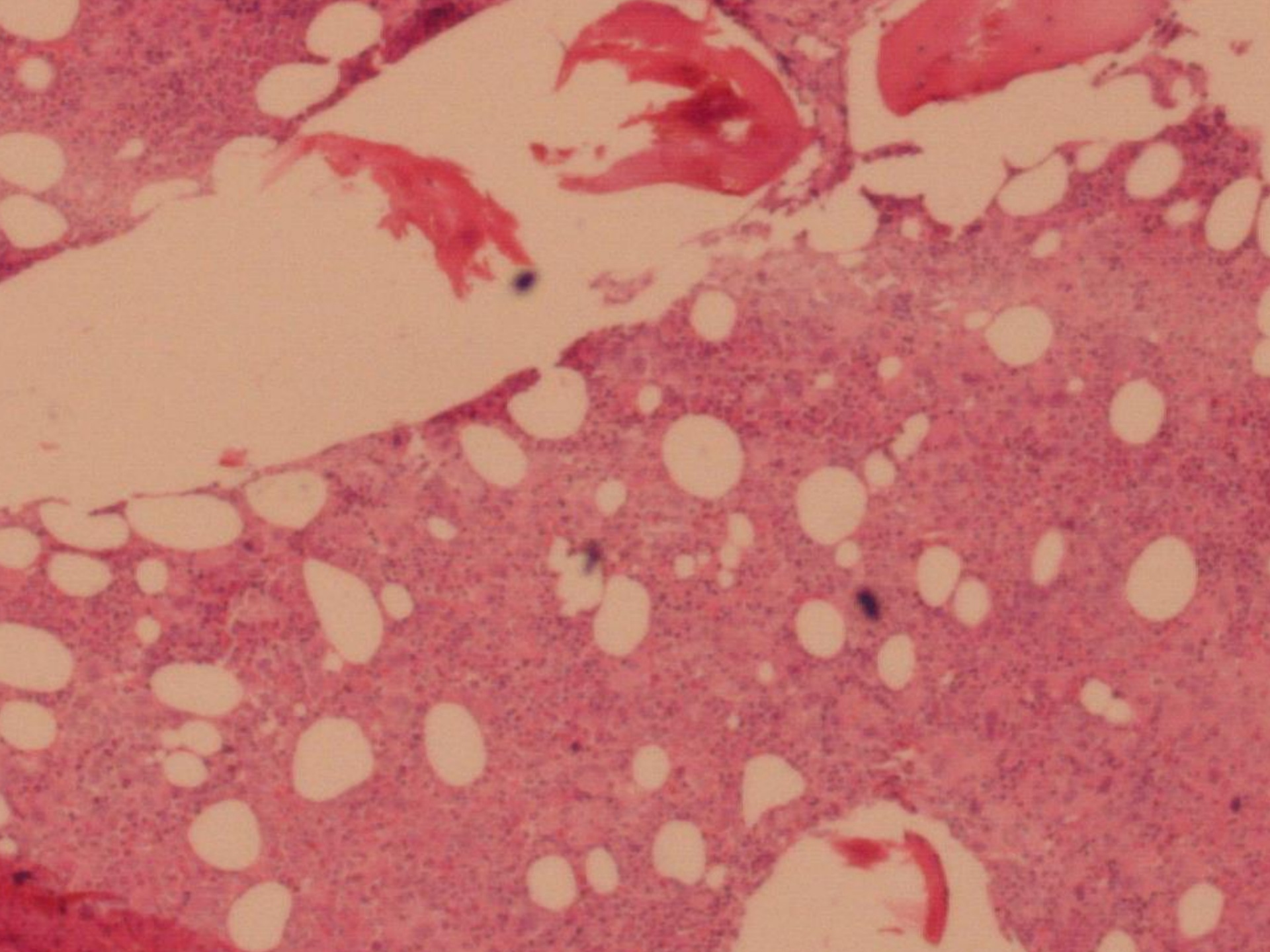

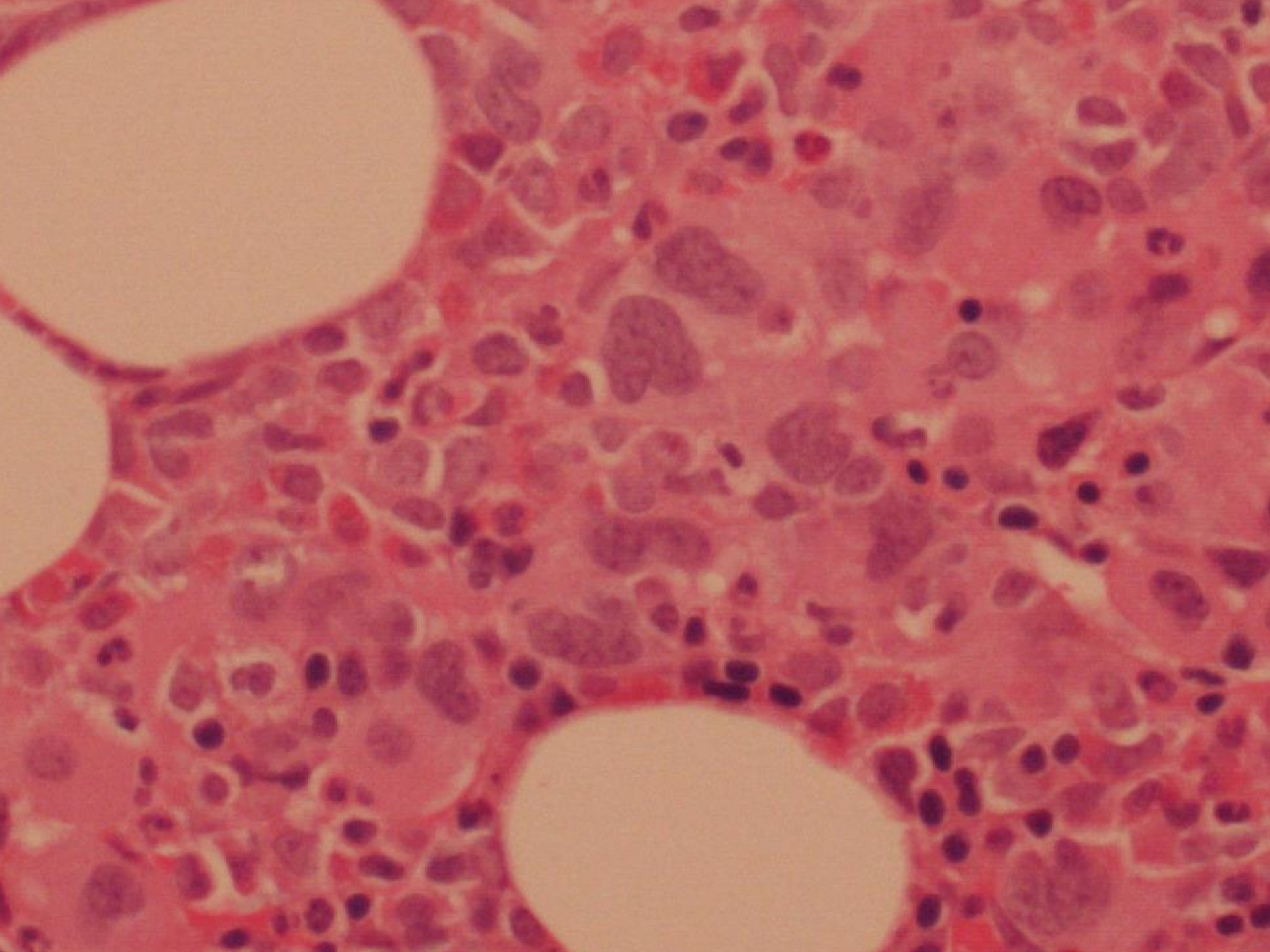

Case 109



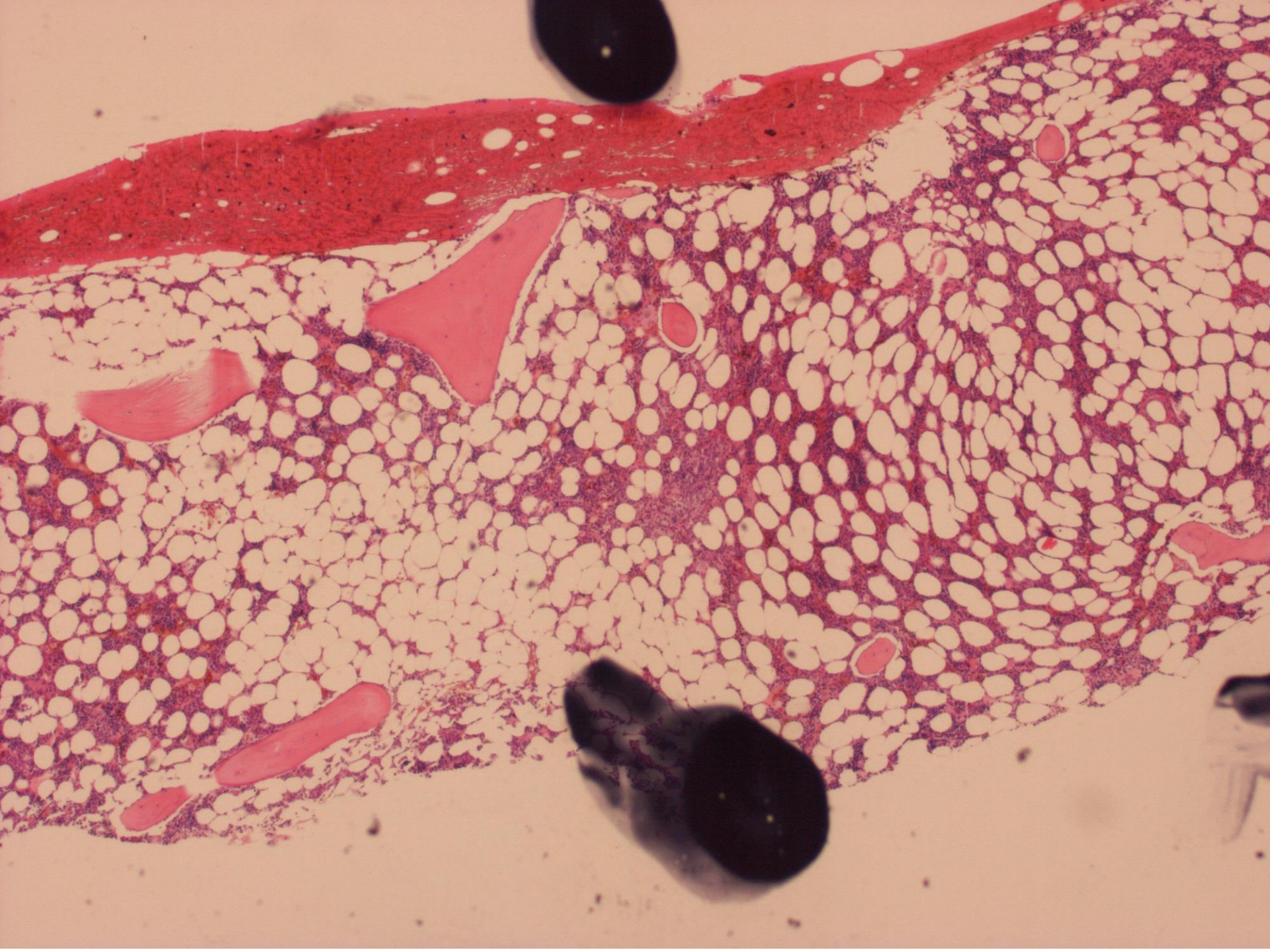

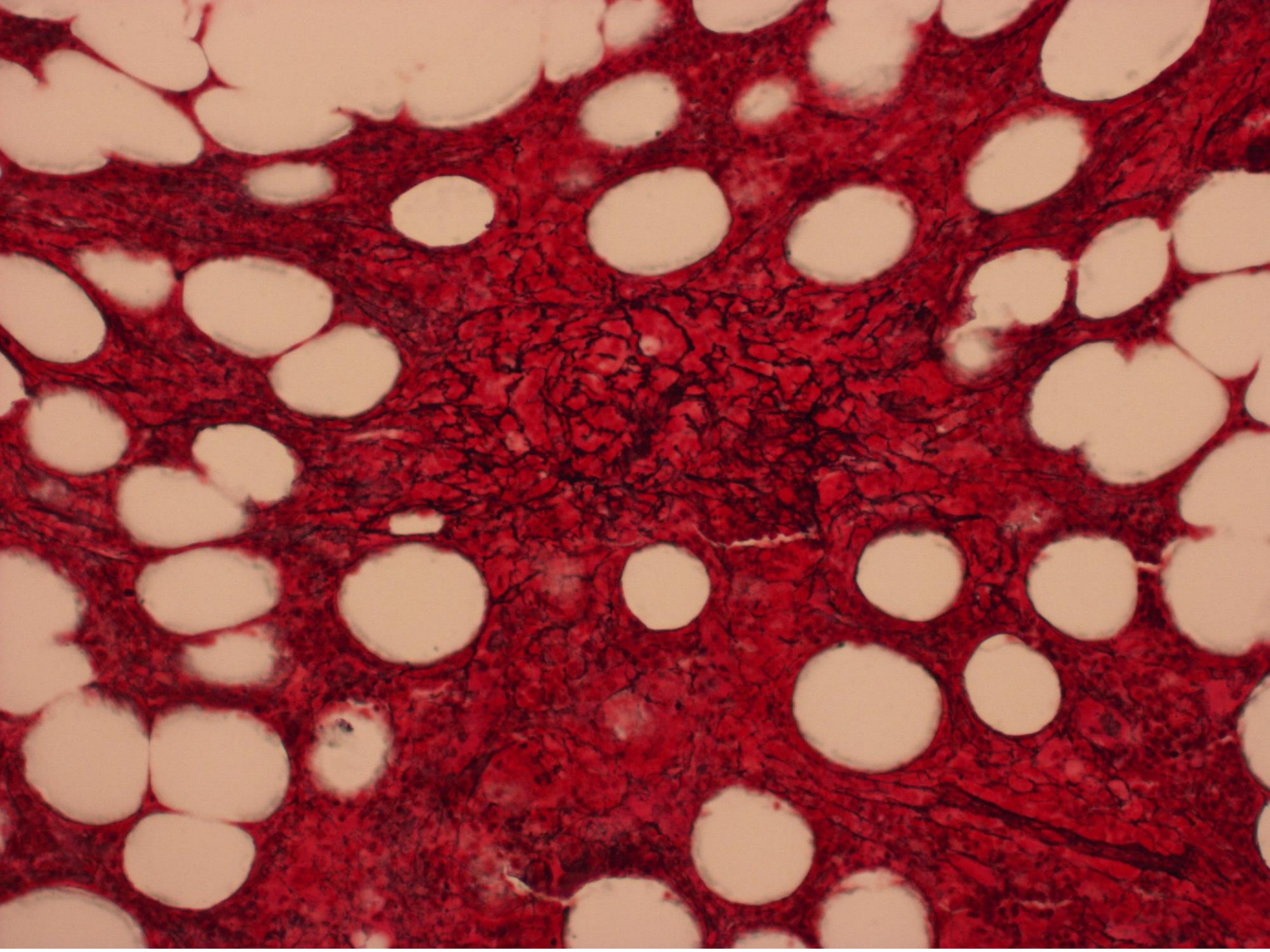

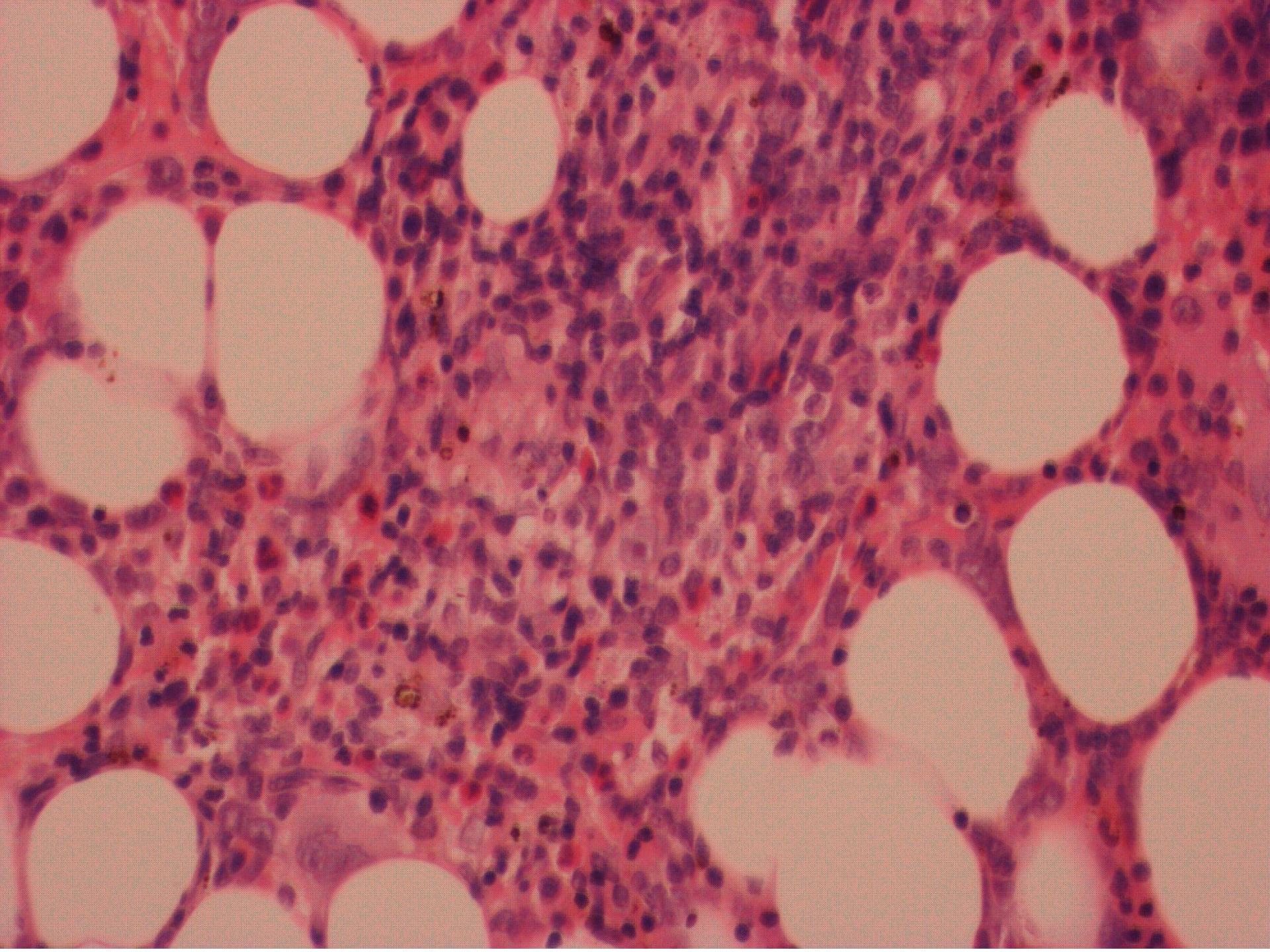

Case 111

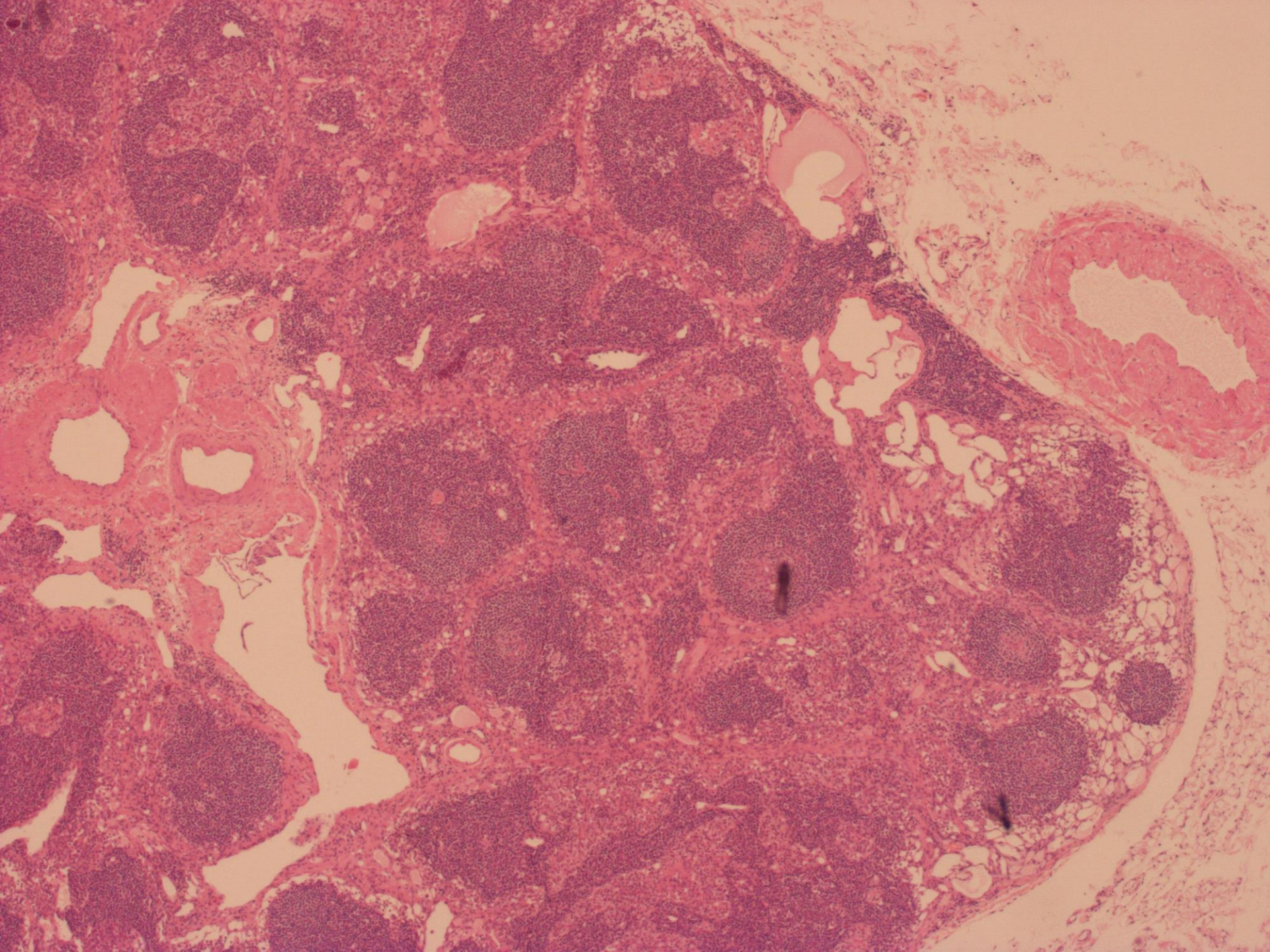

Case 119









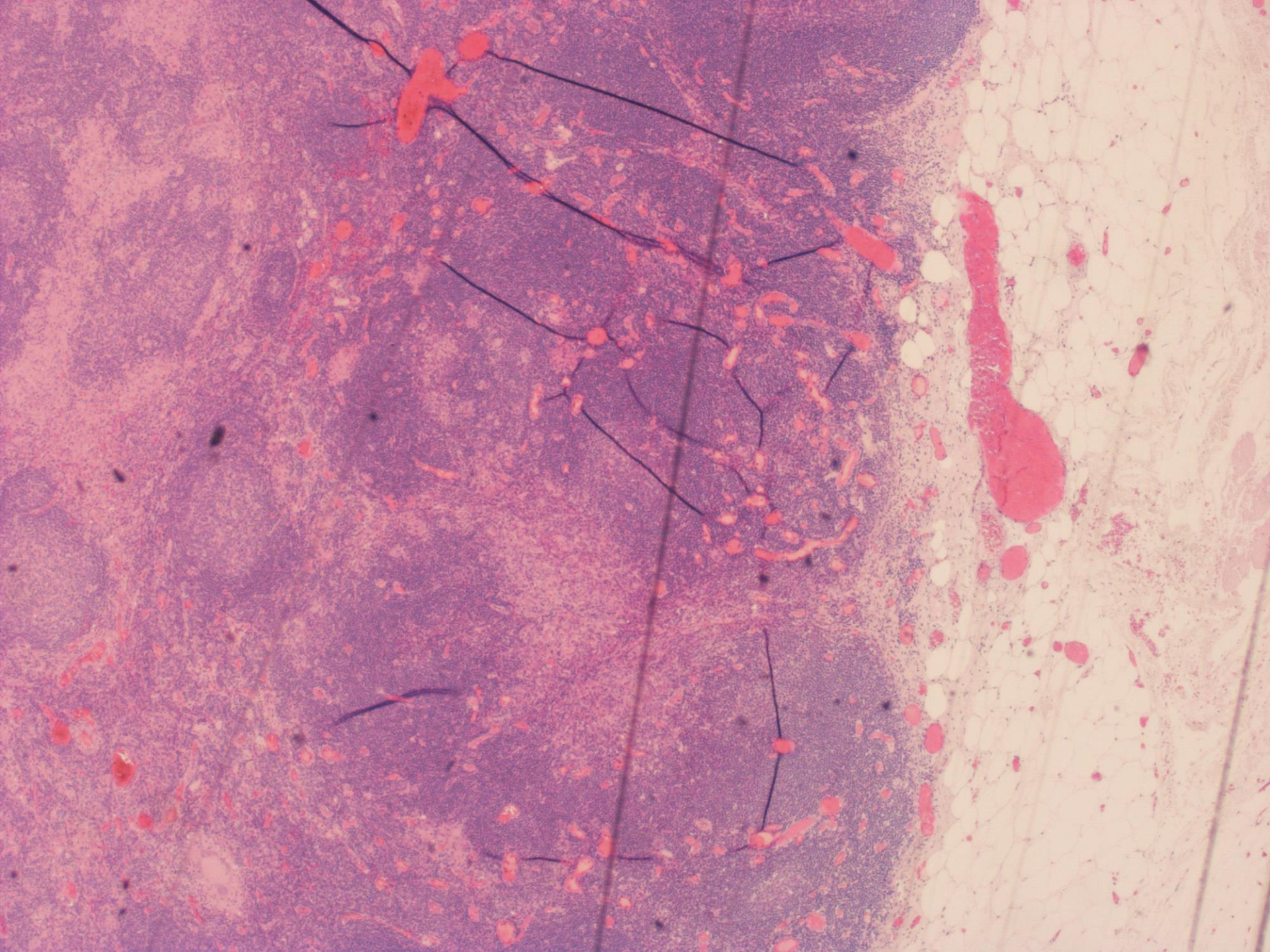

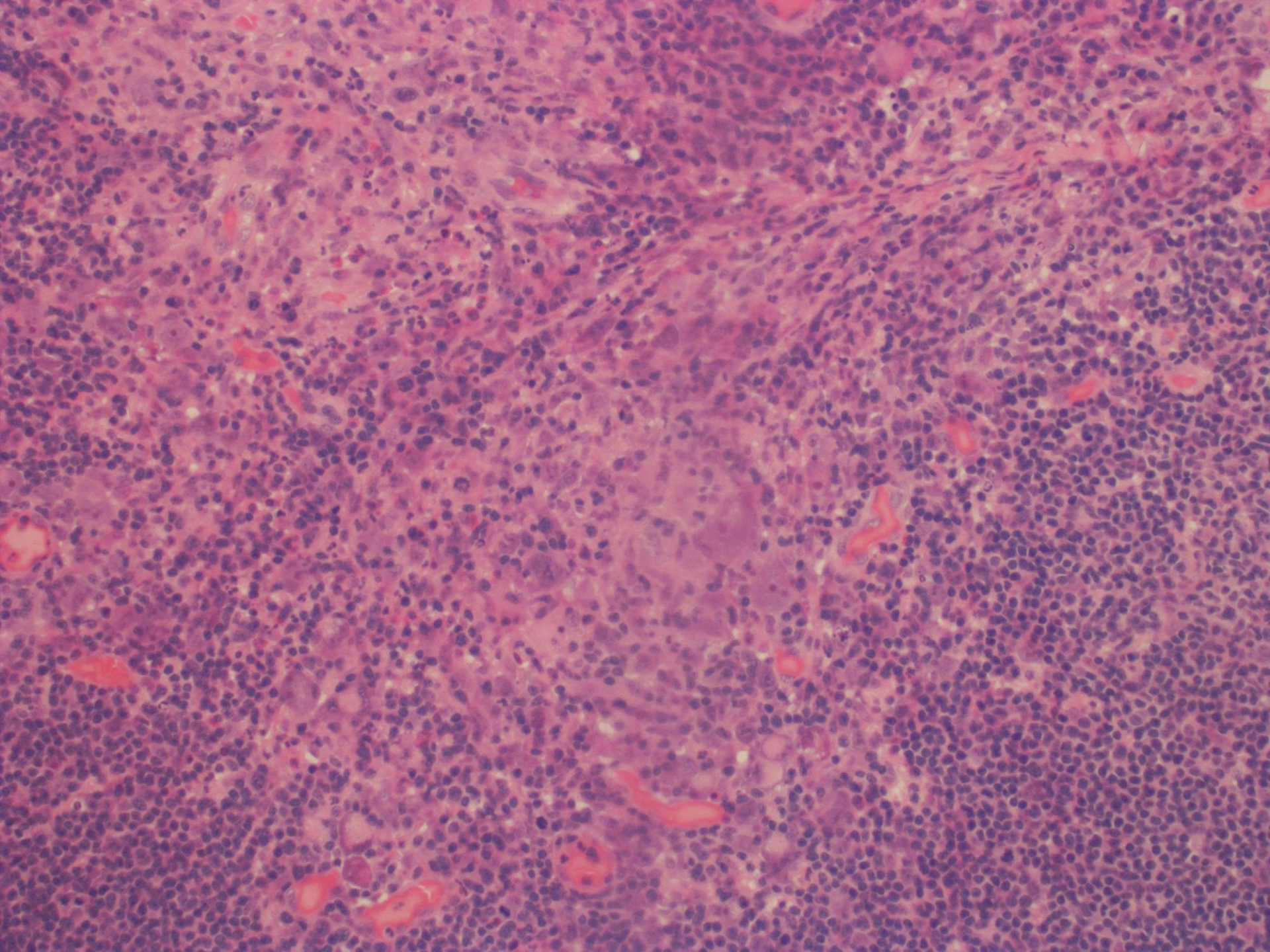

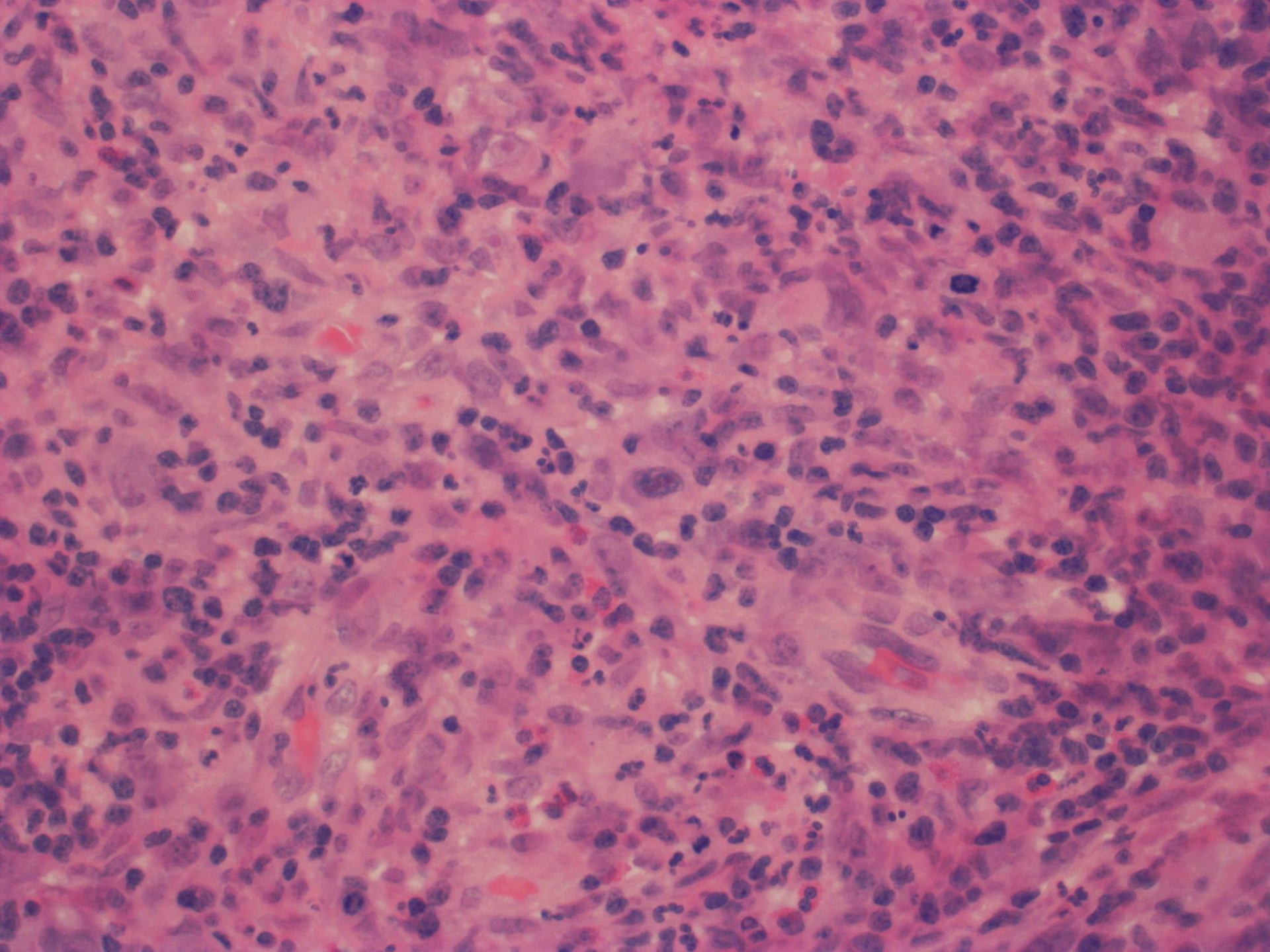

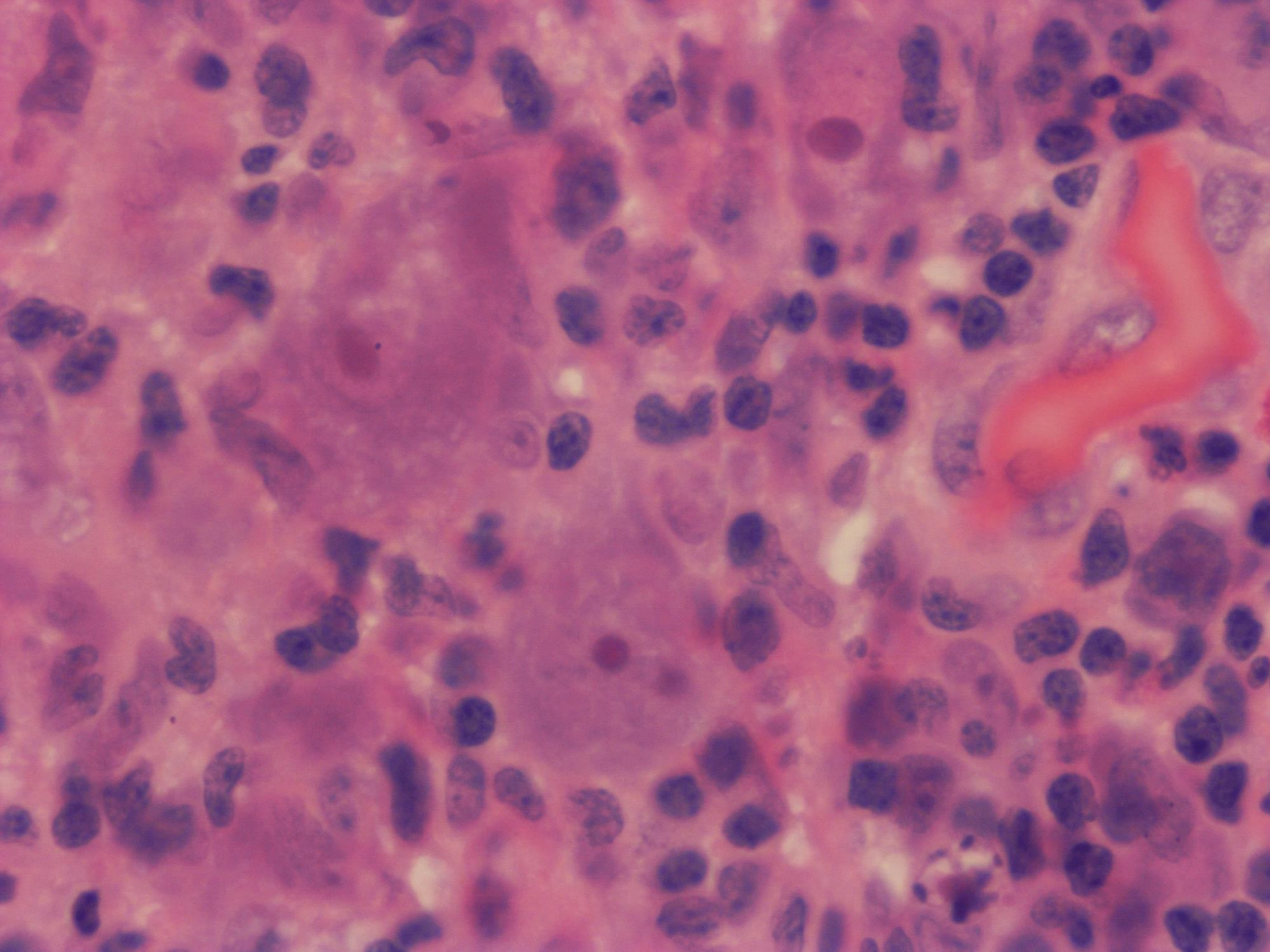

Case 121

